



PATIENT

Bodie Goss

SPECIES

Canine

BREED

Havanese

SEX

Neutered Male

AGE

17 Years

WEIGHT

12 pounds

INTERPRETED BY

Sebastian Schaub, DVM
Dr. med. vet. DipECVDI

IMAGING PERFORMED BY

Johnathan

HOSPITAL NAME

Animal Clinic of
Queens

REFERRING VET

Dr. Mucera

INVOICE

14139

DATE

03/08/26

PRESENTING CLINICAL SIGNS

- Pt had mass removal on 12/22/25.
- Anal sac apocrine gland adenocarcinoma confirmed by biopsy
- Radiographs to rule out metastasis

RADIOGRAPHIC STUDY OF THE THORAX & ABDOMEN

RADIOGRAPHIC FINDINGS

Thorax

The costal cartilages present degenerative changes.

The periarticular bones of the right shoulder joint present moderate osteophyte new bone formation.

The periarticular bones of both elbow joints present osteophyte new bone formation.

The extrathoracic soft tissues present homogeneous without abnormalities.

The heart is of normal size and shape, there is no evidence of cardiac chamber or vascular enlargement. The pulmonary vasculature is within normal limits.

The cranial mediastinum presents the expected soft tissue opacity. The mediastinal width is less than twice the width of the vertebral column at the same level.

The trachea is normal in diameter and presents the anticipated course. The luminal outline of the trachea is smooth.

The bronchial tree presents with thin walls and tapers uniformly towards the periphery as expected.

The lung parenchyma presents the expected architecture and opacity; the intrapulmonary vascular branching is seen up to the third order lung vessels.

The diaphragm is well delineated with even surface and the expected mild cranial bulging of the diaphragmatic cupola.

Abdomen

The periarticular bones of both stifle joints present moderate osteophyte new bone formation. The pat4ella of the left stifle joint is superimposed on the medial femoral condyle.

No abnormalities of the extra abdominal soft tissues are noted. The abdominal wall is smooth and thin.

The serosal detail is maintained throughout the peritoneal and retroperitoneal space. The region of the hypogastric lymph nodes is unremarkable.

The hepatic volume is increased, the caudoventral hepatic margins are rounded and are protruding caudally beyond the costal arch. The gastric axis is deviated caudally. The hepatic parenchyma has a homogeneous soft tissue opacity.

The splenic head is in the anticipated position and within normal limits for size and opacity. The splenic body and tail are considered normal for position, size, shape and opacity.

Both kidneys are seen and present with normal size, shape, delineation and opacity. The urinary bladder is in its anticipated position. No radiopaque calculi are noted throughout the upper and lower urinary tract.



PATIENT

Bodie Goss

SPECIES

Canine

BREED

Havanese

SEX

Neutered Male

AGE

17 Years

WEIGHT

12 pounds

INTERPRETED BY

Sebastian Schaub, DVM
Dr. med. vet. DipECVDI

IMAGING PERFORMED BY

Johnathan

HOSPITAL NAME

Animal Clinic of
Queens

REFERRING VET

Dr. Mucera

INVOICE

14139

DATE

03/08/26

The stomach is in its anticipated position and presents normal content.

The small intestinal loops are of even diameter and non-dilated, a small amount of gas is seen within the small intestinal loops and considered within normal limits.

The colon is seen in the expected position and presents with appropriate content.

RADIOGRAPHIC DIAGNOSIS

- History of excised anal sac adenocarcinoma
- Osteoarthritis elbow joint bilaterally
- Osteoarthritis stifle joint bilaterally
- Left sided medial patellar luxation
- Osteoarthritis right shoulder joint
- Normal abdomen
- No evidence of pulmonary metastatic disease

INTERPRETATION OF THE FINDINGS & FURTHER RECOMMENDATIONS

The radiographic study reveals no clinically relevant abnormalities.



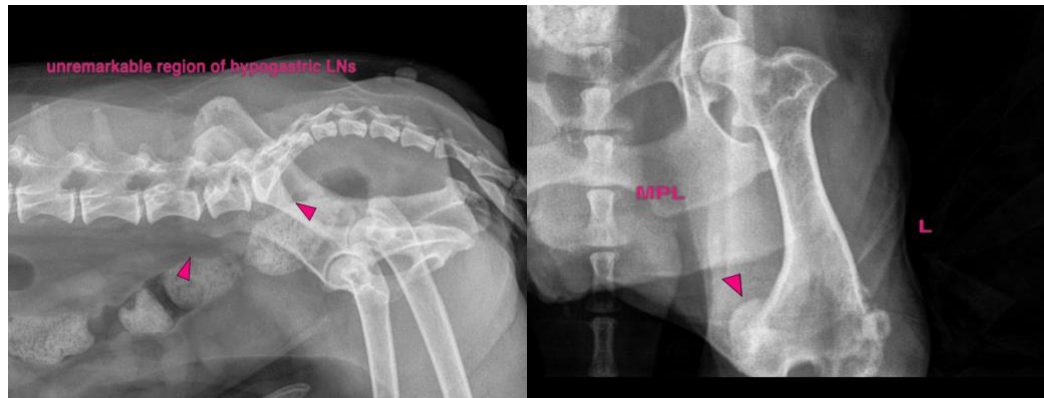

The information and recommendations provided are based on the images presented by the referring veterinarian/sonographer. No evaluation can be communicated regarding pathology that was not visible in the image/video clips provided.

Thank you for this referral. If the clinical or image interpretation does not parallel your findings or if I can be of any further assistance please contact me.

Sebastian Schaub, DVM, Dr. med. vet. DipECVDI
info@sonopath.com