



PATIENT

Koa Tran

PRESENTING CLINICAL SIGNS

Presented for standard COHAT.

SPECIES

Canine

COMPUTED TOMOGRAPHY OF THE SKULL

A high resolution plain CT study of the skull is provided for review.

BREED

Siberian Husky

COMPUTED TOMOGRAPHIC FINDINGS

The tooth elements 101, 102, 201, 202, 301 and 401 are absent. Triadan 105, 305, 306, 405 and 406 presents a moderate widening of the periodontal space.

The nasal cavity presents the expected aerated spaces between thin & even conchae and turbinates with smooth mucosal lining.

SEX

M

COMPUTED TOMOGRAPHIC DIAGNOSIS

- Periodontal disease 105, 305, 306, 405 and 406
- Absent triadan 101, 102, 201, 202, 301 and 401

AGE

8 Years

INTERPRETATION OF THE FINDINGS & FURTHER RECOMMENDATIONS

The CT study of the dental arcade presents evidence of mild to moderate periodontal disease of multiple premolar teeth, see above. There is no evidence of periodontal abscess or granuloma formation.

INTERPRETED BY

Sebastian Schaub, DVM
Dr. med. vet. DipECVDI

HOSPITAL NAME

South Bay Animal
Hospital & Pet Resort

REFERRING VET

Dr. Rupashree Rao

INVOICE

50775

DATE

3-7-22



PATIENT

Koa Tran

SPECIES

Canine

BREED

Siberian Husky

SEX

M

AGE

8 Years

INTERPRETED BY

Sebastian Schaub, DVM
Dr. med. vet. DipECVDI

HOSPITAL NAME

South Bay Animal
Hospital & Pet Resort

REFERRING VET

Dr. Rupashree Rao

INVOICE

50775

DATE

3-7-22



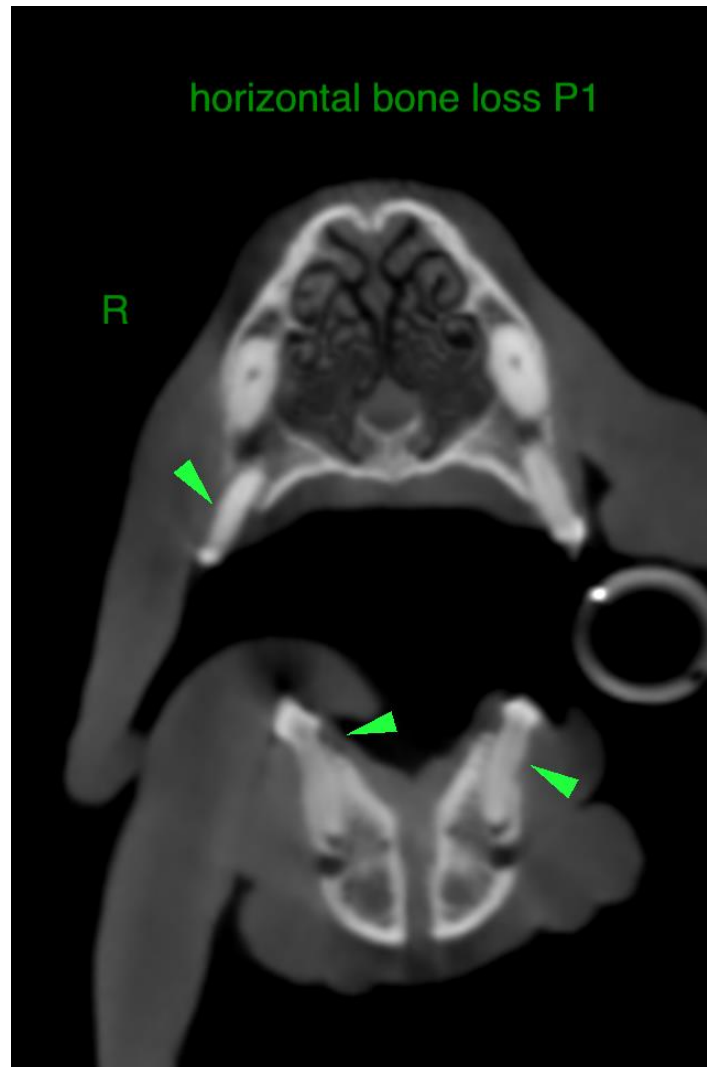

The information and recommendations provided are based on the images presented by the referring veterinarian/sonographer. No evaluation can be communicated regarding pathology that was not visible in the image/video clips provided.

Thank you for this referral. If the clinical or image interpretation does not parallel your findings or if I can be of any further assistance please contact me.

Sebastian Schaub, Sebastian Schaub, DVM, Dr. med. vet. DipECVDI
sebast.schaub@gmail.com