



PATIENT PRESENTING CLINICAL SIGNS

Inca Lobo Inca was limping on and off on her back legs , right more frequent . limping always happed after long walk or dog park play . no sign of pain or discomfort examining her hind legs

SPECIES RADIOGRAPHIC STUDY OF THE PELVIS AND STIFLE JOINTS

Canine Radiographs of the pelvis, including the stifle joints in two imaging planes are provided for review.

RADIOGRAPHIC FINDINGS

The osseous and surrounding soft tissue structures of the pelvis are within normal limits. Both coxofemoral joints present smooth osseous margins and congruent joint spaces.

The volume of the thigh musculature bilaterally is symmetrically decreased.

SEX Both stifle joints present moderate osteophyte new bone formation. Both stifle joints present evidence of moderate intracapsular soft tissue swelling.

F

RADIOGRAPHIC DIAGNOSIS

- Moderate degenerative osteoarthritis stifle joints bilaterally
- Moderate articular swelling stifle joints bilaterally
- Disuse atrophy thigh musculature bilaterally

AGE

20 Months

INTERPRETED BY

Sebastian Schaub, DVM
Dr. med. vet. DipECVDI

INTERPRETATION OF THE FINDINGS & FURTHER RECOMMENDATIONS

The radiographic study is consistent with bilateral chronic degenerative osteoarthritis with concomitant joint effusion of both stifle joints. The most-likely underlying cause is (partial) rupture of the cranial cruciate ligament with or without meniscal disease.

HOSPITAL NAME

A positive drawer sign or tibial compression test under general anesthesia can be used to confirm the diagnosis.

Brittany Glen Animal
Hospital

Due to the atrophy of the thigh musculature, rule out accompanying neurological disorder – such as degenerative lumbosacral stenosis.

REFERRING VET

Dr. Boktor

INVOICE

50793

DATE

3-7-22



PATIENT

Inca Lobo

SPECIES

Canine

BREED

Cane Corso Mix

SEX

F

AGE

20 Months

INTERPRETED BY

Sebastian Schaub, DVM
Dr. med. vet. DipECVDI

HOSPITAL NAME

Brittany Glen Animal
Hospital

REFERRING VET

Dr. Boktor

INVOICE

50793

DATE

3-7-22



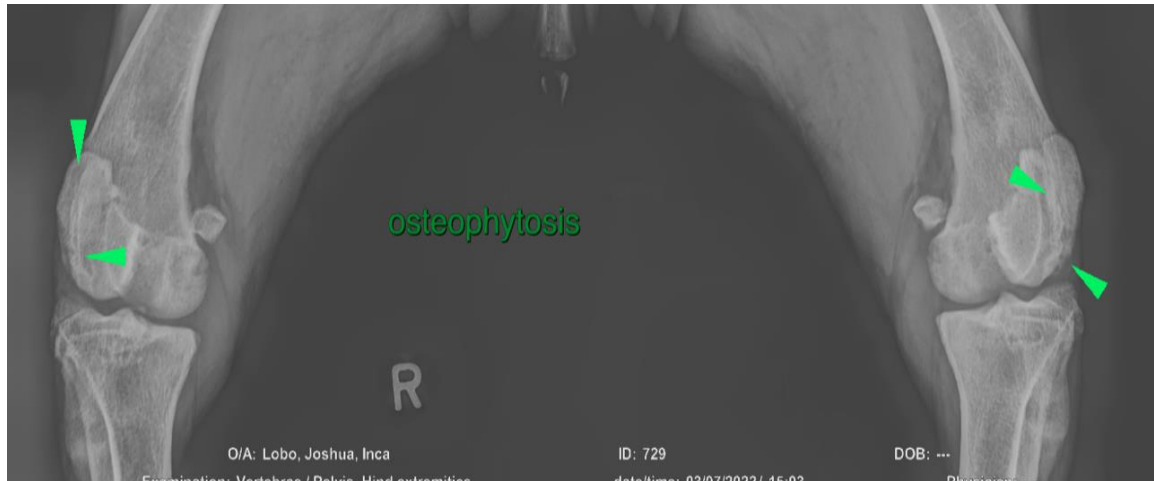

The information and recommendations provided are based on the images presented by the referring veterinarian/sonographer. No evaluation can be communicated regarding pathology that was not visible in the image/video clips provided.

Thank you for this referral. If the clinical or image interpretation does not parallel your findings or if I can be of any further assistance please contact me.

Sebastian Schaub, Sebastian Schaub, DVM, Dr. med. vet. DipECVDI
sebast.schaub@gmail.com