



**PATIENT**

Heidi Patel

**PRESENTING CLINICAL SIGNS**

Presented for standard COHAT. TRL 307/407, extracted.

**SPECIES**

Feline

**COMPUTED TOMOGRAPHY OF THE SKULL**

A high resolution plain CT study of the skull is provided for review.

**BREED**

DSH

**COMPUTED TOMOGRAPHIC FINDINGS**

Triadan 101, 106, 201, 206, 208, 209 and 309 are absent. Triadan 307&407 present advanced resorptive lesions of the crown. A mild to moderate amount of mineralized material is attached to the crowns of the upper premolar teeth.

**SEX**

FS

The nasal cavity presents the expected aerated spaces between thin & even conchae and turbinates with smooth mucosal lining.

Both temporomandibular joints present congruent joint spaces with even subchondral bone surfaces and are considered within normal limits.

**AGE**

14 Years

Both tympanic bullae are aerated, the mucosal lining is not seen, the bony wall is smooth and thin. The external ear canals are within normal limits.

**INTERPRETED BY**

Sebastian Schaub, DVM  
Dr. med. vet. DipECVDI

The submandibular and medial retropharyngeal lymph nodes are small and elongated with a normal short-to-long-axis-ratio is < 0.5, the attenuation pattern is uniform.

**COMPUTED TOMOGRAPHIC DIAGNOSIS**

- Dental resorptive lesions 307&407
- Dental tartar
- Absent triadan 101, 106, 201, 206, 208, 209 and 309

**HOSPITAL NAME**

South Bay Animal  
Hospital & Pet Resort

**INTERPRETATION OF THE FINDINGS & FURTHER RECOMMENDATIONS**

Triadan 307&407 present with resorptive lesions of the crown and the respective roots, 307>407. The remainder of the dentition present without signs of tooth root abscess/granuloma formation. A complete dental workup has already been performed.

**REFERRING VET**

Dr. Ravinder Atwal

**INVOICE**

51296

**DATE**

3-31-22



**PATIENT**

Heidi Patel

**SPECIES**

Feline

**BREED**

DSH

**SEX**

FS

**AGE**

14 Years

**INTERPRETED BY**

Sebastian Schaub, DVM  
Dr. med. vet. DipECVDI

**HOSPITAL NAME**

South Bay Animal  
Hospital & Pet Resort

**REFERRING VET**

Dr. Ravinder Atwal

**INVOICE**

51296

**DATE**

3-31-22



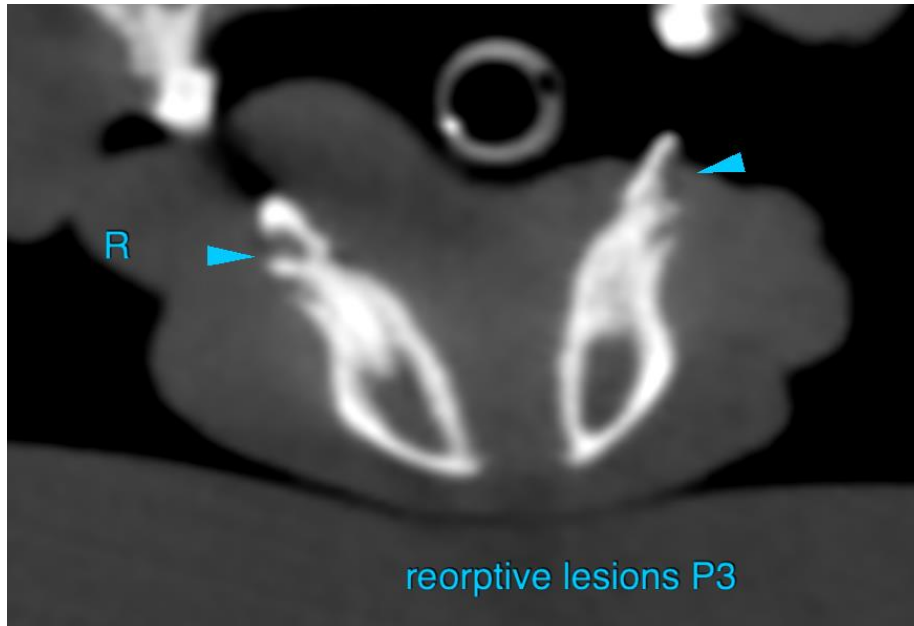

The information and recommendations provided are based on the images presented by the referring veterinarian/sonographer. No evaluation can be communicated regarding pathology that was not visible in the image/video clips provided.

Thank you for this referral. If the clinical or image interpretation does not parallel your findings or if I can be of any further assistance please contact me.

**Sebastian Schaub**, Sebastian Schaub, DVM, Dr. med. vet. DipECVDI  
sebast.schaub@gmail.com