

PATIENT

Cheeto Alonso Montes

SPECIES

Feline

BREED

American Shorthair

SEX

Male Neutered

AGE

3

WEIGHT

14.8

INTERPRETED BY

Sebastian Schaub, DVM
Dr. med. vet.
DipECVDI

IMAGING PERFORMED BY

Rockaway Animal
Hospital

HOSPITAL NAME

Rockaway Animal
Hospital

REFERRING VET

Dr. Casrto

INVOICE

74405

DATE

3-30-26

PRESENTING CLINICAL SIGNS

- O noticed that pet has been in and out of the litter box not being able to urinated since friday/ saturday. O reported no other concerns at this time. Normal appetite No C/S/V/D,

Abnormal PE/Chem/CBC/UA Results: Stranguria for 4 days as per O: UTI vs FLUTD vs uroliths vs other Periodontal disease grade 1 Newly detected HM III/VI - primary cardiomyopathy vs hyperthyroidism (less likely) vs stress vs other. IH mature profile: CBC unremarkable O FProBNP: abnormal - reported to O

RADIOGRAPHIC STUDY OF THE THORAX AND ABDOMEN

An overview study including the thorax and abdomen in orthogonal image planes is provided for review.

RADIOGRAPHIC FINDINGS

Thorax

The surrounding bony structures are within normal limits.

The extrathoracic soft tissues present homogeneous without abnormalities.

The heart is of normal size and shape; there is no evidence of cardiac chamber or vascular enlargement. The pulmonary vasculature is within normal limits.

The trachea is normal in diameter and presents the anticipated course. The luminal outline of the trachea is smooth.

The bronchial tree presents with thin walls and tapers uniformly towards the periphery as expected.

The lung parenchyma presents the expected architecture and opacity; the intrapulmonary vascular branching is seen up to the third order lung vessels.

The diaphragm is well delineated with even surface and the expected mild cranial bulging of the diaphragmatic cupola.

Abdomen

The surrounding bony structures are within normal limits.

No abnormalities of the extraabdominal soft tissues are noted. The abdominal wall is smooth and thin.

The serosal detail is maintained throughout the peritoneal and retroperitoneal space.

The liver is appropriate in position, size and presents uniform opacity.

The splenic head is in the anticipated position and within normal limits for size and opacity. The splenic body and tail are considered normal for position, size, shape and opacity.

Both kidneys are seen and present with normal size, shape, delineation and opacity. The urinary bladder is in its anticipated position and is empty. No radiopaque calculi are noted throughout the upper and lower urinary tract.

The stomach is in its anticipated position and presents normal content.

The small intestinal loops are of even diameter and non-dilated, a small amount of gas is seen within the small intestinal loops and considered within normal limits.



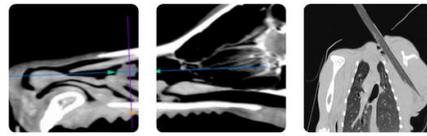

PATIENT

Cheeto Alonso Montes

SPECIES

Feline

BREED

American Shorthair

SEX

Male Neutered

AGE

3

WEIGHT

14.8

INTERPRETED BY

Sebastian Schaub, DVM
Dr. med. vet.
DipECVDI

IMAGING PERFORMED BY

Rockaway Animal
Hospital

HOSPITAL NAME

Rockaway Animal
Hospital

REFERRING VET

Dr. Casrto

INVOICE

74405

DATE

3-30-26

The colon is seen in the expected position and presents with appropriate content.

RADIOGRAPHIC DIAGNOSIS

- Normal thorax
- Normal abdomen

INTERPRETATION OF THE FINDINGS & FURTHER RECOMMENDATIONS

The radiographic study reveals no abnormalities. Workup may be complemented by an abdominal ultrasound examination to screen for non-radiopaque calculi or other intraluminal lesions of the urinary bladder.



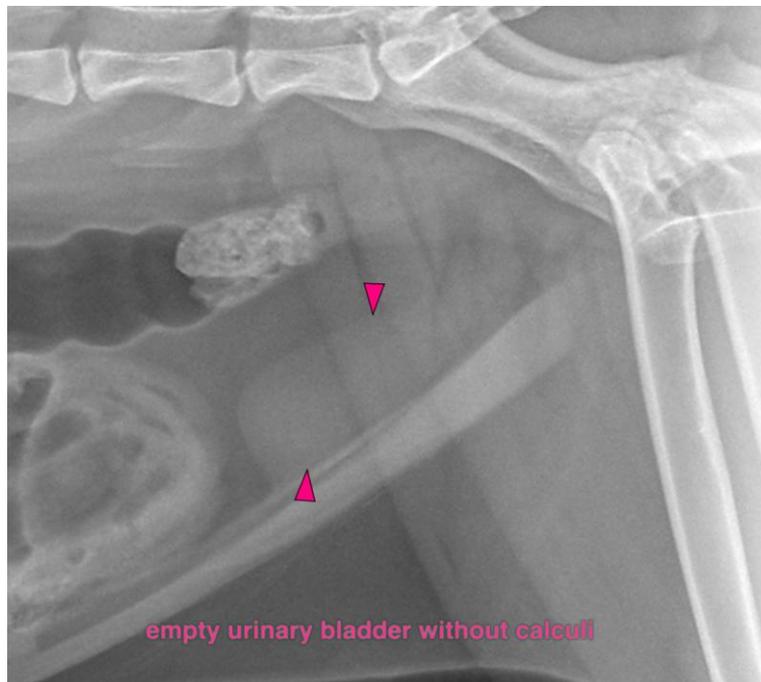

The information and recommendations provided are based on the images presented by the referring veterinarian/sonographer. No evaluation can be communicated regarding pathology that was not visible in the image/video clips provided.

Thank you for this referral. If the clinical or image interpretation does not parallel your findings or if I can be of any further assistance please contact me.

Sebastian Schaub, Sebastian Schaub, DVM, Dr. med. vet. DipECVDI
info@sonopath.com