

**PATIENT**

Chai Urena

SPECIES

Canine

BREED

Yorkie Mix

SEX

Female

AGE

2 Years, 4 Months

INTERPRETED BYSebastian Schaub, DVM
Dr. med. vet. DipECVDI**HOSPITAL NAME**DPC Veterinary
Hospital**REFERRING VET**

Dr. Feldt

INVOICE

50695

DATE

3-3-22

PRESENTING CLINICAL SIGNS

Rechecking: RADS FOR PREGNANCY. History: 2y 4m old F Yorkie presents for rads to assess pregnancy and for pyrantel deworming. O has no concerns.
Abnormal PE/Chem/CBC/UA Results: Exam Notes: BAR, Ab Palp - distended, not painful, did not palpate due to pregnancy. Mammary glands engorged, letting down milk
Diagnostics & Testing: Ab Rads - 4 puppies present good mineralization, puppies look small enough for her to pass on her own

RADIOGRAPHIC STUDY OF THE ABDOMEN

Radiographs of the abdomen in two orthogonal imaging planes are provided for review.

RADIOGRAPHIC FINDINGS

The surrounding bony structures are within normal limits.

The abdominal volume is increased.

The mammary complexes are prominent.

Major parts of the abdomen are occupied by the enlarged uterus with 4 mineralized fetal skeletal structures.

Due to the mass effect of the enlarged uterus, the serosal peritoneal detail is decreased.

RADIOGRAPHIC DIAGNOSIS

- Normal gravid uterus with 4 fetal skeletal structures

INTERPRETATION OF THE FINDINGS & FURTHER RECOMMENDATIONS

The radiographic study of the abdomen presents normal pregnancy.



PATIENT

Chai Urena

SPECIES

Canine

BREED

Yorkie Mix

SEX

Female

AGE

2 Years, 4 Months

INTERPRETED BY

Sebastian Schaub, DVM
Dr. med. vet. DipECVDI

HOSPITAL NAME

DPC Veterinary
Hospital

REFERRING VET

Dr. Feldt

INVOICE

50695

DATE

3-3-22



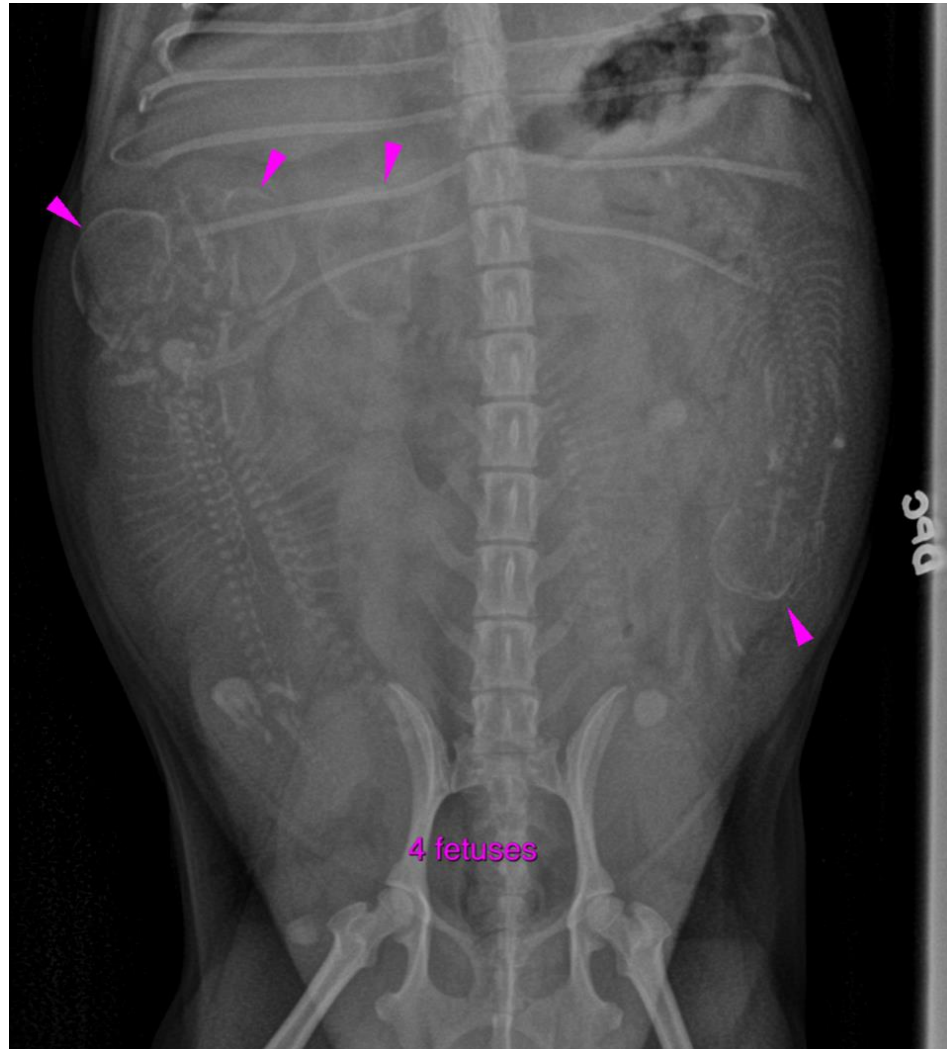

The information and recommendations provided are based on the images presented by the referring veterinarian/sonographer. No evaluation can be communicated regarding pathology that was not visible in the image/video clips provided.

Thank you for this referral. If the clinical or image interpretation does not parallel your findings or if I can be of any further assistance please contact me.

Sebastian Schaub, Sebastian Schaub, DVM, Dr. med. vet. DipECVDI
sebast.schaub@gmail.com