



PATIENT PRESENTING CLINICAL SIGNS

Rada Ripani An approximately 2.5-3.0 cm firm soft tissue mass at the left lateral aspect of the wing of the left ilium with medial deep adherence.
Abnormal PE/Chem/CBC/UA Results: BUN HIGH GLU HIGH GGT HIGH TBIL HIGH Na HIGH

SPECIES COMPUTED TOMOGRAPHY OF THE THORAX AND ABDOMEN/PELVIS

Feline A high resolution plain CT study of the thorax and abdomen/pelvis is provided for review.

COMPUTED TOMOGRAPHIC FINDINGS

BREED Thorax

DSH The caudal segment of the sternum is kinking dorsally into the thoracic cavity.
An esophageal ECG probe is appreciated, extending up to the level of the heart.

SEX The sternal, cranial mediastinal and tracheobronchial lymph nodes are small elongated with a normal short-to-long-axis-ratio is < 0.5, the attenuation pattern is uniform.

FS The cardiovascular structures including the pulmonary vasculature are within normal limits.

AGE The bronchial tree presents with regular branching and tapers uniformly towards the periphery as expected, the bronchial walls are thin and smooth. The bronchus-to-artery ratio is within normal limits.

14 Years The cranioventral aspects of the lung present a moderate decreased volume and moderate dystelectasis of the lung parenchyma. The lung parenchyma presents the expected architecture and attenuation behavior.

INTERPRETED BY

Sebastian Schaub, DVM
Dr. med. vet. DipECVDI

Small incidental gas pockets are seen within the esophageal lumen, there is no evidence of abnormal dilation.

HOSPITAL NAME Abdomen

Animal Surgical
Center

The serosal fat presents normal attenuation behavior. There is no evidence of peritoneal effusion or peritonitis.

Both kidneys present irregular margins with multifocal concave depression of the renal surface. A very small amount of mineral attenuating material is associated with the renal pelvis bilaterally.

REFERRING VET

Dr. Puccio

The adrenal glands are within normal limits for size, shape and organ architecture.

Both liver and spleen present with normal shape, even surface, uniformly attenuating parenchyma.

The position, delineation, wall and content of the gastrointestinal tract are considered within normal limits throughout.

INVOICE

57530

Level with L6/L7, In the subcutaneous tissue dorsal to the left epaxial musculature, an ill-defined uniform soft tissue attenuating mass is seen, measuring 3.4 x 2.2 x 3.9 cm in size. The mass is in broad contact with the underlying epaxial musculature at the same level and merges with the proximal segment of the left tensor fasciae latae muscle.

DATE

3-29-23

COMPUTED TOMOGRAPHIC DIAGNOSIS

- Soft tissue mass right dorsolateral aspect L6/L7
- Bilateral chronic nephropathy



- PATIENT**
- Bilateral nephrolithiasis without signs of mechanical obstruction
 - Pectus excavatum
 - Dystelectasis of the lung due to general anesthesia
- Rada Ripani

SPECIES INTERPRETATION OF THE FINDINGS & FURTHER RECOMMENDATIONS

Feline The soft tissue mass is fitting the history and the odds for soft tissue neoplasia such as fibrosarcoma are high. As the mass presents broad contact with the epaxial musculature at the same level, surgical excision with clean margins is considered not feasible.

BREED

DSH

SEX

FS

AGE

14 Years

INTERPRETED BY

Sebastian Schaub, DVM
Dr. med. vet. DipECVDI

HOSPITAL NAME

Animal Surgical
Center

REFERRING VET

Dr. Puccio

INVOICE

57530

DATE

3-29-23





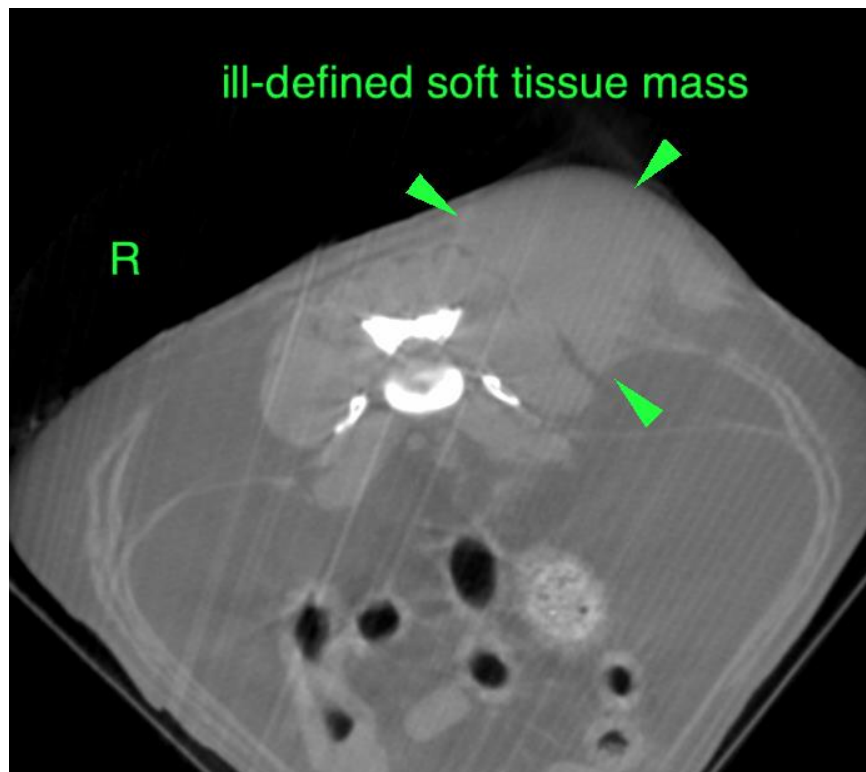

PATIENT

Rada Ripani

SPECIES

Feline

BREED

DSH

SEX

FS

AGE

14 Years

INTERPRETED BY

Sebastian Schaub, DVM
Dr. med. vet. DipECVDI

HOSPITAL NAME

Animal Surgical
Center

REFERRING VET

Dr. Puccio

INVOICE

57530

DATE

3-29-23



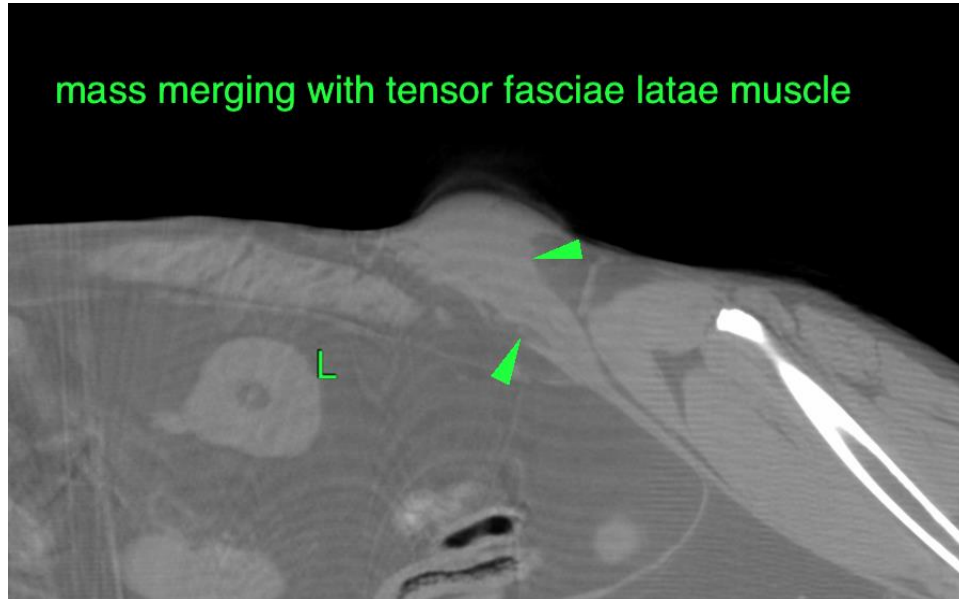

The information and recommendations provided are based on the images presented by the referring veterinarian/sonographer. No evaluation can be communicated regarding pathology that was not visible in the image/video clips provided.

Thank you for this referral. If the clinical or image interpretation does not parallel your findings or if I can be of any further assistance please contact me.

Sebastian Schaub, Sebastian Schaub, DVM, Dr. med. vet. DipECVDI
sebast.schaub@gmail.com