



PATIENT PRESENTING CLINICAL SIGNS

Cleo Miller History: nasal mass

COMPUTED TOMOGRAPHIC STUDY OF THE SKULL

SPECIES

Canine

A high resolution pre- and post-contrast CT study of the skull is provided for review.

COMPUTED TOMOGRAPHIC FINDINGS

BREED

Mix

The dorsal aspects of the skull are cropped by the field of view.

Triadan 107 is absent.

SEX

Spayed Female

The pictured parts of the nasal cavity present the expected aerated spaces between thin & even conchae and turbinates with smooth mucosal lining.

Both temporomandibular joints present congruent joint spaces with even subchondral bone surfaces and are considered within normal limits.

AGE

6 Years

Both tympanic bullae are aerated, the mucosal lining is not seen, the bony wall is smooth and thin. The external ear canals are within normal limits.

The submandibular and medial retropharyngeal lymph nodes are small and elongated with a normal short-to-long-axis-ratio is < 0.5, the attenuation and contrast enhancement pattern is uniform.

INTERPRETED BY

Sebastian Schaub,
DVM Dr. med. vet.
DipECVDI

COMPUTED TOMOGRAPHIC DIAGNOSIS

- Absent triadan 107
- Normal nasal cavity

HOSPITAL NAME

Stone Cottage VH

INTERPRETATION OF THE FINDINGS & FURTHER RECOMMENDATIONS

The current CT study of the skull presents without clinically relevant pathology. However, parts of the skull are cropped by the field of view, repeating the CT scan is recommended if there is evidence of pathology of the dorsal aspects of the skull.

REFERRING VET

Dr. Spaccarrelì

INVOICE

14645

DATE

3/29/22



PATIENT

Cleo Miller

SPECIES

Canine

BREED

Mix

SEX

Spayed Female

AGE

6 Years

INTERPRETED BY

Sebastian Schaub,
DVM Dr. med. vet.
DipECVDI

HOSPITAL NAME

Stone Cottage VH

REFERRING VET

Dr. Spaccarelli

INVOICE

14645

DATE

3/29/22



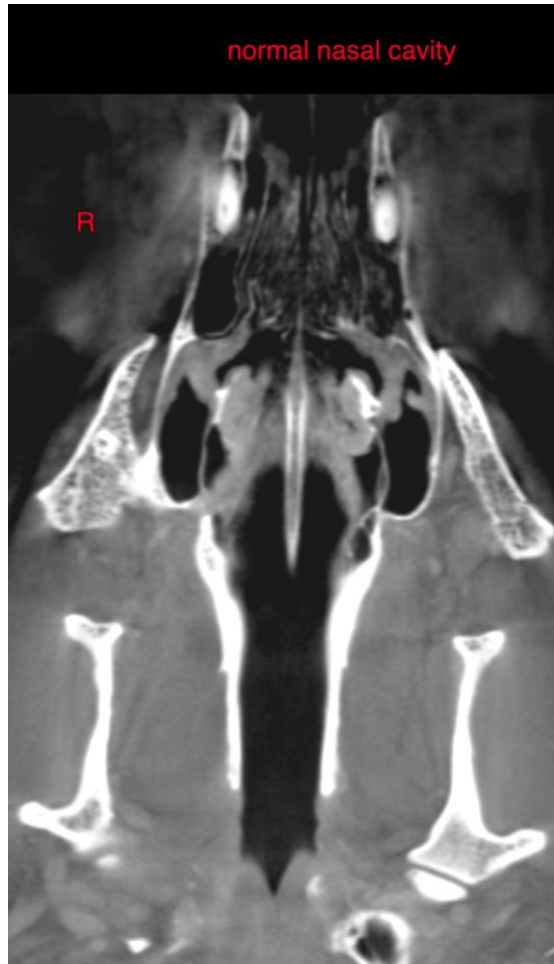

The information and recommendations provided are based on the images presented by the referring veterinarian/sonographer. No evaluation can be communicated regarding pathology that was not visible in the image/video clips provided.

Thank you for this referral. If the clinical or image interpretation does not parallel your findings or if I can be of any further assistance please contact me.

Sebastian Schaub, Sebastian Schaub, DVM, Dr. med. vet. DipECVDI
sebast.schaub@gmail.com



PATIENT

Cleo Miller

SPECIES

Canine

BREED

Mix

SEX

Spayed Female

AGE

6 Years

INTERPRETED BY

Sebastian Schaub,
DVM Dr. med. vet.
DipECVDI

HOSPITAL NAME

Stone Cottage VH

REFERRING VET

Dr. Spaccarrelti

INVOICE

14645

DATE

3/29/22