



PATIENT PRESENTING CLINICAL SIGNS

Halla Gaelen Acutely lame on Right rear leg

RADIOGRAPHIC STUDY OF THE STIFLE JOINTS

SPECIES Radiographs of the stifle joints in two orthogonal imaging planes are provided for review.

Canine **RADIOGRAPHIC FINDINGS**

The periarticular bones of the left stifle joint present mild osteophyte new bone formation and a mild intracapsular soft tissue swelling of the left stifle joint is seen, partially effacing the infrapatellar fat pad.

BREED

Poodle The right stifle joint presents smooth osseous margins of the periarticular bones and without signs of intracapsular soft tissue swelling.

RADIOGRAPHIC DIAGNOSIS

- SEX**
- Mild degenerative osteoarthritis left stifle joint.

FS

INTERPRETATION OF THE FINDINGS & FURTHER RECOMMENDATIONS

AGE The radiographic study presents mild degenerative changes of the left stifle joint in combination with mild joint effusion – the most common underlying cause is pathology of the cranial cruciate ligament ± meniscal pathology. The imaging findings are contrary to the clinical finding that present with acute right hind limb lameness – no radiographic abnormalities of the right stifle joint are appreciated.

14.5

INTERPRETED BY

Sebastian Schaub, DVM
Dr. med. vet. DipECVDI

HOSPITAL NAME

Summit Dog & Cat
Hospital

REFERRING VET

Vogler

INVOICE

57428

DATE

3-25-23





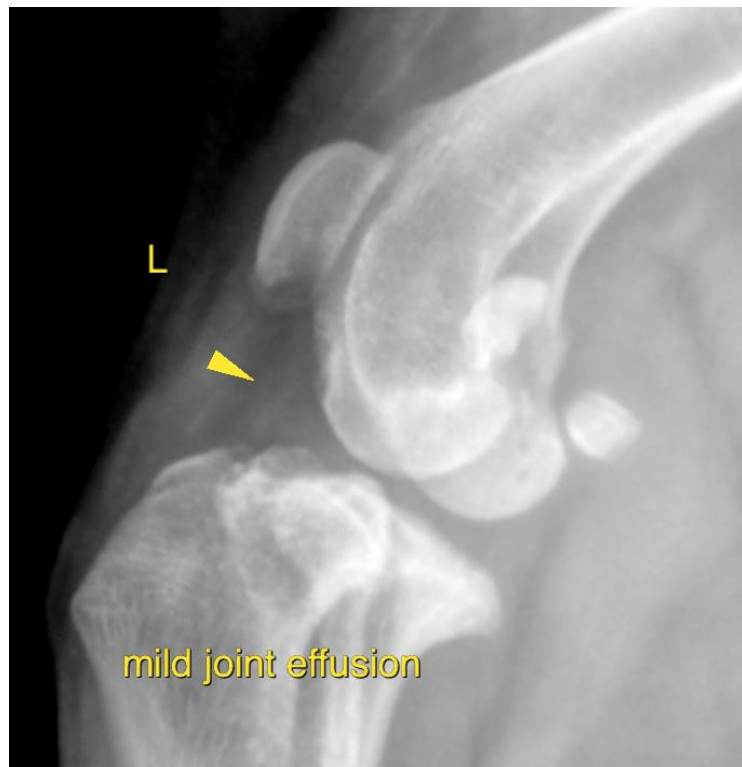

PATIENT

Halla Gaelen

SPECIES

Canine

BREED

Poodle

SEX

FS

AGE

14.5

INTERPRETED BY

Sebastian Schaub, DVM
Dr. med. vet. DipECVDI



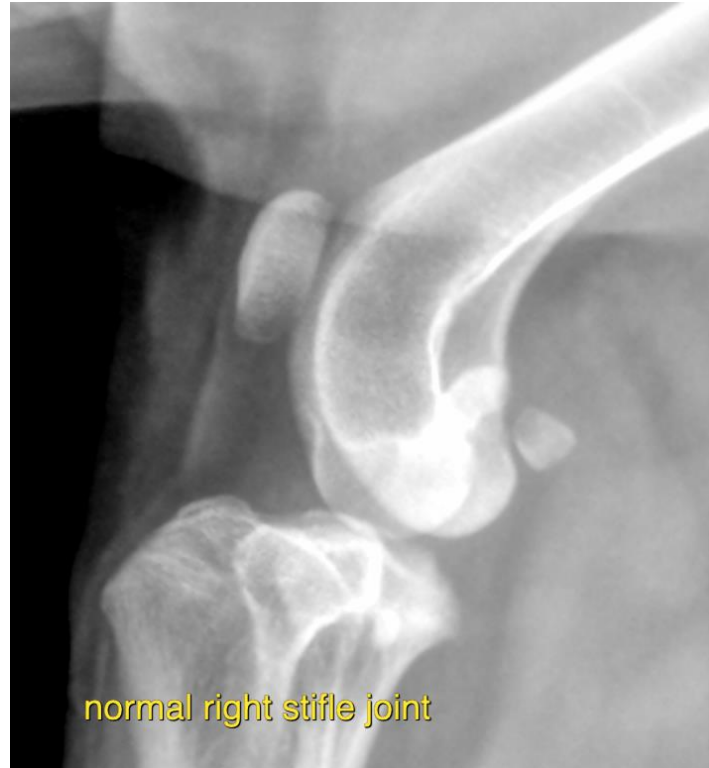

HOSPITAL NAME

Summit Dog & Cat
Hospital

REFERRING VET

Vogler

The information and recommendations provided are based on the images presented by the referring veterinarian/sonographer. No evaluation can be communicated regarding pathology that was not visible in the image/video clips provided.

Thank you for this referral. If the clinical or image interpretation does not parallel your findings or if I can be of any further assistance please contact me.

Sebastian Schaub, Sebastian Schaub, DVM, Dr. med. vet. DipECVDI
sebast.schaub@gmail.com

INVOICE

57428

DATE

3-25-23