



PATIENT PRESENTING CLINICAL SIGNS

Ace Aguilier History: Lamé R front, painful above elbow
Abnormal PE/Chem/CBC/UA Results:

SPECIES RADIOGRAPHIC STUDY OF THE ELBOW

Canine Radiographs of the elbow joints in two orthogonal imaging planes are provided for review.

BREED RADIOGRAPHIC FINDINGS

German Shepherd The right elbow joint is moderately rotated.

Both elbow joints present smooth osseous margins, and the medial coronoid process is well defined in both elbow joints. No abnormalities of the surrounding soft tissue structures are noted.

SEX

Neutered Male

RADIOGRAPHIC DIAGNOSIS

- Normal elbow joints

AGE

1 Year

INTERPRETATION OF THE FINDINGS & FURTHER RECOMMENDATIONS

The current radiographic study of the elbow joints presents without abnormalities, explaining the right front limb lameness. If there is strong suspicion for pathology of the elbow joints, recommend repeating the mediolateral view of the right elbow joint in a well-positioned mediolateral projection. Check if pain can be elicited by pressure on the long bones to rule in/out panosteitis.

INTERPRETED BY

Sebastian Schaub,
DVM Dr. med. vet.
DipECVDI

HOSPITAL NAME

Pacific Avenue VC

REFERRING VET

Dr. Sid Bruckert-Frisk

INVOICE

13530

DATE

3/25/22





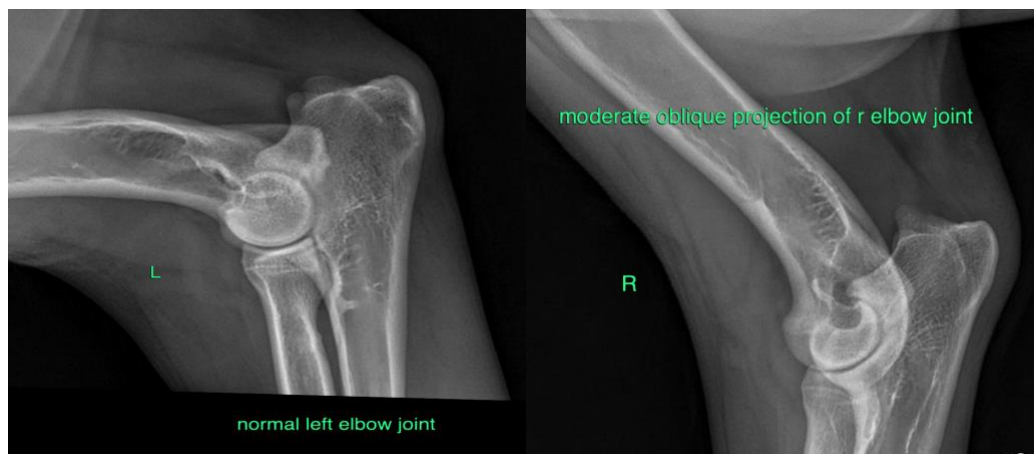

PATIENT

Ace Aguilier

The information and recommendations provided are based on the images presented by the referring veterinarian/sonographer. No evaluation can be communicated regarding pathology that was not visible in the image/video clips provided.

SPECIES

Canine

Thank you for this referral. If the clinical or image interpretation does not parallel your findings or if I can be of any further assistance please contact me.

BREED

German Shepherd

Sebastian Schaub, Sebastian Schaub, DVM, Dr. med. vet. DipECVDI
sebast.schaub@gmail.com

SEX

Neutered Male

AGE

1 Year

INTERPRETED BY

Sebastian Schaub,
DVM Dr. med. vet.
DipECVDI

HOSPITAL NAME

Pacific Avenue VC

REFERRING VET

Dr. Sid Bruckert-Frisk

INVOICE

13530

DATE

3/25/22