



PATIENT PRESENTING CLINICAL SIGNS

Mercy Philips History: Routine evaluation of hips for agility. Dog is healthy and active. No limping
Abnormal PE/Chem/CBC/UA Results:

SPECIES RADIOGRAPHIC STUDY OF THE PELVIS

Canine A ventrodorsal projection of the pelvis is provided for review.

BREED RADIOGRAPHIC FINDINGS

German Shepherd The osseous and surrounding soft tissue structures of the pelvis are within normal limits. Both coxofemoral joints present smooth osseous margins. The joint space of both coxofemoral joints is mildly diverging medially.

SEX RADIOGRAPHIC DIAGNOSIS

Female

- Normal pelvis and coxofemoral joints

AGE INTERPRETATION OF THE FINDINGS & FURTHER RECOMMENDATIONS

2 Years 1 Month The radiographic study of the pelvis presents without clinically relevant pathology. There are no limitations for the intended use of the dog.

INTERPRETED BY

Sebastian Schaub,
DVM Dr. med. vet.
DipECVDI

HOSPITAL NAME

Blairstown AH

REFERRING VET

Dr. Leal

INVOICE

14477

DATE

3/24/22



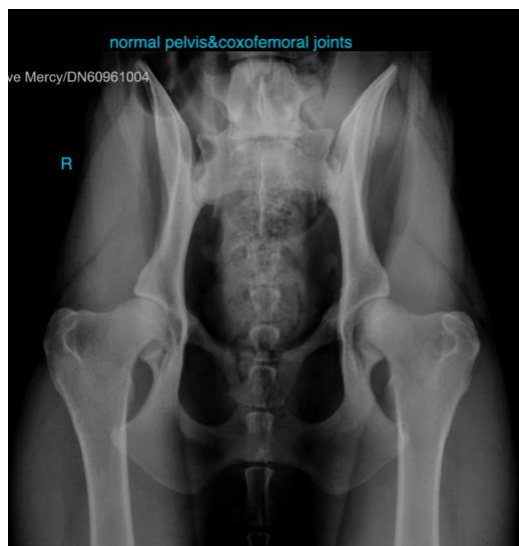

The information and recommendations provided are based on the images presented by the referring veterinarian/sonographer. No evaluation can be communicated regarding pathology that was not visible in the image/video clips provided.



PATIENT

Thank you for this referral. If the clinical or image interpretation does not parallel your findings or if I can be of any further assistance please contact me.

Mercy Philips

SPECIES

Sebastian Schaub, Sebastian Schaub, DVM, Dr. med. vet. DipECVDI
sebast.schaub@gmail.com

Canine

BREED

German Shepherd

SEX

Female

AGE

2 Years 1 Month

INTERPRETED BY

Sebastian Schaub,
DVM Dr. med. vet.
DipECVDI

HOSPITAL NAME

Blairstown AH

REFERRING VET

Dr. Leal

INVOICE

14477

DATE

3/24/22