



PATIENT PRESENTING CLINICAL SIGNS

Hemmingway Cornett

History: limping on hind left paw, was stepped on by person 3 days ago. Painful upon flexion of right stifle.
Abnormal PE/Chem/CBC/UA Results: unremarkable

SPECIES

Feline

RADIOGRAPHIC STUDY OF THE PELVIS & STIFLE JOINTS

A complete set of radiographs of the pelvis and the stifle joints is provided for review.

BREED

DSH

RADIOGRAPHIC FINDINGS

The osseous and surrounding soft tissue structures of the pelvis are within normal limits. Both coxofemoral joints present smooth osseous margins and congruent joint spaces.

SEX

Neutered Male

The patella bilaterally presents with mild enthesophyte formation at the cranial aspect. Otherwise, the osseous margins of both stifle joints are smooth and there is no evidence of intracapsular swelling.

RADIOGRAPHIC DIAGNOSIS

AGE

10 Years

- Normal pelvis
- Normal stifle joints bilaterally, but mild enthesophyte formation cranial aspect of the patella

INTERPRETATION OF THE FINDINGS & FURTHER RECOMMENDATIONS

INTERPRETED BY

The radiographic study is negative for pathology, explaining the hind limb lameness.

Sebastian Schaub,
DVM Dr. med. vet.
DipECVDI

HOSPITAL NAME

St. Catharines AH

REFERRING VET

Dr. Mena

INVOICE

14482

DATE

3/24/22





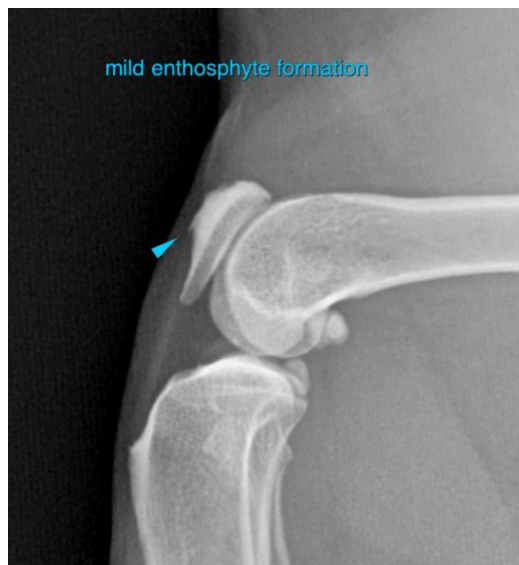

PATIENT

Hemmingway Cornett

The information and recommendations provided are based on the images presented by the referring veterinarian/sonographer. No evaluation can be communicated regarding pathology that was not visible in the image/video clips provided.

SPECIES

Feline

Thank you for this referral. If the clinical or image interpretation does not parallel your findings or if I can be of any further assistance please contact me.

Sebastian Schaub, Sebastian Schaub, DVM, Dr. med. vet. DipECVDI
sebast.schaub@gmail.com

BREED

DSH

SEX

Neutered Male

AGE

10 Years

INTERPRETED BY

Sebastian Schaub,
DVM Dr. med. vet.
DipECVDI

HOSPITAL NAME

St. Catharines AH

REFERRING VET

Dr. Mena

INVOICE

14482

DATE

3/24/22