



**PATIENT PRESENTING CLINICAL SIGNS**

Rocky Niles limping

**RADIOGRAPHIC STUDY OF THE PELVIS**

**SPECIES** A full set of radiographs of the pelvis is provided for review. Radiographs are provided in JPEG file format.

Canine

**RADIOGRAPHIC FINDINGS**

**BREED** Both coxofemoral joints present moderate osteophyte new bone formation. The femoral heads bilaterally are misshapen by the osteophyte formation. The acetabular groove bilaterally is shallow and the center of the femoral heads is lateral to the dorsal acetabular rim. The joint space of the coxofemoral joints is incongruent.

Cockapoo

**SEX** The volume of the soft tissue shadow of the right thigh musculature is decreased in comparison to the contralateral limb.

**MN RADIOGRAPHIC DIAGNOSIS**

- AGE**
- Advanced degenerative osteoarthritis coxofemoral joints bilaterally due to hip dysplasia
  - Disuse atrophy right thigh musculature

7 Years

**INTERPRETATION OF THE FINDINGS & FURTHER RECOMMENDATIONS**

**INTERPRETED BY**

The degenerative joint disease of the coxofemoral joints can be a source for the described hind limb lameness – the muscle atrophy indicates predominant right hind limb lameness.

Sebastian Schaub, DVM  
Dr. med. vet. DipECVDI

**HOSPITAL NAME**

The Collegeway  
Animal Hospital

**REFERRING VET**

Dr. Ehab Hanna

**INVOICE**

57313

**DATE**

3-20-23



**PATIENT**

Rocky Niles

**SPECIES**

Canine

**BREED**

Cockapoo

**SEX**

MN

**AGE**

7 Years

**INTERPRETED BY**

Sebastian Schaub, DVM  
Dr. med. vet. DipECVDI



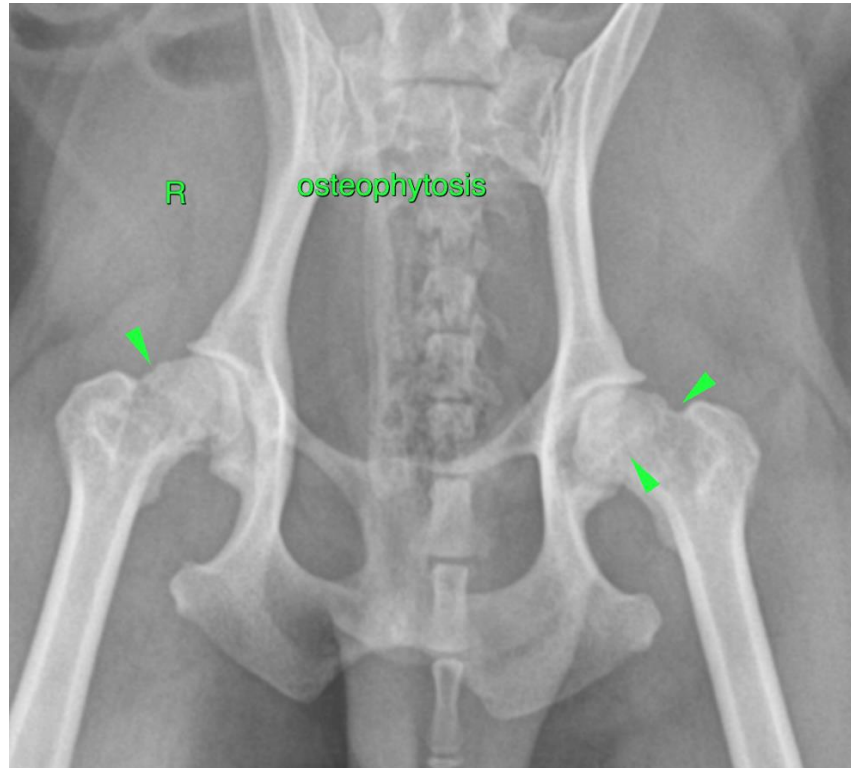

**HOSPITAL NAME**

The Collegeway  
Animal Hospital

The information and recommendations provided are based on the images presented by the referring veterinarian/sonographer. No evaluation can be communicated regarding pathology that was not visible in the image/video clips provided.

**REFERRING VET**

Dr. Ehab Hanna

Thank you for this referral. If the clinical or image interpretation does not parallel your findings or if I can be of any further assistance please contact me.

**Sebastian Schaub**, Sebastian Schaub, DVM, Dr. med. vet. DipECVDI  
sebast.schaub@gmail.com

**INVOICE**

57313

**DATE**

3-20-23