



PATIENT PRESENTING CLINICAL SIGNS

Luna Whitton Luna always plays hard. On Thursday(3/16) Rita noticed blood from one of her toes. At 1st she was putting weight on it. She stopped putting weight on it yesterday afternoon (3/19). She has stayed NWB for about 1 day. She is leaving the paw alone for the most part. Also noticed heat in the paw today.

SPECIES Abnormal PE/Chem/CBC/UA Results: RIGHT FRONT 4/5 LAME. NAIL ON D4 RIGHT FRONT STARTING TO GROW BACK AFTER TEARING OFF- VERY TENDER. NO OBVIOUS INFECTION. NO DIGITAL SWELLING. NO PAIN IN ANY JOINT, MUSCLE, TENDON OF THE LIMB.
Canine

RADIOGRAPHIC STUDY OF THE RIGHT CARPUS

BREED Radiographs of the right carpal joint in three imaging planes are provided for review.

Australian Cattle Dog
Mix

RADIOGRAPHIC FINDINGS

The osseous and surrounding soft tissue structures of the carpal joint present no abnormalities.

SEX The distal diaphysis of the third metacarpal bone presents a mild coarse trabecular pattern and sclerotic line coursing in a distal to proximal direction.

FS The metacarpophalangeal joint of the third phalanx presents moderate osteophyte new bone formation.

AGE RADIOGRAPHIC DIAGNOSIS

6 Years, 8 Months

- Degenerative osteoarthritis metacarpophalangeal joint right front paw
- Suspect healed long oblique fracture third metacarpal bone right front paw
- Normal right carpal joint

INTERPRETED BY

Sebastian Schaub, DVM
Dr. med. vet. DipECVDI

INTERPRETATION OF THE FINDINGS & FURTHER RECOMMENDATIONS

The radiographic study presents without abnormalities, explaining the acute onset of right front limb lameness.

HOSPITAL NAME

Elizabeth Animal
Hospital

REFERRING VET

Leon Anderson, DVM

INVOICE

57322

DATE

3-20-23



PATIENT

Luna Whitton

SPECIES

Canine

BREED

Australian Cattle Dog
Mix

SEX

FS

AGE

6 Years, 8 Months

INTERPRETED BY

Sebastian Schaub, DVM
Dr. med. vet. DipECVDI

HOSPITAL NAME

Elizabeth Animal
Hospital

REFERRING VET

Leon Anderson, DVM

INVOICE

57322

DATE

3-20-23





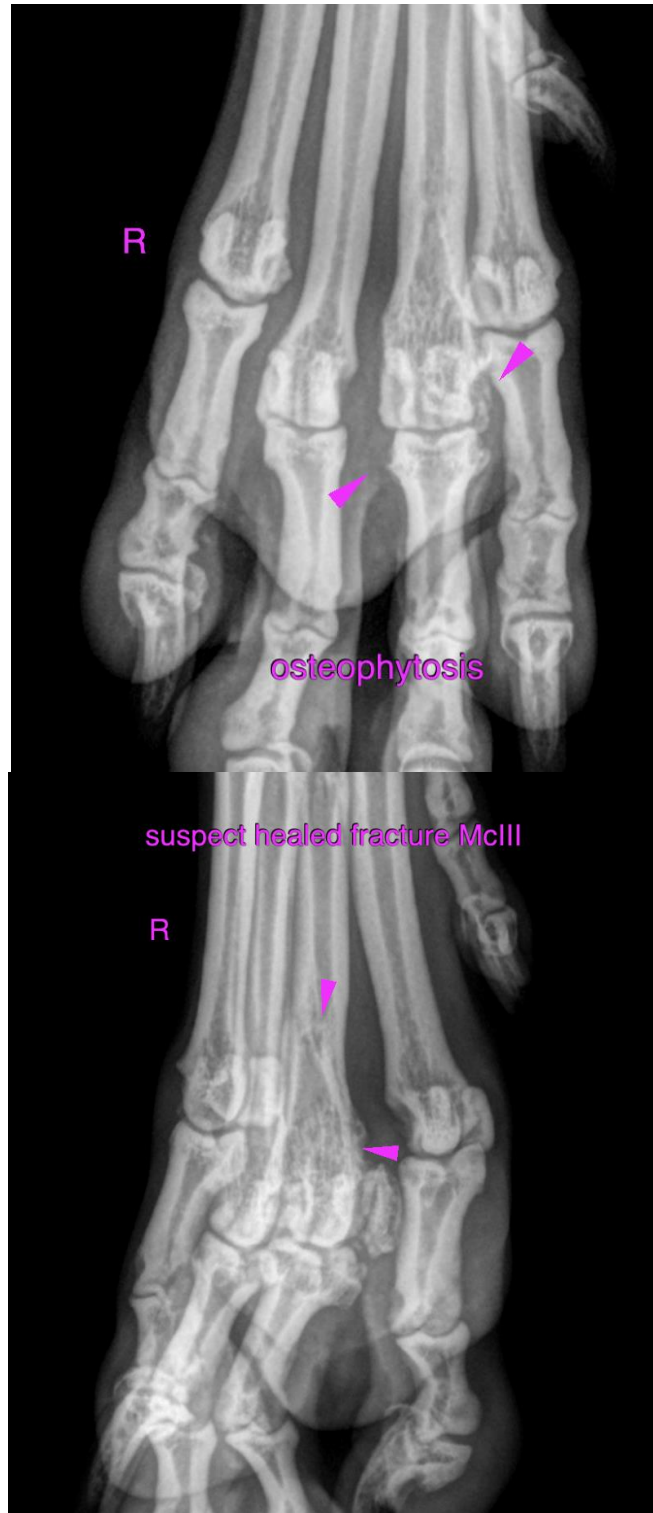

PATIENT

Luna Whitton

SPECIES

Canine

The information and recommendations provided are based on the images presented by the referring veterinarian/sonographer. No evaluation can be communicated regarding pathology that was not visible in the image/video clips provided.

BREED

Australian Cattle Dog
Mix

Thank you for this referral. If the clinical or image interpretation does not parallel your findings or if I can be of any further assistance please contact me.

Sebastian Schaub, Sebastian Schaub, DVM, Dr. med. vet. DipECVDI
sebast.schaub@gmail.com

SEX

FS

AGE

6 Years, 8 Months

INTERPRETED BY

Sebastian Schaub, DVM
Dr. med. vet. DipECVDI

HOSPITAL NAME

Elizabeth Animal
Hospital

REFERRING VET

Leon Anderson, DVM

INVOICE

57322

DATE

3-20-23