



PATIENT PRESENTING CLINICAL SIGNS

Daisy Yazdani Daisy is a 12-year-old spayed female Siamese presented for a general physical exam, As per the owner's statements: Limping on her right hind leg that was noticed about 3 weeks ago and it seems it is worse over the last week. On the exam: BAR HP. chest clear. No heart murmur . Not bearing weight on her right hind leg. Pain elicited upon palpation right stifle joint. Palpation on the right stifle joint was hard and swollen. Inhouse BW was unremarkable except mild anemia.

Feline

RADIOGRAPHIC STUDY OF THE STIFLE JOINTS

Radiographs of the stifle joints in two orthogonal imaging planes are provided for review.

BREED

RADIOGRAPHIC FINDINGS

Siamese

Both stifle joints present smooth osseous margins and without signs of intracapsular soft tissue swelling. A small (<1.5 mm) well-defined mineralization is superimposed on the cranial compartment of the stifle joints, level with the cranial horn of the medial meniscus.

SEX

Spayed

At the medioproximal aspect of the right stifle joint, an ill-defined soft tissue swelling is seen, measuring approximately 4 cm in size with interspersed irregular mineralization. The osseous structures level with the swelling present no abnormalities.

AGE

RADIOGRAPHIC DIAGNOSIS

12 Years

- Periarticular soft tissue swelling/mass with dystrophic medioproximal aspect right stifle joint
- Normal stifle joints bilaterally, with incidental mineralization cranial horn medial meniscus

INTERPRETED BY

Sebastian Schaub, DVM
Dr. med. vet. DipECVDI

INTERPRETATION OF THE FINDINGS & FURTHER RECOMMENDATIONS

The focal soft tissue swelling/mass with dystrophic mineralization is concerning for primary soft tissue neoplasm – such as sarcoma. Theoretically local inflammation with dystrophic mineralization is a potential, but the odds are low. If not done so yet, recommend FNA sampling/biopsy of the firm swelling to confirm the diagnosis. If neoplasia is confirmed, amputation of the right hind limb might be an option here.

Recommend full tumor staging.

HOSPITAL NAME

Beaches-Fallingbrook
Veterinary Clinic

REFERRING VET

Dr Sam Shahsavari

INVOICE

57320

DATE

3-20-23



PATIENT

Daisy Yazdani

SPECIES

Feline

BREED

Siamese

SEX

Spayed

AGE

12 Years

INTERPRETED BY

Sebastian Schaub, DVM
Dr. med. vet. DipECVDI

HOSPITAL NAME

Beaches-Fallingbrook
Veterinary Clinic

REFERRING VET

Dr Sam Shavsavari

INVOICE

57320

DATE

3-20-23





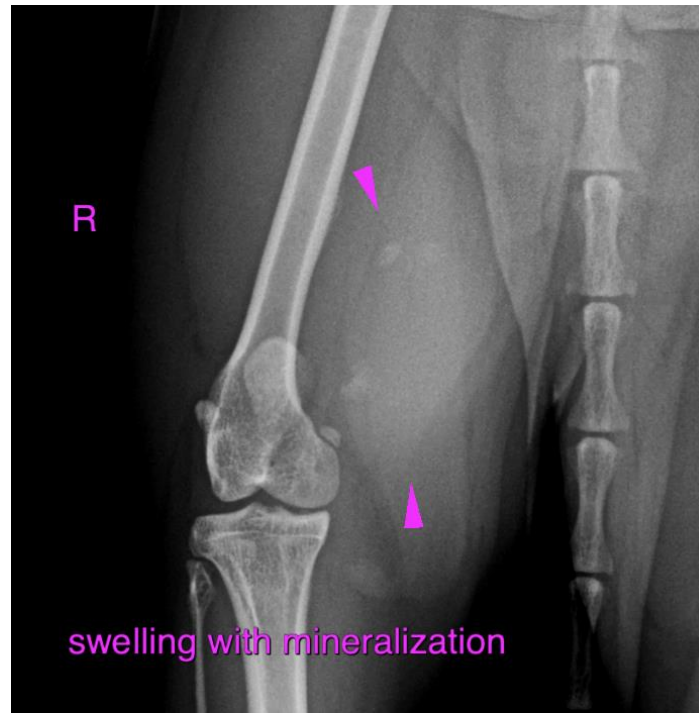

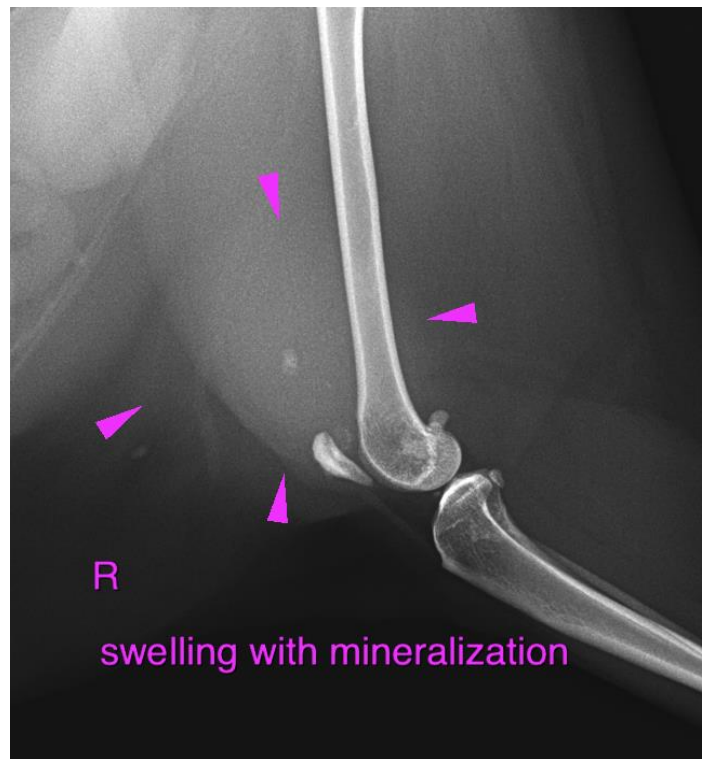

PATIENT

Daisy Yazdani

The information and recommendations provided are based on the images presented by the referring veterinarian/sonographer. No evaluation can be communicated regarding pathology that was not visible in the image/video clips provided.

SPECIES

Feline

Thank you for this referral. If the clinical or image interpretation does not parallel your findings or if I can be of any further assistance please contact me.

BREED

Siamese

Sebastian Schaub, Sebastian Schaub, DVM, Dr. med. vet. DipECVDI
sebast.schaub@gmail.com

SEX

Spayed

AGE

12 Years

INTERPRETED BY

Sebastian Schaub, DVM
Dr. med. vet. DipECVDI

HOSPITAL NAME

Beaches-Fallingbrook
Veterinary Clinic

REFERRING VET

Dr Sam Shavsavari

INVOICE

57320

DATE

3-20-23