



PATIENT

Kiesha Brasfield

SPECIES

Canine

BREED

Husky

SEX

Female Spayed

AGE

5Y

WEIGHT

45lbs

INTERPRETED BY

Sebastian Schaub, DVM
Dr. med. vet.
DipECVDI

IMAGING PERFORMED BY

Dr. Burge

HOSPITAL NAME

Wilson Veterinary
Hospital

REFERRING VET

Dr. Vitale

INVOICE

74009

DATE

3-2-26

PRESENTING CLINICAL SIGNS

- Originally presented for abnormal vaginal discharge in December 2025, 4-6 weeks after heat cycle
- Ultrasound at that time did not support pyometra, but found abnormal thickening of the uterine body and a large cystic structure on the uterus or left ovary
- Laparoscopic OHE attempted 1/7/26, but became an open laparotomy due to friable uterine body and large cystic structure on left ovary
- Patient developed hemoabdomen 1/8/26. Exploratory performed and added ligatures to all areas despite there not be an obvious single source of bleeding.
- Patient developed PU/PD for several weeks following surgery despite negative urine culture
- Pet developed chronic right pelvic limb lameness after surgery - no orthopedic abnormalities found to date, concern for vascular issue/embolism or possible IVDD
- PU/PD resolved in the last ~2 weeks

COMPUTED TOMOGRAPHY OF THE THORACIC AND LUMBAR SPINE & ABDOMEN

A high resolution pre- and post-contrast CT study of the abdomen, thoracic and lumbar spine are provided for review.

COMPUTED TOMOGRAPHIC FINDINGS

Spine

THE LAST RIB BEARING VERTEBRA IS COUNTED AS T13.

The osseous and soft tissue structures of the thoracic and lumbar spine reveal no abnormalities; the dural tube presents the expected diameter throughout and has a physiological attenuating pattern without pathological contrast enhancement.

Abdomen

The serosal fat presents normal attenuation behavior. There is no evidence of peritoneal effusion or peritonitis.

The large vascular structures present a homogeneous contrast filling without intraluminal filling defects.

Both kidneys present within normal limits for size, shape and organ architecture. After contrast administration, a bilaterally symmetric and uniform nephro- and pyelogram is noted.

The adrenal glands are within normal limits for size, shape and organ architecture.

Both liver and spleen present with normal shape, even surface, uniformly attenuating parenchyma and homogeneous contrast enhancement, unremarkable.

The pancreas is evenly contoured; the pancreatic parenchyma is homogeneous and presents uniform contrast enhancement.

The position, delineation, wall and content of the gastrointestinal tract are considered within normal limits throughout.

The bony and surrounding soft tissue structures reveal no abnormalities.

COMPUTED TOMOGRAPHIC DIAGNOSIS

- Normal thoracic & lumbar spine
- Normal abdomen



PATIENT

Kiesha Brasfield

SPECIES

Canine

BREED

Husky

SEX

Female Spayed

AGE

5Y

WEIGHT

45lbs

INTERPRETED BY

Sebastian Schaub, DVM
Dr. med. vet.
DipECVDI

IMAGING PERFORMED BY

Dr. Burge

HOSPITAL NAME

Wilson Veterinary
Hospital

REFERRING VET

Dr. Vitale

INVOICE

74009

DATE

3-2-26

INTERPRETATION OF THE FINDINGS & FURTHER RECOMMENDATIONS

The CT study reveals no abnormalities and an underlying cause for the presenting clinical signs cannot be specified. The CT study reveals no evidence of extradural myelocompression nor signs of arterial thrombus formation.



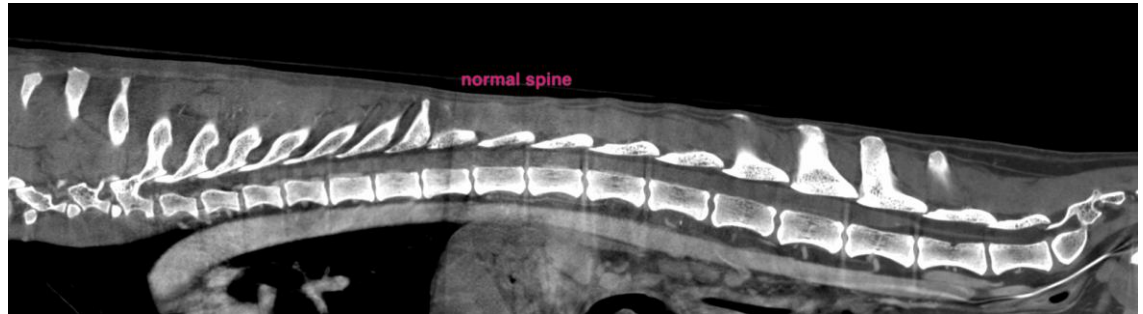

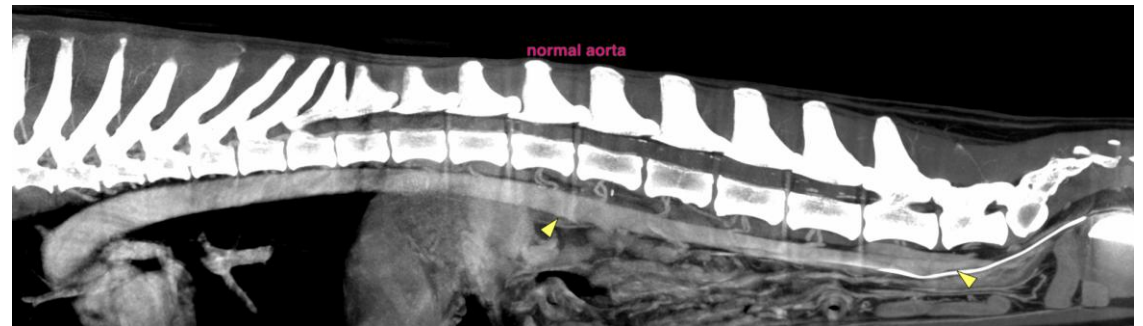

The information and recommendations provided are based on the images presented by the referring veterinarian/sonographer. No evaluation can be communicated regarding pathology that was not visible in the image/video clips provided.

Thank you for this referral. If the clinical or image interpretation does not parallel your findings or if I can be of any further assistance please contact me.

Sebastian Schaub, Sebastian Schaub, DVM, Dr. med. vet. DipECVDI
info@sonopath.com