



PATIENT PRESENTING CLINICAL SIGNS

Mikki Mufti Vomiting more than 15 times since yesterday, Examining under tongue no strain found. need to rule out foreign body. Bloodwork within normal limit.

SPECIES RADIOGRAPHIC STUDY OF THE ABDOMEN

Feline Radiographs of the abdomen in three imaging planes are provided for review.

BREED RADIOGRAPHIC FINDINGS

Maine Coon The surrounding bony structures are within normal limits.

No abnormalities of the extraabdominal soft tissues are noted. The abdominal wall is smooth and thin.

SEX

Neutered Male The serosal detail is maintained throughout the peritoneal and retroperitoneal space.

The liver is appropriate in position, size and presents uniform opacity.

AGE

1 Year The splenic head is in the anticipated position and within normal limits for size and opacity. The splenic body and tail are considered normal for position, size, shape and opacity.

Both kidneys are seen and present with normal size, shape, delineation and opacity. The urinary bladder is in its anticipated position. No radiopaque calculi are noted throughout the upper and lower urinary tract.

INTERPRETED BY

Sebastian Schaub, DVM
Dr. med. vet. DipECVDI

The stomach is in its anticipated position and contains a mild amount of gas and fluid.

HOSPITAL NAME

Truscott Animal Hospital

In the cranioventral abdomen, a small intestinal segment in the cranioventral abdomen contains nearly rectangular shaped foamy material. The small intestinal loops are generalized mildly dilated by gas and fluid.

The small intestinal loops are of even diameter and non-dilated, a small amount of gas is seen within the small intestinal loops and considered within normal limits.

REFERRING VET

Erini Abraham

The colon is seen in the expected position and presents with appropriate content.

RADIOGRAPHIC DIAGNOSIS

- Suspect segmental small intestinal mechanical obstruction
- Secondary gastric emptying disorder

INVOICE

50652

INTERPRETATION OF THE FINDINGS & FURTHER RECOMMENDATIONS

DATE

3-2-22

The findings are highly suggestive with segmental small intestinal mechanical obstruction, suspect intestinal foreign body. Maine Coon cats are predisposed for intussusception of the intestinal tract, but I cannot appreciate a significant dilated small intestinal loop. Due to the time span, repeating the radiographs of the abdomen to recheck if the supposed foreign material is still visible or an ultrasound examination of the abdomen are recommended before surgical intervention – material might have already passed the small intestinal tract.



PATIENT

Mikki Mufti

SPECIES

Feline

BREED

Maine Coon

SEX

Neutered Male

AGE

1 Year

INTERPRETED BY

Sebastian Schaub, DVM
Dr. med. vet. DipECVDI

HOSPITAL NAME

Truscott Animal
Hospital

REFERRING VET

Erini Abraham

INVOICE

50652

DATE

3-2-22



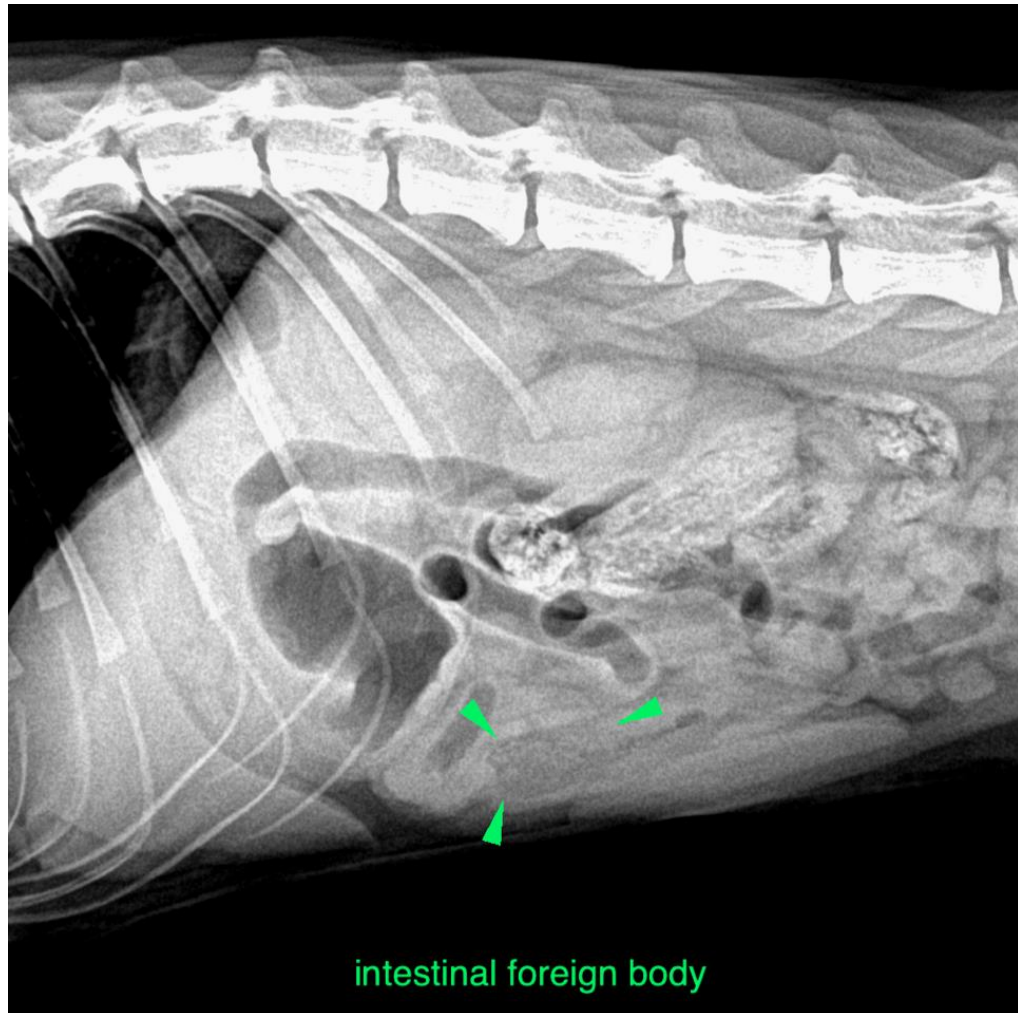

The information and recommendations provided are based on the images presented by the referring veterinarian/sonographer. No evaluation can be communicated regarding pathology that was not visible in the image/video clips provided.

Thank you for this referral. If the clinical or image interpretation does not parallel your findings or if I can be of any further assistance please contact me.

Sebastian Schaub, Sebastian Schaub, DVM, Dr. med. vet. DipECVDI
sebast.schaub@gmail.com