

**PATIENT**

Timmy Kraeutler

**PRESENTING CLINICAL SIGNS**

O noticed pt was breathing more rapidly ~45 BPM, slightly decreased appetite.  
Abnormal PE/Chem/CBC/UA Results: CBC/Chemistry WNLs

**SPECIES**

Feline

**RADIOGRAPHIC STUDY OF THE THORAX**

Radiographs of the thorax in two imaging planes are provided for review.

**BREED**

Domestic Short Hair

**RADIOGRAPHIC FINDINGS**

The surrounding bony structures are within normal limits.

The extrathoracic soft tissues present homogeneous without abnormalities.

**SEX**

The heart is of normal size and shape, there is no evidence of cardiac chamber or vascular enlargement. The pulmonary vasculature is within normal limits.

**MN**

The trachea is normal in diameter and presents the anticipated course. The luminal outline of the trachea is smooth.

**AGE**

2 Years, 8 Months

Multifocal mild to moderate peribronchial cuffing is appreciated.

**INTERPRETED BY**

Sebastian Schaub, DVM  
Dr. med. vet. DipECVDI

The lung parenchyma presents the expected architecture and opacity; the intrapulmonary vascular branching is seen up to the third order lung vessels.

The diaphragm is well delineated with even surface and the expected mild cranial bulging of the diaphragmatic cupola.

**RADIOGRAPHIC DIAGNOSIS**

- Bronchial lung pattern without signs of air-trapping

**HOSPITAL NAME**

POCONO PEAK  
VETERINARY  
CENTER

**INTERPRETATION OF THE FINDINGS & FURTHER RECOMMENDATIONS**

The bronchial lung pattern is suggestive for underlying feline bronchial disease (('feline asthma') – inflammatory non-infectious (e.g. allergic, eosinophilic, mixed) is considered more likely than underlying infectious bronchitis. The finding can be a source for the described clinical signs.

**REFERRING VET**

Dr. Samantha  
Thompson

**INVOICE**

51041

**DATE**

3-19-22



**PATIENT**

Timmy Kraeutler

**SPECIES**

Feline

**BREED**

Domestic Short Hair

**SEX**

MN

**AGE**

2 Years, 8 Months

**INTERPRETED BY**

Sebastian Schaub, DVM  
Dr. med. vet. DipECVDI

**HOSPITAL NAME**

POCONO PEAK  
VETERINARY  
CENTER

**REFERRING VET**

Dr. Samantha  
Thompson

**INVOICE**

51041

**DATE**

3-19-22



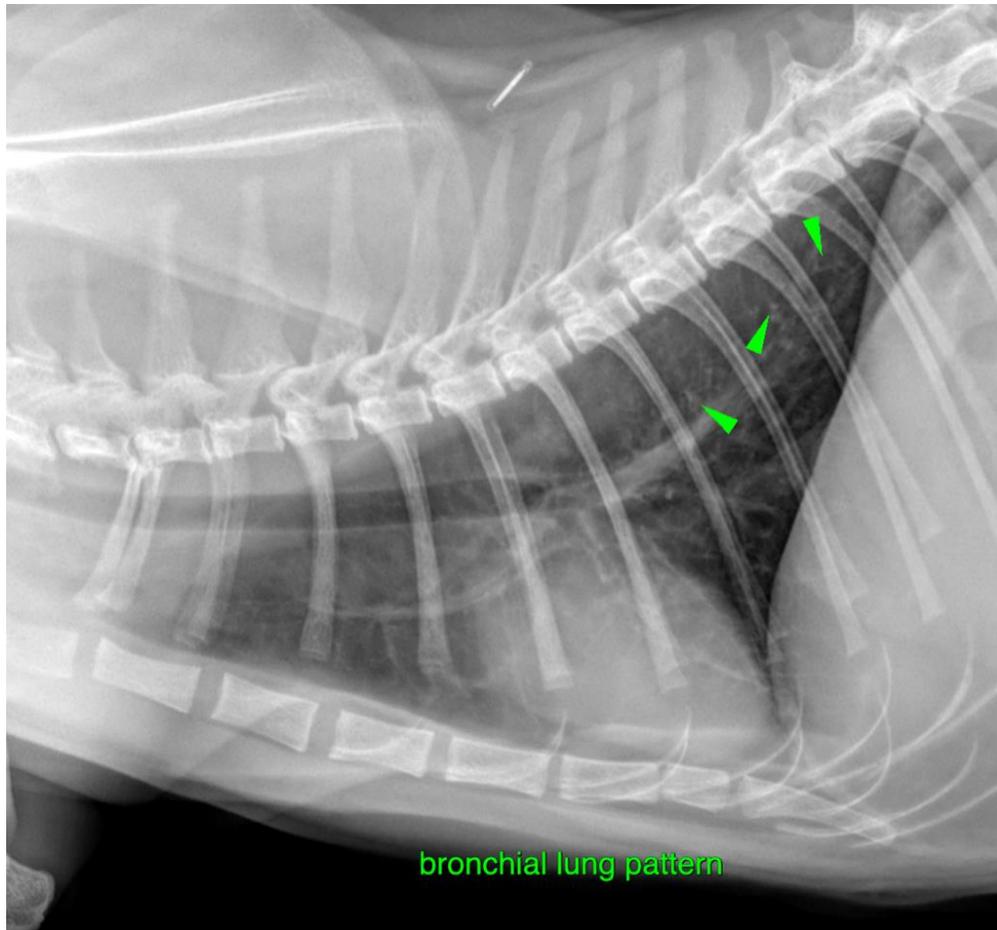

The information and recommendations provided are based on the images presented by the referring veterinarian/sonographer. No evaluation can be communicated regarding pathology that was not visible in the image/video clips provided.

Thank you for this referral. If the clinical or image interpretation does not parallel your findings or if I can be of any further assistance please contact me.

**Sebastian Schaub**, Sebastian Schaub, DVM, Dr. med. vet. DipECVDI  
sebast.schaub@gmail.com