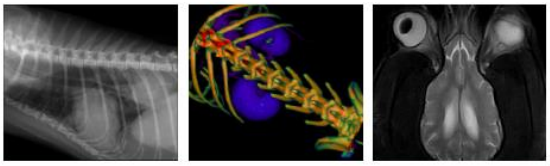

SonoPath.com
1-800-838-4268 info@sonopath.com

PATIENT

Macie Watson

SPECIES

Canine

BREED

Boxer

SEX

Female

AGE

7 Months

INTERPRETED BY

Sebastian Schaub, DVM
Dr. med. vet. DipECVDI

HOSPITAL NAME

Pacific Avenue
Veterinary Clinic

REFERRING VET

Dr. Sid Bruckert-Frisk

INVOICE

50629

DATE

3-1-22

PRESENTING CLINICAL SIGNS

lame left stifle 1 week. Pain and swelling

RADIOGRAPHIC STUDY OF THE LEFT STIFLE JOINT

Radiographs of the left stifle joint in two imaging planes are provided for review.

RADIOGRAPHIC FINDINGS

The growth plates are age related open.

In the craniocaudal projection of the stifle joint, text embedded in the image is superimposed on the left stifle joint.

The osseous margins of the left stifle joint are smooth, and there is evidence of mild intracapsular swelling.

RADIOGRAPHIC DIAGNOSIS

- Equivocal articular swelling left stifle joint

INTERPRETATION OF THE FINDINGS & FURTHER RECOMMENDATIONS

The radiographic study of the left stifle joint presents without abnormalities of the osseous structures. The mild increased intracapsular swelling can still present a normal age related variant. Recommend a clinical trial with NSAID and rest – reevaluate the patient if clinical signs are refractory to conservative management. If follow up radiographs are performed, consider radiographs of the right stifle joint for comparison.

SonoPath Teleradiology

EDUCATIONAL TELECONSULTATION SERVICES™

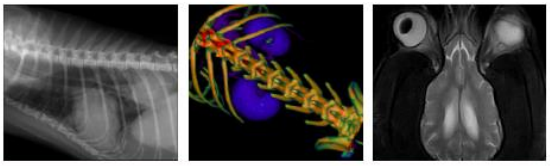

SonoPath.com
1-800-838-4268 info@sonopath.com

PATIENT

Macie Watson

SPECIES

Canine

BREED

Boxer

SEX

Female

AGE

7 Months

INTERPRETED BY

Sebastian Schaub, DVM
Dr. med. vet. DipECVDI

HOSPITAL NAME

Pacific Avenue
Veterinary Clinic

REFERRING VET

Dr. Sid Bruckert-Frisk

INVOICE

50629

DATE

3-1-22

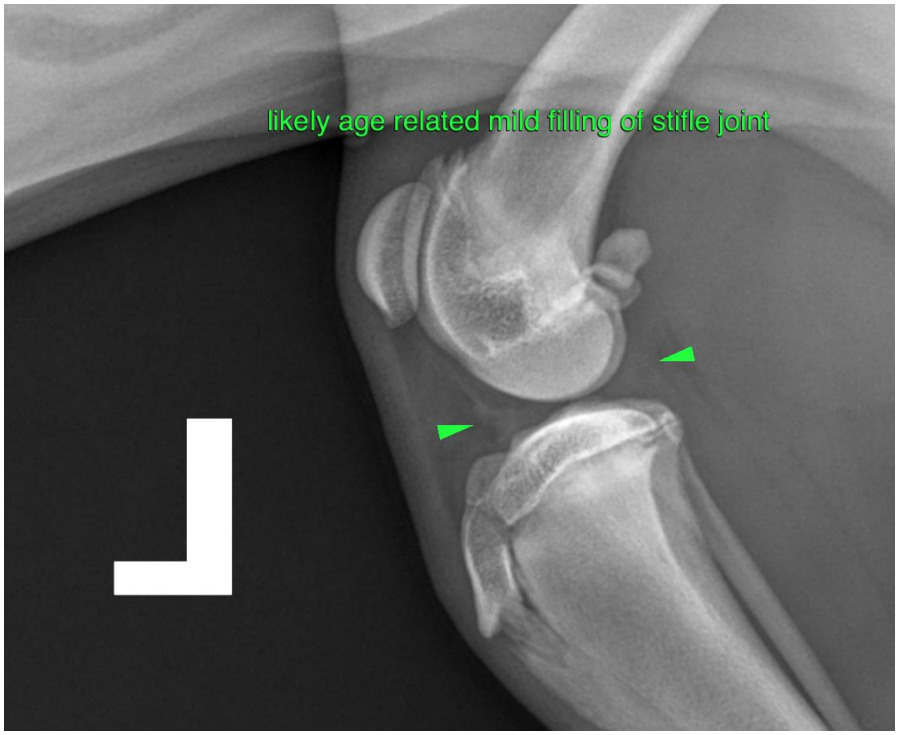

The information and recommendations provided are based on the images presented by the referring veterinarian/sonographer. No evaluation can be communicated regarding pathology that was not visible in the image/video clips provided.

Thank you for this referral. If the clinical or image interpretation does not parallel your findings or if I can be of any further assistance please contact me.

Sebastian Schaub, Sebastian Schaub, DVM, Dr. med. vet. DipECVDI
sebast.schaub@gmail.com