



PATIENT

Boss Cruz

PRESENTING CLINICAL SIGNS

Ataxia affecting pelvic limbs; started 4 months ago. Symptoms have improved since then but still affecting pelvic limbs.

SPECIES

Canine

COMPUTED TOMOGRAPHY OF THE THORACIC & LUMBAR SPINE

A high resolution pre- and post-contrast CT study of the thoracic & lumbar spine is provided for review.

BREED

French Bulldog

COMPUTED TOMOGRAPHIC FINDINGS

All thoracic vertebra – but T1, T2, T11 and T13 – first lumbar vertebra and the sacrum present as hemivertebra.

SEX

Intact Male

The dural tube presents with an even diameter throughout, no abnormalities of the surrounding soft tissue structures are appreciated.

AGE

1 Year

COMPUTED TOMOGRAPHIC DIAGNOSIS

- Congenital malformation of multiple vertebra of the thoracic & lumbar spine and the sacrum

INTERPRETATION OF THE FINDINGS & FURTHER RECOMMENDATIONS

The current CT study of the thoracic & lumbar spine presents without abnormalities, explaining the ataxia. There is no evidence of compressive myelopathy. However, to rule out pathology such as subarachnoidal diverticulum a myelographic CT study or MRI study of the spine are warranted.

INTERPRETED BY

Sebastian Schaub, DVM
Dr. med. vet. DipECVDI

HOSPITAL NAME

Mobile Pet Imaging

REFERRING VET

Meaux

INVOICE

50132

DATE

2-7-22





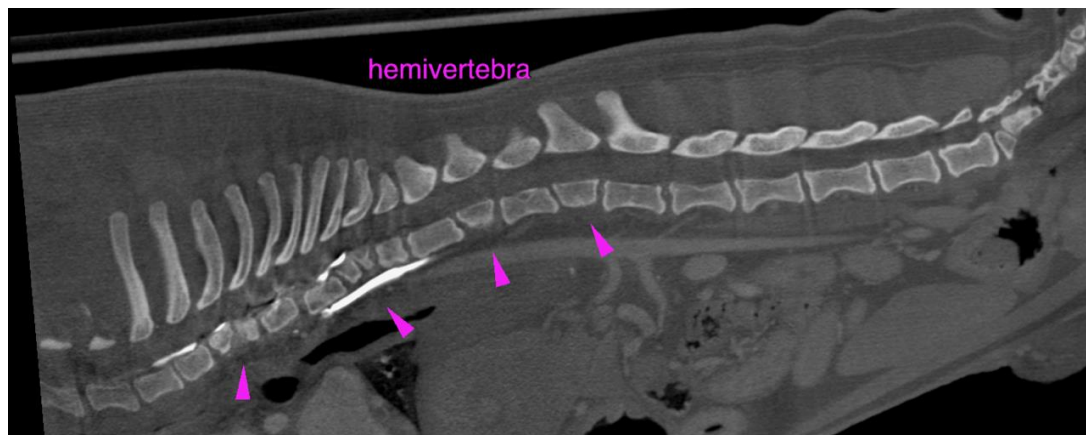

PATIENT

Boss Cruz

The information and recommendations provided are based on the images presented by the referring veterinarian/sonographer. No evaluation can be communicated regarding pathology that was not visible in the image/video clips provided.

SPECIES

Canine

Thank you for this referral. If the clinical or image interpretation does not parallel your findings or if I can be of any further assistance please contact me.

Sebastian Schaub, Sebastian Schaub, DVM, Dr. med. vet. DipECVDI
sebast.schaub@gmail.com

BREED

French Bulldog

SEX

Intact Male

AGE

1 Year

INTERPRETED BY

Sebastian Schaub, DVM
Dr. med. vet. DipECVDI

HOSPITAL NAME

Mobile Pet Imaging

REFERRING VET

Meaux

INVOICE

50132

DATE

2-7-22