



PATIENT PRESENTING CLINICAL SIGNS

Alafi Faust History from 2/20/23: 1 y/o im husky presents for diarrhea (yellow in color) every night for two weeks ago. O says P is acclimating well to new environment, but might have been because she went on vacation for two weeks. Also noticed some weight loss and frequent urination inside.

SPECIES Vomited bile once or twice in the last week, O says he ate a razor three weeks ago. O does not have proof of records, interested in neutering and vax. History from 2/27/23: 11 m HUSKY MIX presented for still vomiting and loose stool. Pet had been having loose stool every night since last visit. Pet is still eating and drinking. Today pet vomited one time and there was food from the night before in the vomit.

Canine

BREED Abnormal PE/Chem/CBC/UA Results: Physical Examination from 2/20/23 - Limited to visual PE d/t high FAS Key -- (N= Normal, A= Abnormal) Hydration: Appropriately hydrated Mentation: BAR, will sniff and accept treat, but will not tolerate exam or restraint EENT: No nasal discharge; clear no discharge OU; clean no debris AU; No cough on tracheal palpation. Oral Cavity: unable to do oral exam Lymph Nodes: did not palpate Skin: Good hair coat. CV/Respiratory: did not auscult Abd/GI: did not palpate Uro/Perineum: N Musculoskeletal: Ambulatory x4, no lameness noted.

Husky

SEX BCS 4/9 Neurological: Appropriate Fecal: NPS, clostridium Diagnostic Testing Needed: CBC/Chem, cPL, abd rads, fecal Declined Diagnostics/Treatments: abd rads Findings: CBC: elevated Eos r/o intestinal parasites, other Chem: WNL cPL: normal Exam Notes 2/27/23: Pet is BAR. Clear OU and AU. Normal on cardiothoracic auscultation. Soft and non-painful on abdominal palpation - very nervous on palpation. BCS 3.5-4/9. RECTAL EXAM: soft, yellow, "greasy" and strong odor fecal material.

Male

AGE

11 Months

RADIOGRAPHIC STUDY OF THE ABDOMEN

INTERPRETED BY

Radiographs of the abdomen in two imaging planes are provided for review.

Sebastian Schaub, DVM
Dr. med. vet. DipECVDI

RADIOGRAPHIC FINDINGS

The surrounding bony structures are within normal limits.

HOSPITAL NAME

No abnormalities of the extraabdominal soft tissues are noted. The abdominal wall is smooth and thin.

DPC Veterinary Hospital

The serosal detail is maintained throughout the peritoneal and retroperitoneal space.

The liver is appropriate in position, size and presents uniform opacity.

REFERRING VET

The splenic head is in the anticipated position and within normal limits for size and opacity. The splenic body and tail are considered normal for position, size, shape and opacity.

Dr. Rivera

Both kidneys are seen and present with normal size, shape, delineation and opacity. The urinary bladder is in its anticipated position. No radiopaque calculi are noted throughout the upper and lower urinary tract.

INVOICE

The stomach is in its anticipated position and presents normal content.

56966

The small intestinal loops are of even diameter and non-dilated, a small amount of gas is seen within the small intestinal loops and considered within normal limits.

DATE

The colon is seen in the expected position and contains unformed fecal material.

2-27-23

RADIOGRAPHIC DIAGNOSIS

- Unformed fecal material in colon



PATIENT

Alafi Faust

INTERPRETATION OF THE FINDINGS & FURTHER RECOMMENDATIONS

The radiographic study presents no abnormalities, explaining the presenting clinical signs. There is no evidence of radiopaque foreign material, abnormal gas pattern or signs for gastrointestinal mechanical obstruction.

SPECIES

Canine

BREED

Husky

SEX

Male

AGE

11 Months

INTERPRETED BY

Sebastian Schaub, DVM
Dr. med. vet. DipECVDI



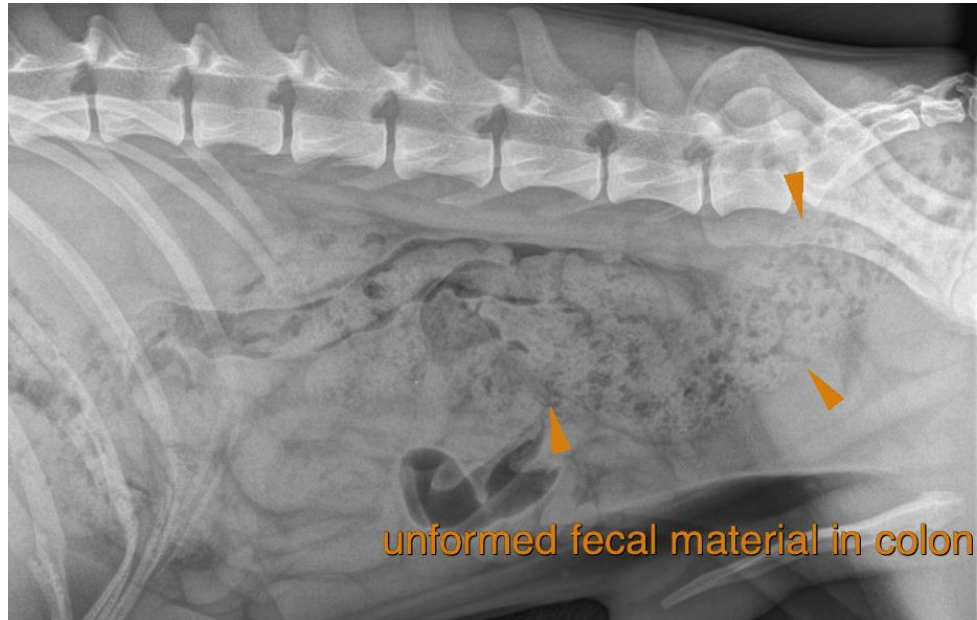

HOSPITAL NAME

DPC Veterinary
Hospital

The information and recommendations provided are based on the images presented by the referring veterinarian/sonographer. No evaluation can be communicated regarding pathology that was not visible in the image/video clips provided.

Thank you for this referral. If the clinical or image interpretation does not parallel your findings or if I can be of any further assistance please contact me.

REFERRING VET

Dr. Rivera

Sebastian Schaub, Sebastian Schaub, DVM, Dr. med. vet. DipECVDI
sebast.schaub@gmail.com

INVOICE

56966

DATE

2-27-23