



PATIENT PRESENTING CLINICAL SIGNS

Colby Bergstrom History: LPL second digit- previous nail cautery. Nil appears WNL. Nail bed- sero-muco-purulent discharge

SPECIES RADIOGRAPHIC STUDY OF THE HIND PAWS

Canine Radiographs of both hind paws in two orthogonal imaging planes are provided for review.

RADIOGRAPHIC FINDINGS

BREED

Mixed The unguis process of the distal phalanx of the second digit of the left hind paw is absent, the unguis crest presents moth eaten osteolytic lesions and a mild to moderate circumferential, homogeneous soft tissue swelling of the distal aspect of the respective digit is noted.

SEX

The osseous and surrounding soft tissue structures of the right hind paw are within normal limits.

Neutered Male

RADIOGRAPHIC DIAGNOSIS

AGE

- Monostotic semi-aggressive osteolytic lesion distal phalanx second digit left hind limb
- Normal right hind paw

6 Years

INTERPRETATION OF THE FINDINGS & FURTHER RECOMMENDATIONS

The findings of the second digit can present chronic osteomyelitis or neoplastic transformation (e.g., melanoma, squamous cell carcinoma). In both cases, amputation of the respective digit is the therapy of choice.

INTERPRETED BY

Sebastian Schaub,
DVM Dr. med. vet.
DipECVCI

HOSPITAL NAME

Belvedere VC

REFERRING VET

Lawrence Eden, DVM

INVOICE

14077

DATE

2/24/22





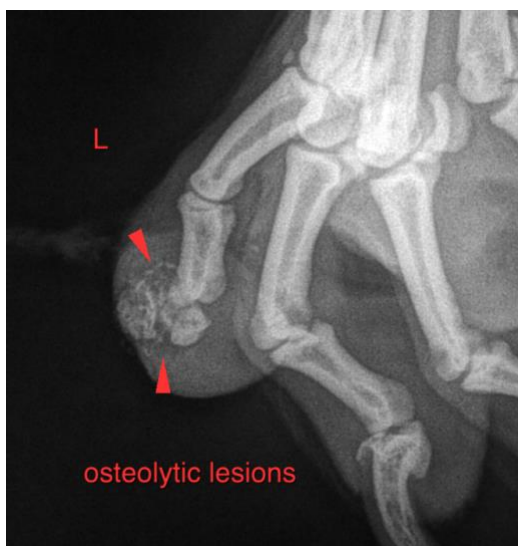

PATIENT

Colby Bergstrom

The information and recommendations provided are based on the images presented by the referring veterinarian/sonographer. No evaluation can be communicated regarding pathology that was not visible in the image/video clips provided.

SPECIES

Canine

Thank you for this referral. If the clinical or image interpretation does not parallel your findings or if I can be of any further assistance please contact me.

Sebastian Schaub, Sebastian Schaub, DVM, Dr. med. vet. DipECVDI
sebast.schaub@gmail.com

BREED

Mixed

SEX

Neutered Male

AGE

6 Years

INTERPRETED BY

Sebastian Schaub,
DVM Dr. med. vet.
DipECVDI

HOSPITAL NAME

Belvedere VC

REFERRING VET

Lawrence Eden, DVM

INVOICE

14077

DATE

2/24/22