



**PATIENT**

Bitzy Chastain

**PRESENTING CLINICAL SIGNS**

Pre COHAT CT

**SPECIES**

Canine

**COMPUTED TOMOGRAPHY OF THE SKULL**

A high resolution plain CT study of the skull is provided for review.

**BREED**

Jack Russell

**COMPUTED TOMOGRAPHIC FINDINGS**

The dentition is complete. A moderate amount of mineral attenuating material is attached to the crowns of premolar and molar teeth. Triadan 109, 110, 209 and 210 present a mild to moderate widening of the periodontal space.

**SEX**

Female Spayed

The nasal cavity presents the expected aerated spaces between thin & even conchae and turbinates with smooth mucosal lining.

**AGE**

5 Years, 5 Months

**COMPUTED TOMOGRAPHIC DIAGNOSIS**

- Dental tartar
- Periodontal disease 109, 110, 209 and 210

**INTERPRETATION OF THE FINDINGS & FURTHER RECOMMENDATIONS**

The CT study presents evidence of periodontal disease of the maxillary molar teeth. The remainder of the dentition present without evidence of significant periodontal disease or abscess formation. A complete dental workup has already performed.

**INTERPRETED BY**

Sebastian Schaub, DVM  
Dr. med. vet. DipECVDI

**HOSPITAL NAME**

South Bay Animal  
Hospital & Pet Resort

**REFERRING VET**

Dr. Atwal

**INVOICE**

50502

**DATE**

2-23-22



**PATIENT**

Bitzy Chastain

**SPECIES**

Canine

**BREED**

Jack Russell

**SEX**

Female Spayed

**AGE**

5 Years, 5 Months

**INTERPRETED BY**

Sebastian Schaub, DVM  
Dr. med. vet. DipECVDI

**HOSPITAL NAME**

South Bay Animal  
Hospital & Pet Resort

**REFERRING VET**

Dr. Atwal

**INVOICE**

50502

**DATE**

2-23-22



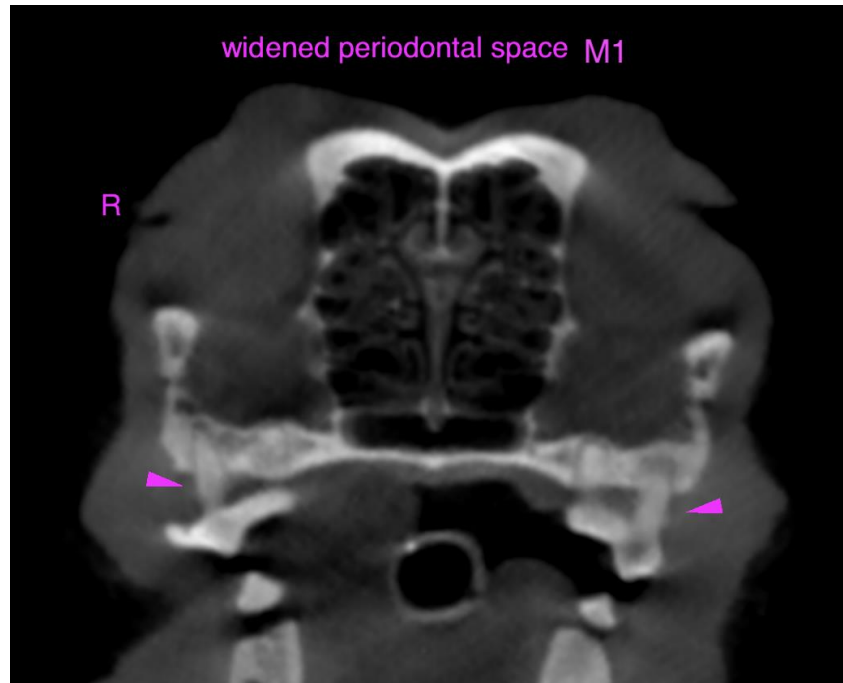

The information and recommendations provided are based on the images presented by the referring veterinarian/sonographer. No evaluation can be communicated regarding pathology that was not visible in the image/video clips provided.

Thank you for this referral. If the clinical or image interpretation does not parallel your findings or if I can be of any further assistance please contact me.

**Sebastian Schaub**, Sebastian Schaub, DVM, Dr. med. vet. DipECVDI  
sebast.schaub@gmail.com