



PATIENT PRESENTING CLINICAL SIGNS

Bella Walraven 2/8/23- Bella presented for having episodes of prolonged inspiratory efforts at night . O reported that she doesnt have signs of reverse sneezes or syncope. Radiographs were done to evaluate the throat and send to a radiologist for review. The next steps will be based on the review results.

SPECIES Radiographs normal P came in today due to having throat issues. O states that there has been no regerg or vomiting. P makes a throat sound even when sleeping. P made the noise while doing this PE and it sounds like a collapsing trachea sound. O has tried allergy meds that did not help. P had bloodwork ran at rDVM on Monday. This issu has been going on for approx 2 yrs. 2/22/23- CT and scope with retroflex was preformed. Retroflex shows inflammatory lesions in nasal area
Canine
BREED Abnormal PE/Chem/CBC/UA Results: no abnormalities notes.

Goldendoodle COMPUTED TOMOGRAPHY OF THE SKULL & THORAX

A high resolution pre- and post-contrast CT study of the skull and thorax are provided for review.

SEX COMPUTED TOMOGRAPHIC FINDINGS

FS Skull

The pictured parts of the dentition are complete and unremarkable in all jaw quadrants.

AGE The nasal cavity presents the expected aerated spaces between thin & even conchae and turbinates with smooth mucosal lining.

4 Years, 7 Months Both temporomandibular joints present congruent joint spaces with even subchondral bone surfaces and are considered within normal limits.

INTERPRETED BY Both tympanic bullae are aerated, the mucosal lining is not seen, the bony wall is smooth and thin. The external ear canals are within normal limits.

Sebastian Schaub, DVM
 Dr. med. vet. DipECVDI

HOSPITAL NAME The brain presents no deviation from normal anatomy and symmetry. The brain parenchyma is homogeneous and within normal limits for attenuation and distribution of contrast enhancement. The ventricular system is non-dilated and symmetric.

Neel Veterinary Hospital The submandibular and medial retropharyngeal lymph nodes are small and elongated with a normal short-to-long-axis-ratio is < 0.5, the attenuation and contrast enhancement pattern is uniform.

REFERRING VET The osseous and soft tissue structures of the neck are within normal limits.

Dr. Kishore Thorax

The bony and surrounding soft tissue structures are within normal limits.

INVOICE The sternal, cranial mediastinal and tracheobronchial lymph nodes are small elongated with a normal short-to-long-axis-ratio is < 0.5, the attenuation and contrast enhancement pattern is uniform and considered within normal limits.

56885 The cardiovascular structures including the pulmonary vasculature are within normal limits.

DATE The bronchial tree presents with regular branching and tapers uniformly towards the periphery as expected, the bronchial walls are thin and smooth. The bronchus-to-artery ratio is within normal limits.

2-22-23 The lung parenchyma presents the expected architecture and attenuation behavior.



PATIENT

Bella Walraven

Small incidental gas pockets are seen within the esophageal lumen, there is no evidence of abnormal dilation.

COMPUTED TOMOGRAPHIC DIAGNOSIS

SPECIES

Canine

- Normal skull including normal upper airways
- Normal thorax

BREED

Goldendoodle

INTERPRETATION OF THE FINDINGS & FURTHER RECOMMENDATIONS

The CT study presents without macromorphological abnormalities, explaining the presenting clinical signs – the upper and lower airways are aerated, and no abnormal swelling or mechanical obstruction is appreciated. Regarding the history, inflammatory changes of the mucosal lining of the nasopharynx are appreciated.

SEX

FS

AGE

4 Years, 7 Months

INTERPRETED BY

Sebastian Schaub, DVM
Dr. med. vet. DipECVDI

HOSPITAL NAME

Neel Veterinary
Hospital



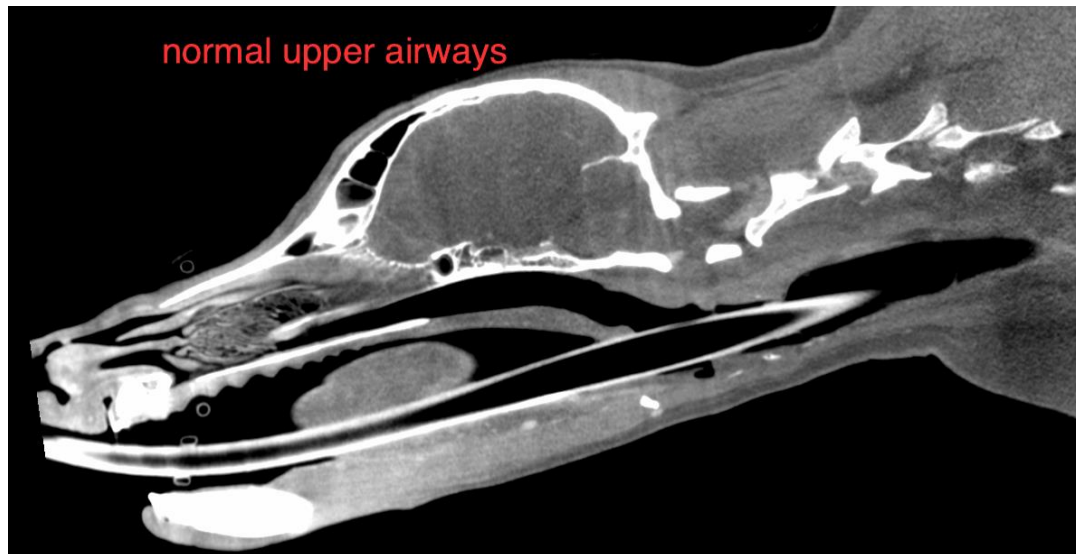

REFERRING VET

Dr. Kishore

The information and recommendations provided are based on the images presented by the referring veterinarian/sonographer. No evaluation can be communicated regarding pathology that was not visible in the image/video clips provided.

INVOICE

56885

Thank you for this referral. If the clinical or image interpretation does not parallel your findings or if I can be of any further assistance please contact me.

Sebastian Schaub, Sebastian Schaub, DVM, Dr. med. vet. DipECVDI
sebast.schaub@gmail.com

DATE

2-22-23