



PATIENT

Wicket Bone

PRESENTING CLINICAL SIGNS

Toe touching lameness right hind, Laxity with cranial drawer right stifle, meniscal click heard, decreased hind limb musculing

SPECIES

Canine

RADIOGRAPHIC STUDY OF THE PELVIS

A ventrodorsal projection of the thorax is provided for review.

BREED

Australian Shepherd

RADIOGRAPHIC FINDINGS

Both femoral heads are misshapen due to osteophyte new bone formation. The joint space of the coxofemoral joints is incongruent. The acetabular groove bilaterally is shallow.

RADIOGRAPHIC DIAGNOSIS

- Degenerative osteoarthritis coxofemoral joints bilaterally

SEX

MN

INTERPRETATION OF THE FINDINGS & FURTHER RECOMMENDATIONS

The radiographic study of the pelvis presents evidence of moderate hip dysplasia and secondary degenerative osteoarthritis of the coxofemoral joints. The clinical relevance for the acute presenting clinical signs is questionable and the findings of the right stifle joint are likely the underlying source for the right hind limb lameness.

AGE

13 Years

INTERPRETED BY

Sebastian Schaub, DVM
Dr. med. vet. DipECVDI

HOSPITAL NAME

Gentle Doctor Animal
Hospital

REFERRING VET

Dr. Thorson

INVOICE

56793

DATE

2-16-23



PATIENT

Wicket Bone

SPECIES

Canine

BREED

Australian Shepherd

SEX

MN

AGE

13 Years

INTERPRETED BY

Sebastian Schaub, DVM
Dr. med. vet. DipECVDI

HOSPITAL NAME

Gentle Doctor Animal
Hospital

REFERRING VET

Dr. Thorson

INVOICE

56793

DATE

2-16-23



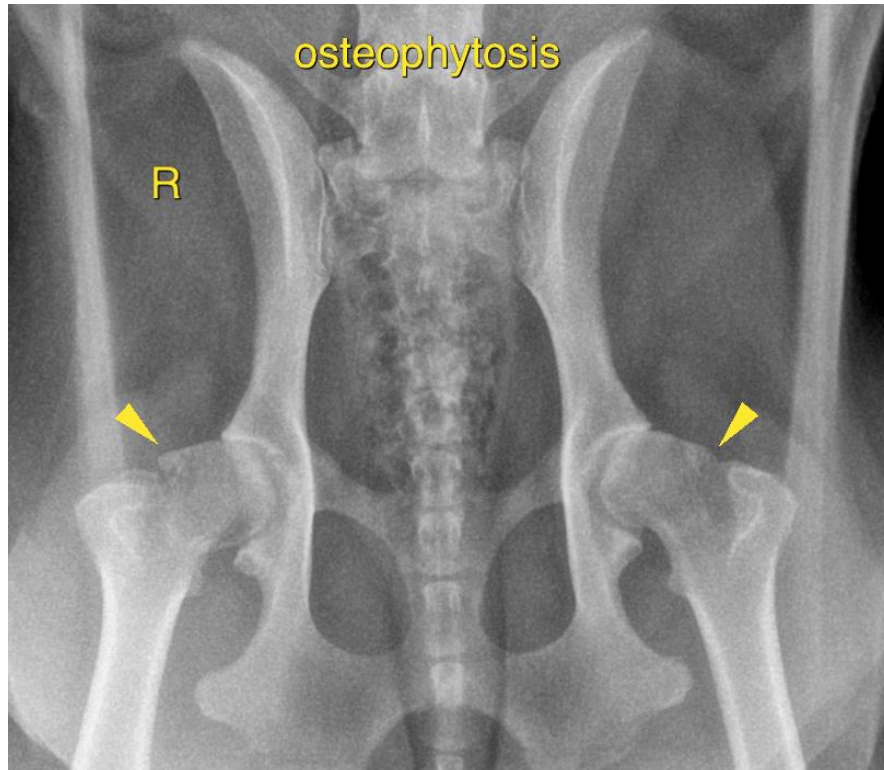

The information and recommendations provided are based on the images presented by the referring veterinarian/sonographer. No evaluation can be communicated regarding pathology that was not visible in the image/video clips provided.

Thank you for this referral. If the clinical or image interpretation does not parallel your findings or if I can be of any further assistance please contact me.

Sebastian Schaub, Sebastian Schaub, DVM, Dr. med. vet. DipECVDI
sebast.schaub@gmail.com