



PATIENT PRESENTING CLINICAL SIGNS

Mabon Fuhrman Chronic sneezing and nasal discharge for a duration of about 4 months. Has seen improvement while on antibiotics but returns after course of antibiotics is complete. Obvious periodontal disease present with a missing 104. Unknown dental history. Hyperthyroidism that is currently being managed with Felimazole.

SPECIES

Feline

Abnormal PE/Chem/CBC/UA Results: CBC: decreased HCT: 24.9%, otherwise WNL Chem 10: WNL

COMPUTED TOMOGRAPHY OF THE SKULL

BREED

Siamese

A high resolution pre- and post-contrast CT study of the skull is provided for review.

COMPUTED TOMOGRAPHIC FINDINGS

SEX

FS

The tooth elements 104, 106, 206, 301, 304, 307, 401 are absent. A remaining root of triadan 104 is seen in the alveolar crest, presenting advanced resorptive lesions. Triadan 404 presents advanced resorptive lesions of the root.

In the nasal cavity a moderate amount of fluid attenuating material is attached to the conchal & turbinate structures. The right frontal sinus is obliterated by fluid attenuating material.

AGE

15 Years, 4 Months

Both temporomandibular joints present congruent joint spaces with even subchondral bone surfaces and are considered within normal limits.

INTERPRETED BY

Sebastian Schaub, DVM
Dr. med. vet. DipECVDI

The left tympanic bulla contains a small amount of fluid attenuating material; the osseous lining of the left tympanic bulla is mildly thickened and smooth. The external ear canals are within normal limits.

The brain presents no deviation from normal anatomy and symmetry. The brain parenchyma is homogeneous and within normal limits for attenuation and distribution of contrast enhancement. The ventricular system is non-dilated and symmetric.

HOSPITAL NAME

Casselton Vet Service

The medial retropharyngeal lymph nodes are prominent.

The left thyroid gland is moderately enlarged, measuring 7 x 5 mm in cross-section.

COMPUTED TOMOGRAPHIC DIAGNOSIS

REFERRING VET

Wendy Thill

- Mild destructive rhinitis and sinusitis right frontal sinus
- Lymphadenopathy medial retropharyngeal lymph nodes
- Enlarged left thyroid gland – fitting the history of hyperthyroidism
- Remaining root triadan 104 with resorptive lesions
- Tooth root resorption 404
- Multiple absent teeth

INVOICE

56785

INTERPRETATION OF THE FINDINGS & FURTHER RECOMMENDATIONS

DATE

2-15-23

The findings are consistent with mild destructive rhinitis. The causative agent is most likely primary viral ± bacterial superinfection. Even though unlikely there is a small chance of fungal (cryptococcal) superinfection. There is no sign of nasal neoplastic disease or inflammatory polyp formation.

The prominent medial retropharyngeal lymph nodes are consistent with secondary reactive



PATIENT

Mabon Fuhrman

lymphadenitis due to the underlying chronic rhinitis.

Rhinoscopy with biopsy and samples for microbial cultures can be performed as advanced diagnostic tool.

SPECIES

Feline

BREED

Siamese

SEX

FS

AGE

15 Years, 4 Months

INTERPRETED BY

Sebastian Schaub, DVM
Dr. med. vet. DipECVDI

HOSPITAL NAME

Casselton Vet Service

REFERRING VET

Wendy Thill

INVOICE

56785

DATE

2-15-23





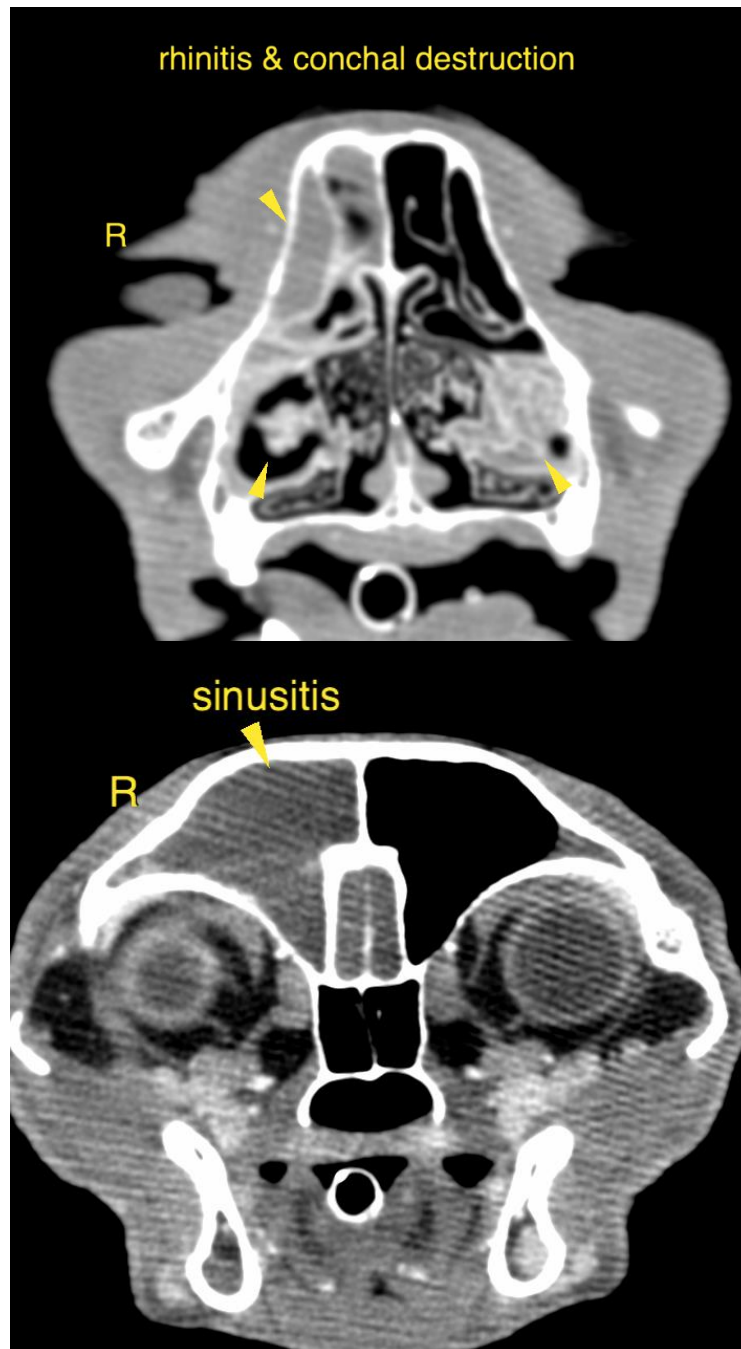

PATIENT

Mabon Fuhrman

SPECIES

Feline

The information and recommendations provided are based on the images presented by the referring veterinarian/sonographer. No evaluation can be communicated regarding pathology that was not visible in the image/video clips provided.

BREED

Siamese

Thank you for this referral. If the clinical or image interpretation does not parallel your findings or if I can be of any further assistance please contact me.

Sebastian Schaub, Sebastian Schaub, DVM, Dr. med. vet. DipECVDI
sebast.schaub@gmail.com

SEX

FS

AGE

15 Years, 4 Months

INTERPRETED BY

Sebastian Schaub, DVM
Dr. med. vet. DipECVDI

HOSPITAL NAME

Casselton Vet Service

REFERRING VET

Wendy Thill

INVOICE

56785

DATE

2-15-23