



PATIENT

Ziggy Engel

PRESENTING CLINICAL SIGNS

History of seizure activity. P jumped off of the couch and appeared to hurt his back, per O. They note that P appears to be uncomfortable when walking ("walks gingerly").
 Abnormal PE/Chem/CBC/UA Results: Stiffened gait of the hindlimbs Panniculus reflex and flinching on palpation of the thoracic/T-L junction No apparent loss of proprioception Pain reflex intact

SPECIES

Canine

RADIOGRAPHIC STUDY OF THE THORACIC SPINE

BREED

Chihuahua

Radiographs of the thoracic spine in two orthogonal imaging planes are provided for review.

RADIOGRAPHIC FINDINGS

The intervertebral disc space T11/T12 is mildly narrowed.

SEX

MN

The remainder of the osseous and surrounding soft tissue structures of the thoracic spine are within normal limit.

RADIOGRAPHIC DIAGNOSIS

AGE

16

- Normal thoracic spine

INTERPRETATION OF THE FINDINGS & FURTHER RECOMMENDATIONS

The mild narrowing of the intervertebral disc space T11/T12 is suggestive for discopathy ± compressive myelopathy. Consider empirical management by the means of rest and pain-management. If clinical signs are refractory to therapy/deteriorate or neurological deficits develop, cross-sectional imaging of the spine appears beneficial.

INTERPRETED BY

Sebastian Schaub, DVM
 Dr. med. vet. DipECVDI

HOSPITAL NAME

Boca Park Animal Hospital

REFERRING VET

Tifanie Silver

INVOICE

49337

DATE

12-31-21

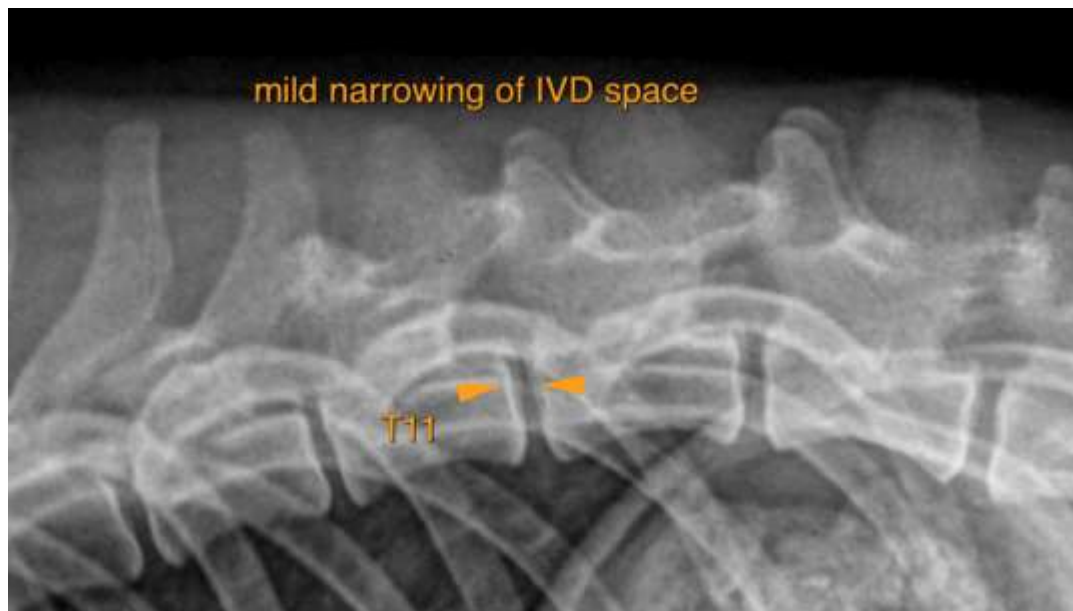



PATIENT

Ziggy Engel

SPECIES

Canine

BREED

Chihuahua

The information and recommendations provided are based on the images presented by the referring veterinarian. No evaluation can be communicated regarding pathology that was not visible in the image/video clips provided.

Thank you for this referral. If the clinical or image interpretation does not parallel your findings or if I can be of any further assistance please contact me.

SEX

Sebastian Schaub, Sebastian Schaub, DVM, Dr. med. vet. DipECVDI
sebast.schaub@gmail.com

MN

AGE

16

INTERPRETED BY

Sebastian Schaub, DVM
Dr. med. vet. DipECVDI

HOSPITAL NAME

Boca Park Animal
Hospital

REFERRING VET

Tifanie Silver

INVOICE

49337

DATE

12-31-21