



PATIENT

Dexter Petzar

PRESENTING CLINICAL SIGNS

4 weeks ago fractured growth plate left front

SPECIES

Canine

RADIOGRAPHIC STUDY OF THE ELBOW JOINTS

Radiographs of the left elbow joint in two imaging planes.

BREED

Coonhound

RADIOGRAPHIC FINDINGS

The growth plates of the picture parts of the left front limb are age related open and present the expected architecture.

The periarticular bones of the left elbow joint present smooth osseous margins, the contour of the medial coronoid process of the left elbow joint is well-defined and has a homogenous density. The left elbow joint appears to be congruent. The surrounding soft tissue structures are within normal limits.

SEX

MN

RADIOGRAPHIC DIAGNOSIS

- Normal left elbow joint

AGE

6 Months

INTERPRETATION OF THE FINDINGS & FURTHER RECOMMENDATIONS

The radiographic study of the left elbow joint presents without evidence of asymmetric growth due to history of trauma to growth plate. Recommend follow up radiographs if signs for angular limb deformity or lameness develop.

INTERPRETED BY

Sebastian Schaub, DVM
Dr. med. vet. DipECVDI

HOSPITAL NAME

Animal Surgical
Center

REFERRING VET

Syosset Animal
Hospital

INVOICE

55885

DATE

12-29-22



PATIENT

Dexter Petzar

SPECIES

Canine

BREED

Coonhound

SEX

MN

AGE

6 Months

INTERPRETED BY

Sebastian Schaub, DVM
Dr. med. vet. DipECVDI

HOSPITAL NAME

Animal Surgical
Center

REFERRING VET

Syosset Animal
Hospital

INVOICE

55885

DATE

12-29-22



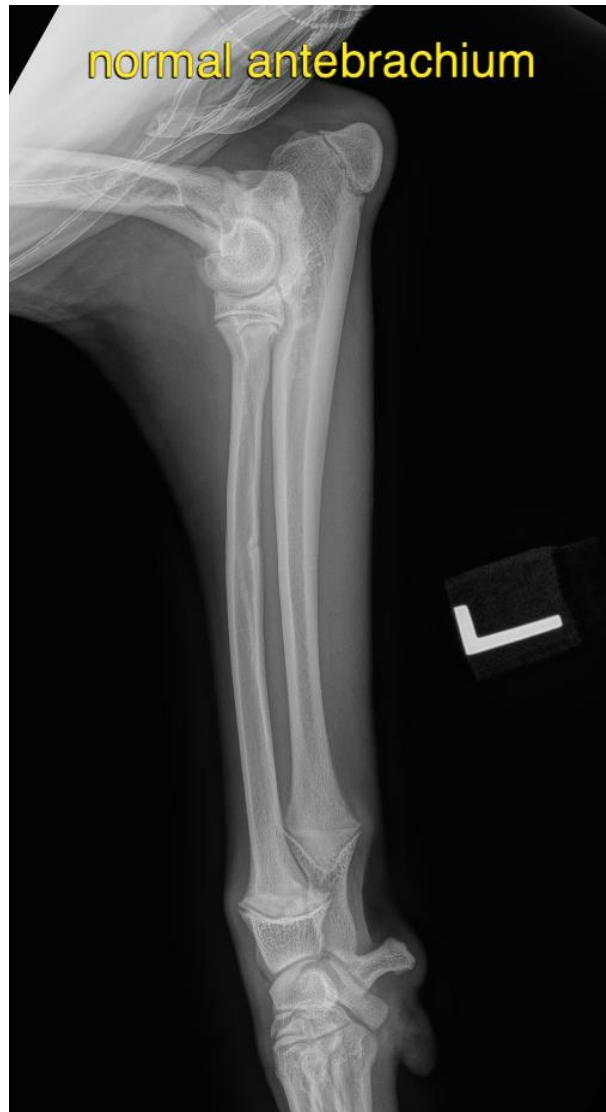

The information and recommendations provided are based on the images presented by the referring veterinarian/sonographer. No evaluation can be communicated regarding pathology that was not visible in the image/video clips provided.

Thank you for this referral. If the clinical or image interpretation does not parallel your findings or if I can be of any further assistance please contact me.

Sebastian Schaub, Sebastian Schaub, DVM, Dr. med. vet. DipECVDI
sebast.schaub@gmail.com