



PATIENT PRESENTING CLINICAL SIGNS

Bobo Conlin Large abdominal mass. ct for surgical planning.

COMPUTED TOMOGRAPHY OF THE THORAX AND ABDOMEN

SPECIES A high resolution pre- and post-contrast CT study of the abdomen and a post-contrast CT study of the thorax are provided for review.

Canine

COMPUTED TOMOGRAPHIC FINDINGS

Thorax

BREED Retriever Labrador Multifocal mild spondylosis formation is seen along the thoracic spine.

The sternal and cranial mediastinal lymph nodes are significantly enlarged, rounded and present a uniform attenuation pattern.

SEX The cardiovascular structures including the pulmonary vasculature are within normal limits.

MN The bronchial tree presents with regular branching and tapers uniformly towards the periphery as expected, the bronchial walls are thin and smooth. The bronchus-to-artery ratio is within normal limits.

AGE The left lung lobes present a moderately decreased volume and the lung parenchyma presents multiple zones of dystelectasis. The heart is shifted to the left due to the decreased volume of the left lung lobes.

6 Years Small incidental gas pockets are seen within the esophageal lumen, there is no evidence of abnormal dilation.

INTERPRETED BY Abdomen

Sebastian Schaub, DVM
Dr. med. vet. DipECVDI

Most accentuated in the cranial abdomen, significant image noise is appreciated.

The serosal fat presents mild soft tissue striation, and a small amount of fluid attenuating material is appreciated.

HOSPITAL NAME

Mobile Pet Imaging
CFL

Caudal to the stomach and medially to the spleen, an irregular marginated, soft tissue mass is seen, measuring 18.1 x 9.8 x 15.3 cm in size. The mass is confluent with the left lobe of the pancreas. The small intestinal loops are deviated caudally by the mass effect.

In the region of the pancreaticoduodenal lymph node, a

REFERRING VET

Xavier Meaux

Both kidneys present within normal limits for size, shape and organ architecture. After contrast administration a bilaterally symmetric and uniform nephro- and pyelogram is noted.

The adrenal glands are within normal limits for size, shape and organ architecture.

INVOICE

55778

Both liver and spleen present with normal shape, even surface, uniformly attenuating parenchyma and homogeneous contrast enhancement, unremarkable.

The bony and surrounding soft tissue structures reveal no abnormalities.

COMPUTED TOMOGRAPHIC DIAGNOSIS

DATE

12-22-22

- Ill-defined cranial abdominal mass
- Suspect lymphadenopathy pancreaticoduodenal lymph node
- Lymphadenopathy sternal and cranial mediastinal lymph nodes



- PATIENT**
- Mild peritoneal effusion
 - Spondylosis deformans
- Bobo Conlin
- Dystelectasis left lung lobes
 - No evidence of pulmonary metastatic disease

SPECIES INTERPRETATION OF THE FINDINGS & FURTHER RECOMMENDATIONS

Canine

The origin of the left sided cranial abdominal mass cannot be clearly defined, however due to the position between the stomach, transverse colon and the medial aspect of the spleen a mass originating from the pancreas is most likely – such as pancreatic adenocarcinoma. Other potentials can include round cell tumor, hemangiosarcoma or inflammatory non-neoplastic origin with large granuloma or parasitic lesion (e.g. Echinococcosis).

BREED

Retriever Labrador

The enlarged lymph nodes are increasing the odds for neoplastic origin with metastatic spread to the tributary lymph nodes.

SEX

MN

AGE

6 Years

INTERPRETED BY

Sebastian Schaub, DVM
Dr. med. vet. DipECVDI

HOSPITAL NAME

Mobile Pet Imaging
CFL

REFERRING VET

Xavier Meaux

INVOICE

55778

DATE

12-22-22





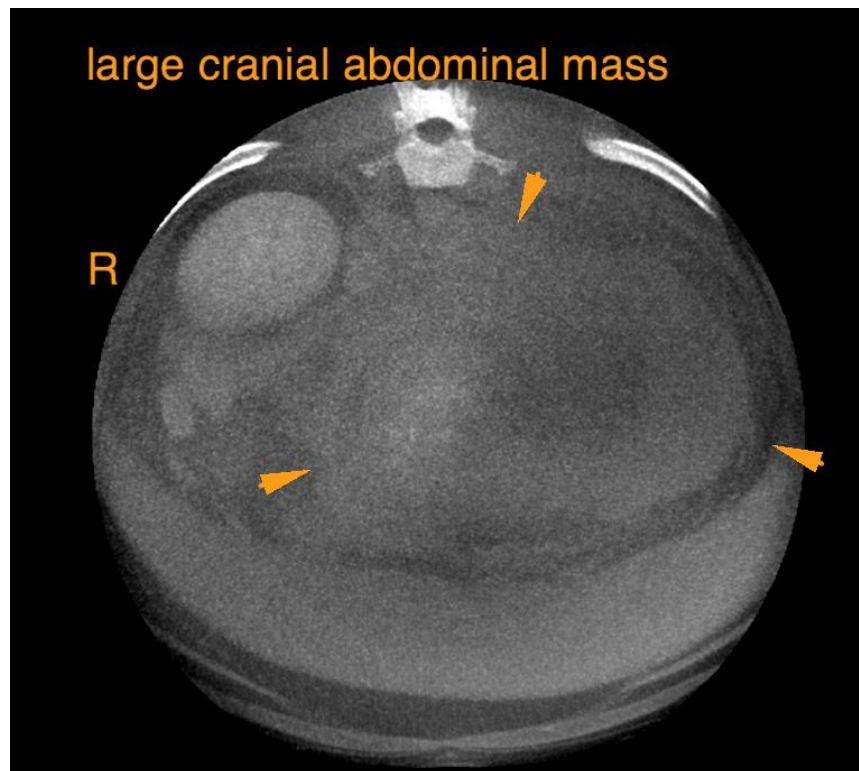

PATIENT

Bobo Conlin

SPECIES

Canine

BREED

Retriever Labrador

SEX

MN

AGE

6 Years

INTERPRETED BY

Sebastian Schaub, DVM
Dr. med. vet. DipECVDI

HOSPITAL NAME

Mobile Pet Imaging
CFL

REFERRING VET

Xavier Meaux

INVOICE

55778

DATE

12-22-22



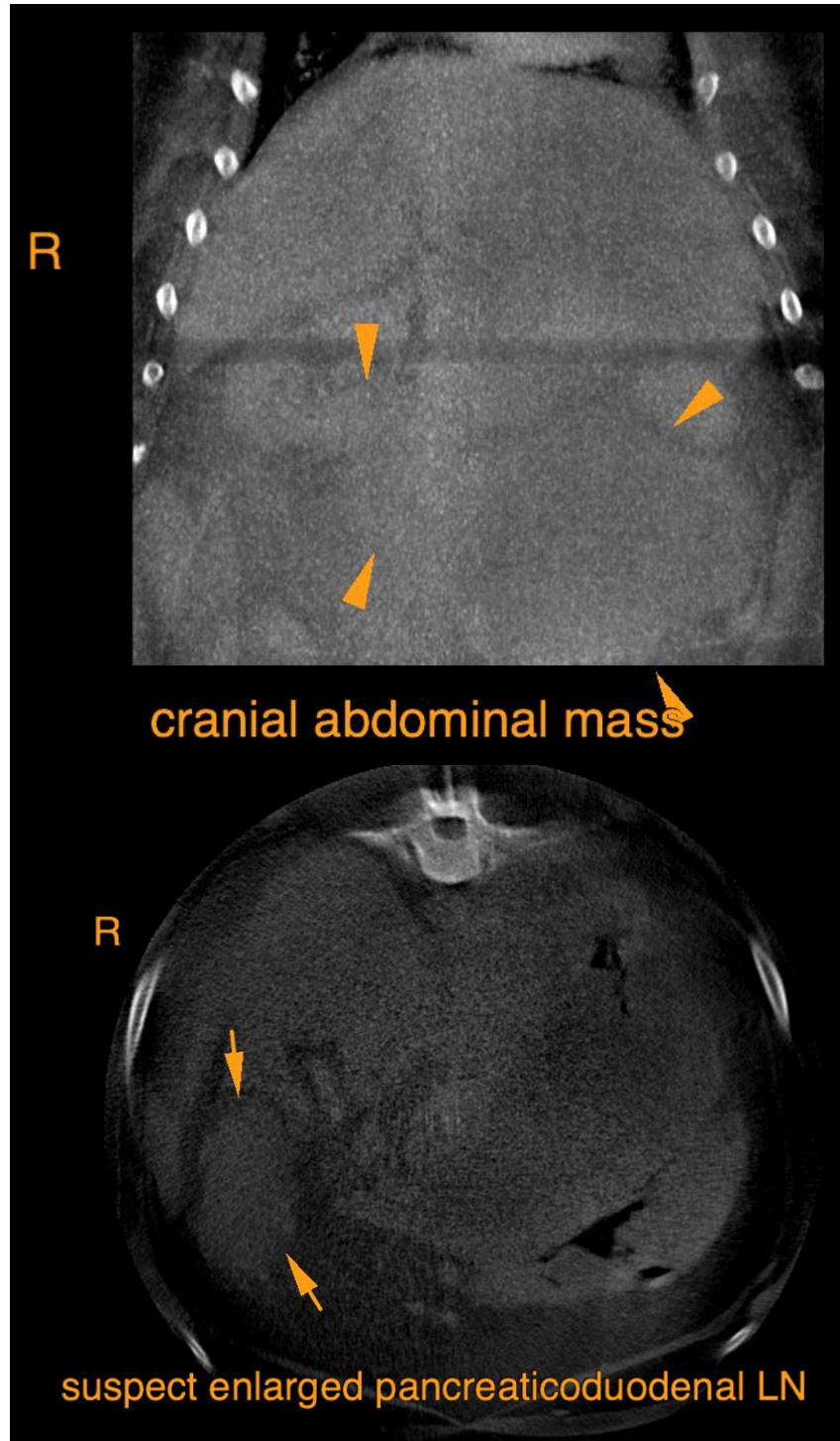

cranial abdominal mass

suspect enlarged pancreaticoduodenal LN



PATIENT

Bobo Conlin

SPECIES

Canine

BREED

Retriever Labrador

SEX

MN

AGE

6 Years

INTERPRETED BY

Sebastian Schaub, DVM
Dr. med. vet. DipECVDI

HOSPITAL NAME

Mobile Pet Imaging
CFL

REFERRING VET

Xavier Meaux

INVOICE

55778

DATE

12-22-22



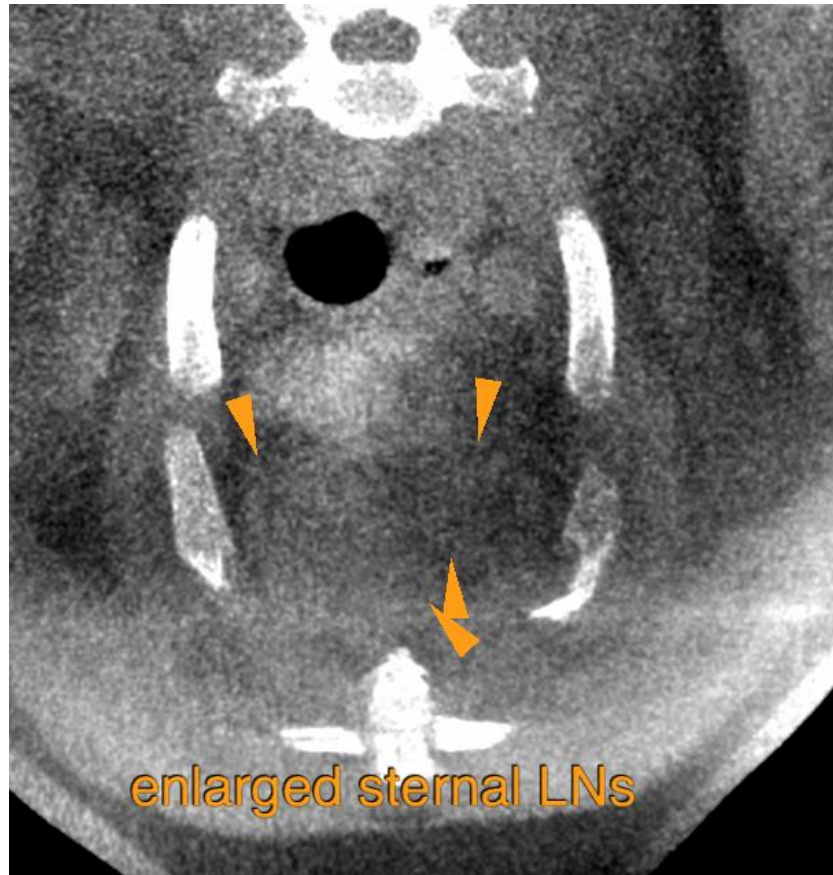

The information and recommendations provided are based on the images presented by the referring veterinarian/sonographer. No evaluation can be communicated regarding pathology that was not visible in the image/video clips provided.

Thank you for this referral. If the clinical or image interpretation does not parallel your findings or if I can be of any further assistance please contact me.

Sebastian Schaub, Sebastian Schaub, DVM, Dr. med. vet. DipECVDI
sebast.schaub@gmail.com