



PATIENT

Zeke Blomefield

SPECIES

Feline

BREED

DSH

SEX

MN

AGE

4Y

WEIGHT

17.5

INTERPRETED BY

Sebastian Schaub, DVM
Dr. med. vet.
DipECVDI

IMAGING PERFORMED BY

Robert

HOSPITAL NAME

Aloha Pet & Bird
Hospital

REFERRING VET

Dr. Pepen

INVOICE

73077

DATE

12-21-25

PRESENTING CLINICAL SIGNS

Laryngeal mass, rule out inflammatory, neoplastic, infectious

COMPUTED TOMOGRAPHY OF THE SKULL & NECK

A high resolution pre- and post-contrast CT study of the skull and neck are provided for review.

COMPUTED TOMOGRAPHIC FINDINGS

Triadan 201 is absent.

The nasal cavity presents the expected aerated spaces between thin & even conchae and turbinates with smooth mucosal lining.

Both temporomandibular joints present congruent joint spaces with even subchondral bone surfaces and are considered within normal limits.

Both tympanic bullae are aerated, the mucosal lining is not seen, the bony wall is smooth and thin. The left ear canal, contains a small amount of non-contrast enhancing material.

The brain presents no deviation from normal anatomy and symmetry. The brain parenchyma is homogeneous and within normal limits for attenuation and distribution of contrast enhancement. The ventricular system is non-dilated and symmetric.

The submandibular and medial retropharyngeal lymph nodes are small and elongated with a normal short-to-long-axis-ratio is < 0.5, the attenuation and contrast enhancement pattern is uniform.

The laryngeal mucosal lining is generalized prominent.

An endotracheal tube is appreciated in the cranial cervical tracheal segment. In the caudal cervical tracheal segment and in the intrathoracic tracheal segment, foamy soft tissue material is appreciated on the ventral tracheal wall.

COMPUTED TOMOGRAPHIC DIAGNOSIS

- Laryngeal mucosal swelling
- Exudate in trachea
- Suspect cerumen in left ear canal
- Absent triadan 201

INTERPRETATION OF THE FINDINGS & FURTHER RECOMMENDATIONS

Unfortunately, the clinically described laryngeal mass cannot be clearly delineated and may be effaced by the endotracheal tube. The generalized mucosal laryngeal swelling is not specific and inflammation (e.g. eosinophilic granuloma, viral) or neoplastic origin (e.g. lymphoma) are consideration. Further workup warrants cyto brush/biopsy of the of the larynx.

The material in the tracheal is considered as exudate, I do not see signs for a tracheal mass.



PATIENT

Zeke Blomefield

SPECIES

Feline

BREED

DSH

SEX

MN

AGE

4Y

WEIGHT

17.5

INTERPRETED BY

Sebastian Schaub, DVM
Dr. med. vet.
DipECVDI

IMAGING PERFORMED BY

Robert

HOSPITAL NAME

Aloha Pet & Bird
Hospital

REFERRING VET

Dr. Pepen

INVOICE

73077

DATE

12-21-25



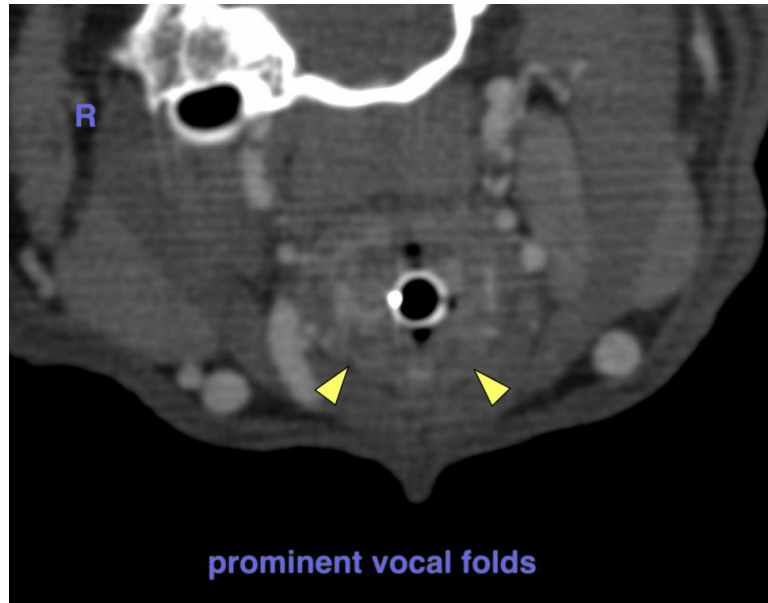

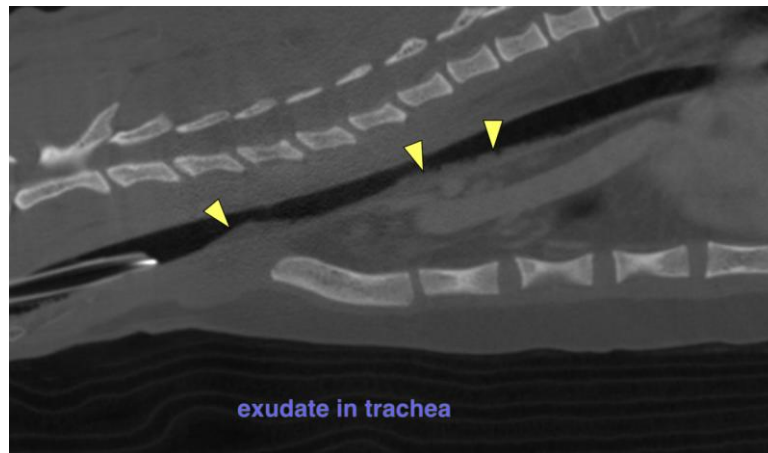

The information and recommendations provided are based on the images presented by the referring veterinarian/sonographer. No evaluation can be communicated regarding pathology that was not visible in the image/video clips provided.

Thank you for this referral. If the clinical or image interpretation does not parallel your findings or if I can be of any further assistance please contact me.

Sebastian Schaub, Sebastian Schaub, DVM, Dr. med. vet. DipECVDI
info@sonopath.com