



PATIENT

Snuggums Tennant

PRESENTING CLINICAL SIGNS

Presented for AWE. Owner reports 6 month history of labored breathing while eating, no coughing or other resp signs noted. On PE, diffuse inspiratory wheezes noted, resp rate 20. No obvious polyp on otoscopic exam, no obvious mass or polyp on oral exam (really disliked oral exam, so hard to get a great look awake)

SPECIES

Feline

Abnormal PE/Chem/CBC/UA Results: Diffuse inspiratory wheezes, 1 kg weight loss since April. BW in April consistent with stage II CKD, recent BW results pending through ANTECH

BREED

Norwegian Forest Cat

RADIOGRAPHIC STUDY OF THE THORAX

Radiographs of the thorax in three imaging planes are provided for review.

SEX

SF

RADIOGRAPHIC FINDINGS

Multifocal mild spondylosis formation is seen along the thoracic spine. Both elbow joints present with well-defined, roundish periarticular mineralized bodies.

The extrathoracic soft tissues present homogeneous without abnormalities.

The heart is of normal size and shape, there is no evidence of cardiac chamber or vascular enlargement. The pulmonary vasculature is within normal limits.

AGE

16

The trachea is normal in diameter and presents the anticipated course. The luminal outline of the trachea is smooth.

INTERPRETED BY

Sebastian Schaub, DVM
Dr. med. vet. DipECVDI

The bronchial tree presents with thin walls and tapers uniformly towards the periphery as expected.

The lung parenchyma presents the expected architecture and opacity; the intrapulmonary vascular branching is seen up to the third order lung vessels.

HOSPITAL NAME

Nagel & Co.
Veterinary Services

The diaphragm is well delineated with even surface and the expected mild cranial bulging of the diaphragmatic cupola.

RADIOGRAPHIC DIAGNOSIS

- Synovial osteochondromatosis elbow joints bilaterally
- Multifocal mild spondylosis formation along the thoracic spine

REFERRING VET

Jordan Steedman

INTERPRETATION OF THE FINDINGS & FURTHER RECOMMENDATIONS

The radiographic study of the thorax presents without abnormalities, explaining the described clinical signs. There is no sign for overt bronchial disease or signs of air trapping. Rule out upper airway disease for the presenting clinical signs as well.

INVOICE

55496

DATE

12-2-22



PATIENT

Snuggums Tennant

SPECIES

Feline

BREED

Norwegian Forest Cat

SEX

SF

AGE

16

INTERPRETED BY

Sebastian Schaub, DVM
Dr. med. vet. DipECVDI

HOSPITAL NAME

Nagel & Co.
Veterinary Services

REFERRING VET

Jordan Steedman

INVOICE

55496

DATE

12-2-22



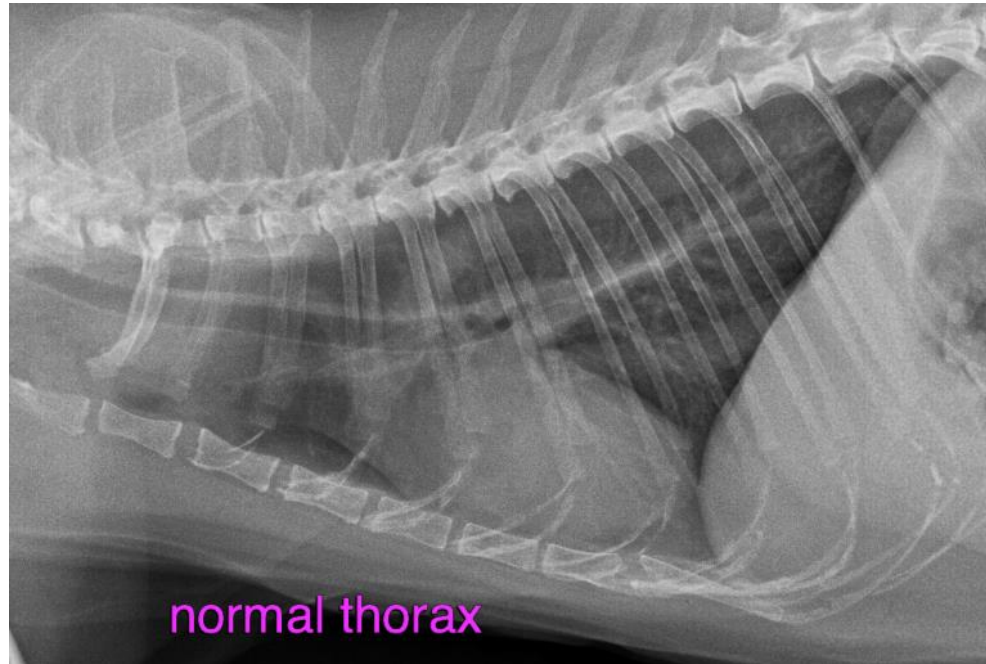

The information and recommendations provided are based on the images presented by the referring veterinarian/sonographer. No evaluation can be communicated regarding pathology that was not visible in the image/video clips provided.

Thank you for this referral. If the clinical or image interpretation does not parallel your findings or if I can be of any further assistance please contact me.

Sebastian Schaub, Sebastian Schaub, DVM, Dr. med. vet. DipECVDI
sebast.schaub@gmail.com