



PATIENT

Tucker La Rose

PRESENTING CLINICAL SIGNS

Intermittent lameness left hind, Crying

SPECIES

Canine

RADIOGRAPHIC STUDY OF THE PELVIS

A ventrodorsal extended view of the pelvis is provided for review.

BREED

German Shepherd mix

RADIOGRAPHIC FINDINGS

The osseous structures of the pelvis present without abnormalities. Both coxofemoral joints present smooth osseous margins. Mild incongruity of the coxofemoral joint space is seen, the joint space is mildly widened in the medial aspect. The center of the femoral heads is medial to the dorsal acetabular rim.

SEX

Male Neutered

RADIOGRAPHIC DIAGNOSIS

- Mild incongruity coxofemoral joints bilaterally.

AGE

2 Years

INTERPRETATION OF THE FINDINGS & FURTHER RECOMMENDATIONS

The radiographic study of the pelvis presents no abnormality, explaining the described clinical signs. The mild incongruity of the coxofemoral joint space bilaterally is considered clinically not relevant. Rule out pathology originating from the lumbosacral junction or distal aspects of the hind limbs as well.

INTERPRETED BY

Sebastian Schaub, DVM
Dr. med. vet. DipECVDI

HOSPITAL NAME

New Bridge
Veterinary Practice

REFERRING VET

Dr. Abina Glennon

INVOICE

49037

DATE

12-14-21





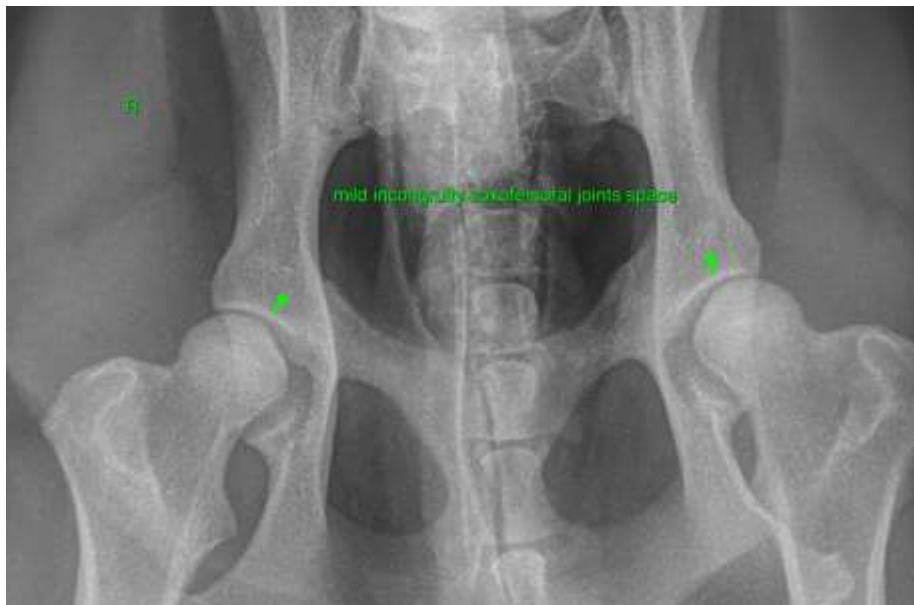

PATIENT

Tucker La Rose

SPECIES

Canine

The information and recommendations provided are based on the images presented by the referring veterinarian. No evaluation can be communicated regarding pathology that was not visible in the image/video clips provided.

BREED

German Shepherd mix

Thank you for this referral. If the clinical or image interpretation does not parallel your findings or if I can be of any further assistance please contact me.

Sebastian Schaub, Sebastian Schaub, DVM, Dr. med. vet. DipECVDI
sebast.schaub@gmail.com

SEX

Male Neutered

AGE

2 Years

INTERPRETED BY

Sebastian Schaub, DVM
Dr. med. vet. DipECVDI

HOSPITAL NAME

New Bridge
Veterinary Practice

REFERRING VET

Dr. Abina Glennon

INVOICE

49037

DATE

12-14-21