



PATIENT

Layla Garcia

PRESENTING CLINICAL SIGNS

O reports labored breathing check elbows, proximal radius
Abnormal PE/Chem/CBC/UA Results: Results pending

SPECIES

Canine

RADIOGRAPHIC STUDY OF THE THORAX & ELBOWS

A right lateral projection of the thorax is provided for review.

BREED

Maltese

RADIOGRAPHIC FINDINGS

Both elbow joints are superimposed on each other. There is moderate osteophyte new bone formation at the cranial aspect of one elbow joint.

SEX

Female / sp

The extrathoracic soft tissues present homogeneous without abnormalities. Two transponders are seen in the subcutaneous tissue dorsal to the thoracic spine.

The heart is of normal size and shape, there is no evidence of cardiac chamber or vascular enlargement. The pulmonary vasculature is within normal limits.

AGE

9 Years

The trachea is normal in diameter and presents the anticipated course. The luminal outline of the trachea is smooth.

The bronchial tree presents with thin walls and tapers uniformly towards the periphery as expected.

INTERPRETED BY

Sebastian Schaub, DVM
Dr. med. vet. DipECVDI

The lung parenchyma presents the expected architecture and opacity; the intrapulmonary vascular branching is seen up to the third order lung vessels.

The diaphragm is well delineated with even surface and the expected mild cranial bulging of the diaphragmatic cupola.

HOSPITAL NAME

New Bridge
Veterinary Practice

RADIOGRAPHIC DIAGNOSIS

- Normal thorax
- Suspect degenerative osteoarthritis of at least one elbow joint

REFERRING VET

Dr. Abina Glennon

INTERPRETATION OF THE FINDINGS & FURTHER RECOMMENDATIONS

The radiographic study of the thorax presents without abnormalities.

INVOICE

49032

Evaluation of the elbow joints is very limited, as both elbow joints are superimposed on each other, but there appears to be evidence of degenerative joints disease of at least one elbow joint. Recommend radiographs centered on the elbow joints for further definition.

DATE

12-14-21



PATIENT

Layla Garcia

SPECIES

Canine

BREED

Maltese

SEX

Female / sp

AGE

9 Years

INTERPRETED BY

Sebastian Schaub, DVM
Dr. med. vet. DipECVDI

HOSPITAL NAME

New Bridge
Veterinary Practice

REFERRING VET

Dr. Abina Glennon

INVOICE

49032

DATE

12-14-21



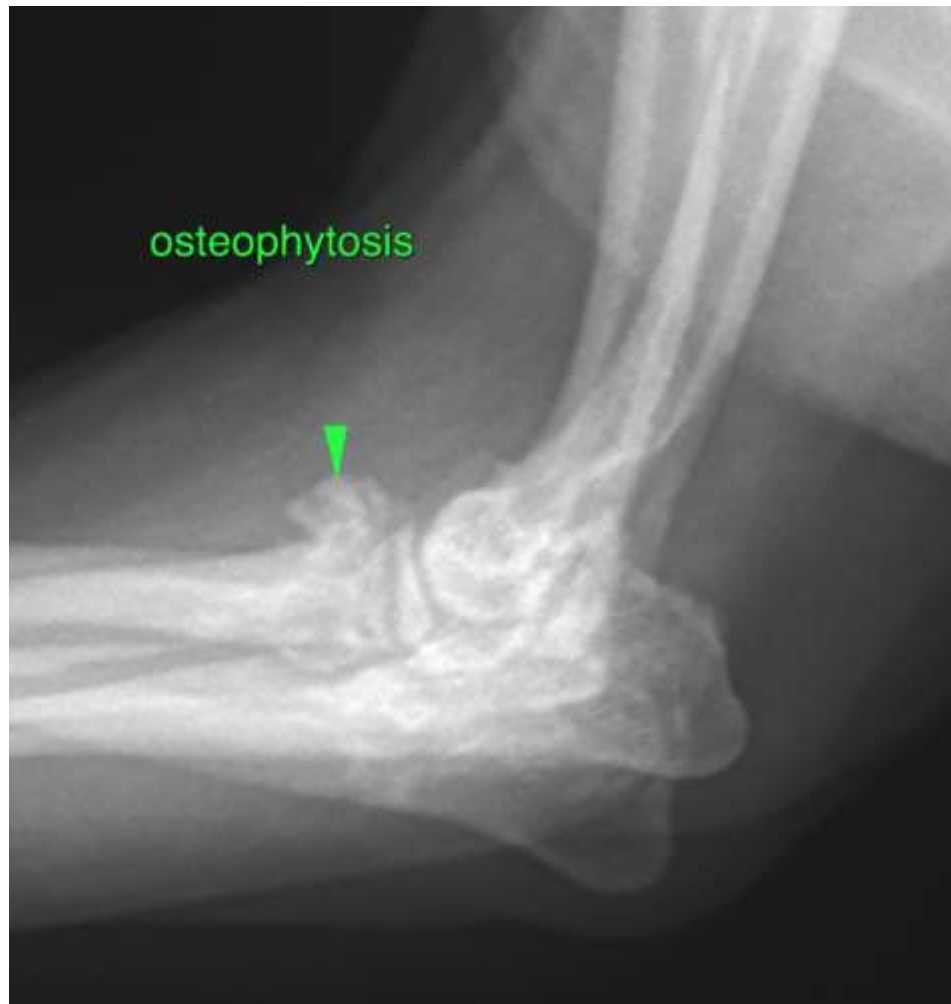

The information and recommendations provided are based on the images presented by the referring veterinarian. No evaluation can be communicated regarding pathology that was not visible in the image/video clips provided.

Thank you for this referral. If the clinical or image interpretation does not parallel your findings or if I can be of any further assistance please contact me.

Sebastian Schaub, Sebastian Schaub, DVM, Dr. med. vet. DipECVDI
sebast.schaub@gmail.com