



**PATIENT**

Sadie Wells

**PRESENTING CLINICAL SIGNS**

Metastasis screening to work up masses to be removed: Right inguinal area-grape fruit like mass/ another larger mass, more cranial on chest area- taking majority of the right lateral side of the chest

**SPECIES**

Canine

**COMPUTED TOMOGRAPHY OF THE THORAX AND ABDOMEN**

A high resolution pre- and post-contrast CT study of the abdomen and a plain CT study of the thorax are provided for review.

**BREED**

Labrador Retriever

**COMPUTED TOMOGRAPHIC FINDINGS**

Thorax

In the subcutaneous tissue along the right lateroventral thoracic wall, a well-defined, ovoid shaped, uniform fat attenuating mass, measuring 11.3 x 6.2 x 26.8 cm in size – extending caudally along the left abdominal wall up to the level of L3/L4.

**SEX**

Female Spayed

The sternal, cranial mediastinal and tracheobronchial lymph nodes are small elongated with a normal short-to-long-axis-ratio is < 0.5, the attenuation and contrast enhancement pattern is uniform and considered within normal limits.

**AGE**

10 Years, 9 Months

The cardiovascular structures including the pulmonary vasculature are within normal limits.

**INTERPRETED BY**

Sebastian Schaub, DVM  
Dr. med. vet. DipECVDI

The bronchial tree presents with regular branching and tapers uniformly towards the periphery as expected, the bronchial walls are thin and smooth. The bronchus-to-artery ratio is within normal limits.

The lung parenchyma presents the expected architecture and attenuation behavior with randomly distributed interspersed punctuate mineralization.

**HOSPITAL NAME**

Catskill Veterinary Services, PLLC

Small incidental gas pockets are seen within the esophageal lumen, there is no evidence of abnormal dilation.

Abdomen

The serosal fat presents normal attenuation behavior. There is no evidence of peritoneal effusion or peritonitis.

**REFERRING VET**

Dr. Daniella Carbone

Both kidneys present within normal limits for size, shape and organ architecture. After contrast administration a bilaterally symmetric and uniform nephro- and pyelogram is noted.

The adrenal glands are within normal limits for size, shape and organ architecture.

**INVOICE**

55068

Both liver and spleen present with normal shape, even surface, uniformly attenuating parenchyma and homogeneous contrast enhancement, unremarkable.

The pancreas is evenly contoured, the pancreatic parenchyma is homogeneous and presents uniform contrast enhancement.

**DATE**

11-8-22

The position, delineation, wall and content of the gastrointestinal tract are considered within normal limits throughout.

In the right inguinal region, two well-defined, ovoid shaped lipomas are visible, measuring 6.5 x 5.1 x 8.4 cm and 9.0 x 7.6 x 14.0 cm in size. A small subcutaneous lipoma is seen at the



**PATIENT** cranioproximal aspect of the right thigh.

Sadie Wells

**COMPUTED TOMOGRAPHIC DIAGNOSIS**

- Large subcutaneous lipomas right thoracic wall and right inguinal region/caudolateral abdominal wall
- Pulmonary osteomas

**SPECIES**

Canine

**INTERPRETATION OF THE FINDINGS & FURTHER RECOMMENDATIONS**

The clinically appreciated subcutaneous masses are consistent with well-defined lipomas. There are no signs of metastatic disease.

**BREED**

Labrador Retriever

**SEX**

Female Spayed

**AGE**

10 Years, 9 Months

**INTERPRETED BY**

Sebastian Schaub, DVM  
Dr. med. vet. DipECVDI

**HOSPITAL NAME**

Catskill Veterinary  
Services, PLLC

**REFERRING VET**

Dr. Daniella Carbone

**INVOICE**

55068

**DATE**

11-8-22





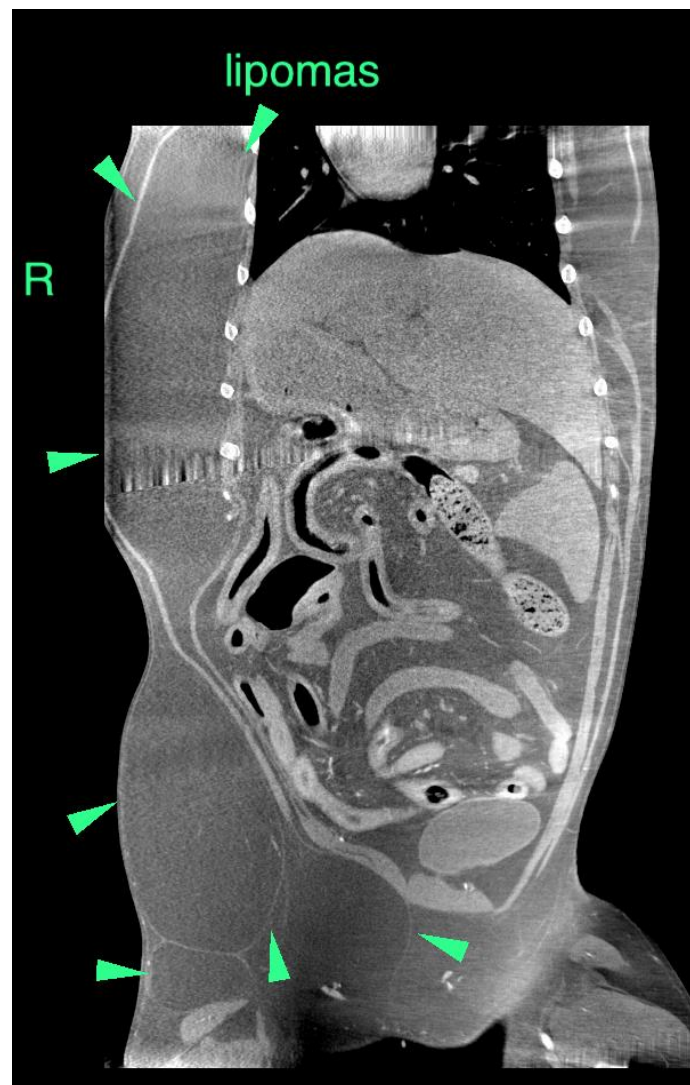

**PATIENT**

Sadie Wells

**SPECIES**

Canine

**BREED**

Labrador Retriever

**SEX**

Female Spayed

**AGE**

10 Years, 9 Months

**INTERPRETED BY**

Sebastian Schaub, DVM  
Dr. med. vet. DipECVDI

**HOSPITAL NAME**

Catskill Veterinary  
Services, PLLC

**REFERRING VET**

Dr. Daniella Carbone

**INVOICE**

55068

**DATE**

11-8-22

The information and recommendations provided are based on the images presented by the referring veterinarian/sonographer. No evaluation can be communicated regarding pathology that was not visible in the image/video clips provided.

Thank you for this referral. If the clinical or image interpretation does not parallel your findings or if I can be of any further assistance please contact me.

**Sebastian Schaub**, Sebastian Schaub, DVM, Dr. med. vet. DipECVDI  
sebast.schaub@gmail.com