

**PATIENT**

Grizzy Long

**PRESENTING CLINICAL SIGNS**

Intermittent lameness after exercise.

**SPECIES**

Canine

**RADIOGRAPHIC STUDY OF THE RIGHT ELBOW JOINT**

Radiographs of the right elbow joint in two orthogonal imaging planes are provided for review.

**BREED**

Terrier Mix

**RADIOGRAPHIC FINDINGS**

A small osseus spur is seen at the cranioproximal aspect of the radial head. The contour of the medial coronoid process cannot be delineated. A moderate sclerosis is seen at the base of the medial coronoid process. The surrounding soft tissue structures of the elbow joint present no abnormalities.

**SEX**

Male Neutered

**RADIOGRAPHIC DIAGNOSIS**

- Coronoid disease right elbow joint
- Mild degenerative osteoarthritis right elbow joint

**AGE**

6/25/2020

**INTERPRETATION OF THE FINDINGS & FURTHER RECOMMENDATIONS**

The findings are compatible with pathology of the medial coronoid process – such as FCP – and very mild degenerative changes of the right elbow joint. Complementing workup by a CT study of the elbow joints followed by arthroscopy/arthrotomy appears beneficial.

**INTERPRETED BY**

Sebastian Schaub, DVM  
Dr. med. vet. DipECVDI

**HOSPITAL NAME**

Cottage Grove  
Veterinary Clinic

**REFERRING VET**

Damewood

**INVOICE**

48681

**DATE**

11-30-21



**PATIENT**

Grizzy Long

**SPECIES**

Canine

**BREED**

Terrier Mix

**SEX**

Male Neutered

**AGE**

6/25/2020

**INTERPRETED BY**

Sebastian Schaub, DVM  
Dr. med. vet. DipECVDI

**HOSPITAL NAME**

Cottage Grove  
Veterinary Clinic

**REFERRING VET**

Damewood

**INVOICE**

48681

**DATE**

11-30-21



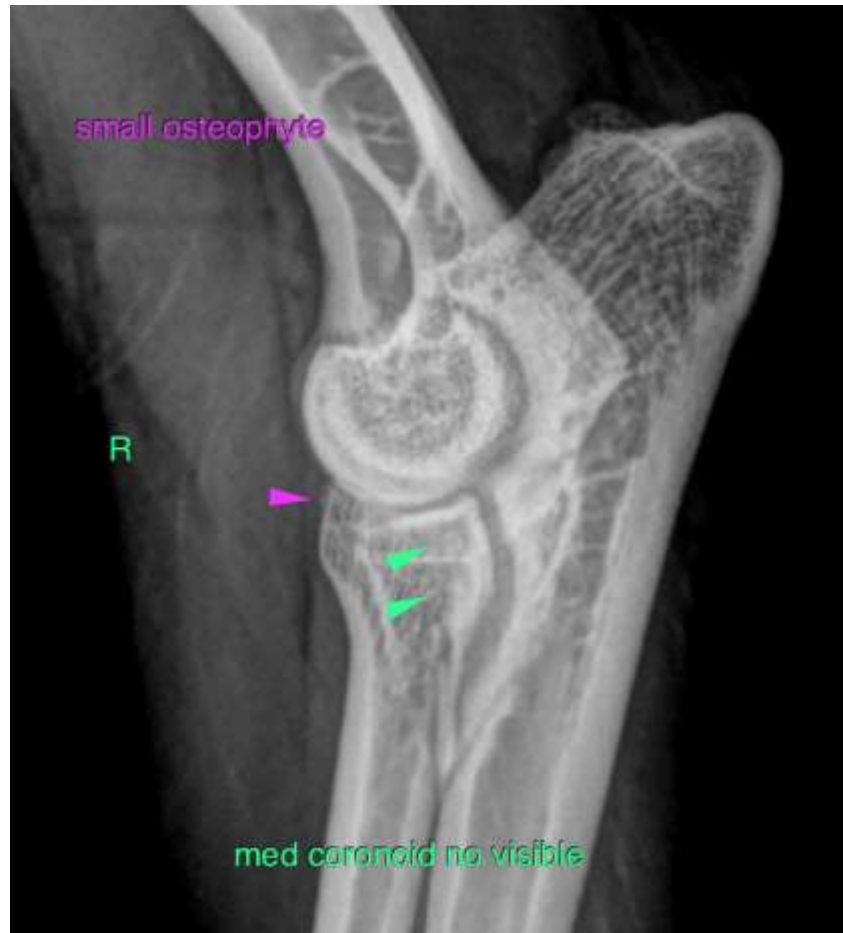

The information and recommendations provided are based on the images presented by the referring veterinarian. No evaluation can be communicated regarding pathology that was not visible in the image/video clips provided.

Thank you for this referral. If the clinical or image interpretation does not parallel your findings or if I can be of any further assistance please contact me.

**Sebastian Schaub**, Sebastian Schaub, DVM, Dr. med. vet. DipECVDI  
sebast.schaub@gmail.com