



PATIENT PRESENTING CLINICAL SIGNS

Bud Danter History: Sudden onset of limping ~10 days ago. Initially thought related to small scrape on inner right elbow. Improved with initial course of Onsior, but limping again, holding right leg up.
Abnormal PE/Chem/CBC/UA Results:

SPECIES RADIOGRAPHIC STUDY OF THE FRONT PAWS

Feline
Radiographs of the front paws in a dorsopalmar projection are provided for review.

BREED RADIOGRAPHIC FINDINGS

DSH Both shoulder joints present smooth osseous margins and the surrounding soft tissue structures are within normal limits.

SEX At the cranial aspect of both elbow joints, a small, mineralized body is appreciated. The periarticular bones of both elbow joints present smooth osseous margins. The surrounding soft tissue structures are within normal limits.
Neutered Male

AGE The distal phalanges of all digits are absent. The remainder of the osseous and surrounding soft tissue structures of the front paws are within normal limits.

15 RADIOGRAPHIC DIAGNOSIS

- INTERPRETED BY**
- Small, mineralized body cranial aspect of the elbow joints, L>R
 - History of declawing procedure
 - Normal shoulder joints

Sebastian Schaub,
DVM Dr. med. vet.
DipECVDI

INTERPRETATION OF THE FINDINGS & FURTHER RECOMMENDATIONS

HOSPITAL NAME The radiographic study of the front paws presents without abnormalities, explaining the front limb lameness. The mineralized body at the cranial aspect of the elbow joints can present the sesamoid bone of the supinator muscle or small synovial osteochondromatosis with questionable clinical relevance.
Gentle Doctor AH

REFERRING VET

Dr. Thomassen

INVOICE

17985

DATE

11/3/22



PATIENT

Bud Danter

SPECIES

Feline

BREED

DSH

SEX

Neutered Male

AGE

15

INTERPRETED BY

Sebastian Schaub,
DVM Dr. med. vet.
DipECVDI

HOSPITAL NAME

Gentle Doctor AH

REFERRING VET

Dr. Thomassen

INVOICE

17985

DATE

11/3/22



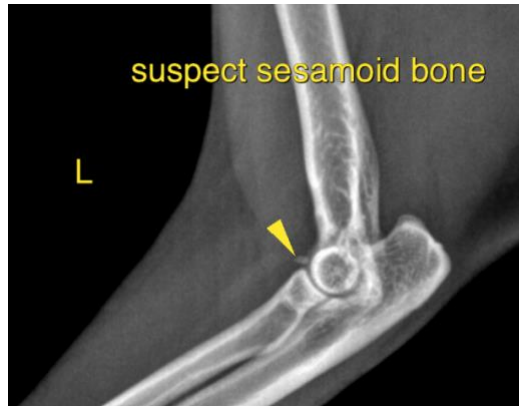

The information and recommendations provided are based on the images presented by the referring veterinarian/sonographer. No evaluation can be communicated regarding pathology that was not visible in the image/video clips provided.

Thank you for this referral. If the clinical or image interpretation does not parallel your findings or if I can be of any further assistance please contact me.

Sebastian Schaub, Sebastian Schaub, DVM, Dr. med. vet. DipECVDI
sebast.schaub@gmail.com