

**PATIENT**

Kiya Davis

PRESENTING CLINICAL SIGNS

previously submitted - images didn't go through

SPECIES

Canine

RADIOGRAPHIC STUDY OF THE LEFT CARPAL JOINT

Radiographs of the left carpal joint are provided for review.

BREED

Labrador

RADIOGRAPHIC FINDINGS

A moderate soft tissue swelling is seen level with the accessory carpal bone, most accentuated at the proximal aspect of the accessory carpal bone. The accessory carpal bone presents loss of the normal smooth proximal contour which is moderately irregular with moth eaten osteolytic lesions. Enthesophyte formation is present at the distal aspect of the palmar margin of the accessory carpal bone. Very mild periosteal new bone formation is seen at the caudal aspect of the distal ulna, level with the soft tissue swelling.

SEX

FS

The remainder of the osseous and soft tissue structures of the carpal joint are within normal limits.

AGE

9

RADIOGRAPHIC DIAGNOSIS

- Soft tissue swelling region of tendon of the left flexor carpi ulnaris muscle
- Monostotic semiaggressive osteolytic lesions left accessory carpal bone
- Mild periosteal new bone formation distal segment of left ulna
- Mild enthesophyte formation left accessory carpal bone

INTERPRETED BY

Sebastian Schaub, DVM
Dr. med. vet. DipECVDI

INTERPRETATION OF THE FINDINGS & FURTHER RECOMMENDATIONS

The swelling at the proximal aspect of the left accessory carpal bone and the osseous remodeling of the left accessory carpal bone can be a sequela to chronic tenosynovitis of the flexor carpi ulnaris muscle, bursitis of the deep bursa level with the terminal tendon of the flexor carpi ulnaris muscle or neoplasia (e.g. spindle cell tumor). An ultrasound examination would be ideal for further evaluation of the flexor carpi ulnaris tendon and check for potential filling of synovial structures. FNA sampling can be used to screen for infection and rule in/out neoplastic transformation.

HOSPITAL NAME

Torch Lake
Veterinary Clinic

REFERRING VET

Adrienne Waffle

Treatment options depend on results of advanced diagnostic tests.

INVOICE

48421

DATE

11-17-21



PATIENT

Kiya Davis

SPECIES

Canine

BREED

Labrador

SEX

FS

AGE

9

INTERPRETED BY

Sebastian Schaub, DVM
Dr. med. vet. DipECVDI



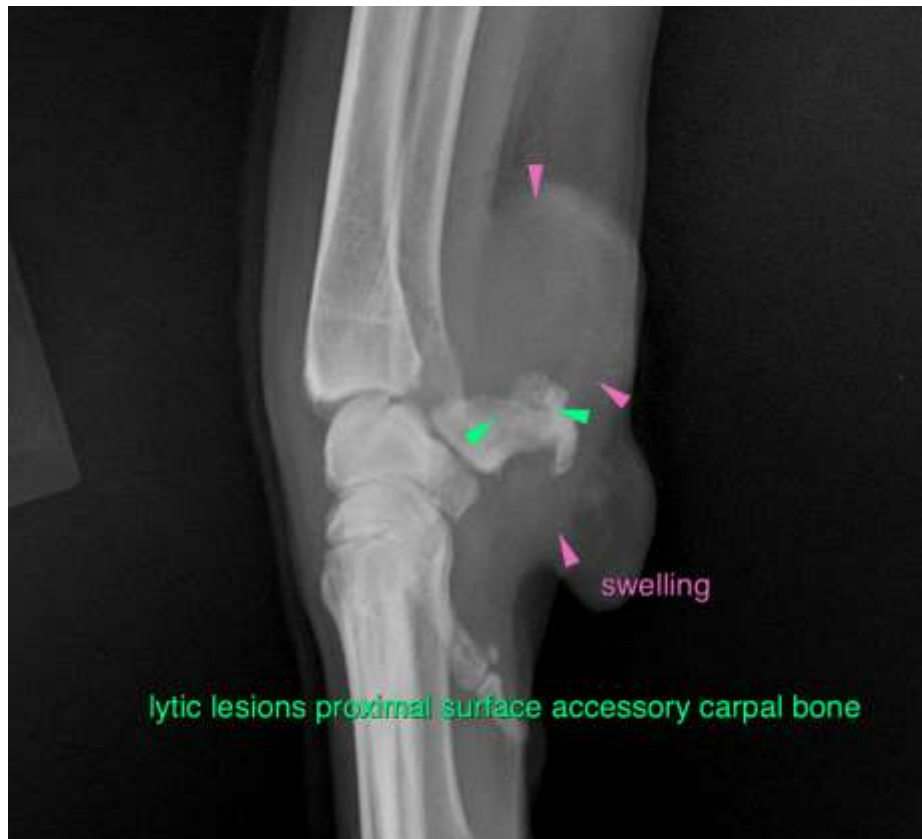

HOSPITAL NAME

Torch Lake
Veterinary Clinic

REFERRING VET

Adrienne Waffle

INVOICE

48421

DATE

11-17-21

The information and recommendations provided are based on the images presented by the referring veterinarian. No evaluation can be communicated regarding pathology that was not visible in the image/video clips provided.

Thank you for this referral. If the clinical or image interpretation does not parallel your findings or if I can be of any further assistance please contact me.

Sebastian Schaub, Sebastian Schaub, DVM, Dr. med. vet. DipECVDI
sebast.schaub@gmail.com