



## PATIENT

Emerald Hoffman

## SPECIES

Rat

## BREED

Rex

## SEX

Female

## AGE

1 Year 8 Months

## WEIGHT

394 grams

## INTERPRETED BY

Sebastian Schaub, DVM  
Dr. med. vet. DipECVDI

## IMAGING PERFORMED BY

Dalton

## HOSPITAL NAME

All Pets Medical  
Center

## REFERRING VET

Dr. J. Jill Heatley DVM

## INVOICE

12032

## DATE

11/01/25

## PRESENTING CLINICAL SIGNS

RadHx for Sonopath: Abdominal distension noted by client. No abdominal pain detected, Physical exam abnormalities limited to obesity. No free fluid on focused ultrasound. Identified Radiographic abnormalities limited to excessive gas in cecum and intestines

## RADIOGRAPHIC STUDY OF THE ABDOMEN

Radiographs of the abdomen in orthogonal image planes are provided for review.

## RADIOGRAPHIC FINDINGS

The surrounding bony structures are within normal limits.

No abnormalities of the extra-abdominal soft tissues are noted. The abdominal wall is smooth and thin.

The serosal detail is maintained throughout the peritoneal and retroperitoneal space.

The liver is appropriate in position, size and presents uniform opacity.

The stomach is in its anticipated position and presents normal content.

The intestinal loops are of even diameter and non-dilated, a small amount of gas is seen within the small intestinal loops and considered within normal limits.

## RADIOGRAPHIC DIAGNOSIS

- Normal abdomen

## INTERPRETATION OF THE FINDINGS & FURTHER RECOMMENDATIONS

The radiographic study of the abdomen reveals no abnormalities, but the obesity of the patient.



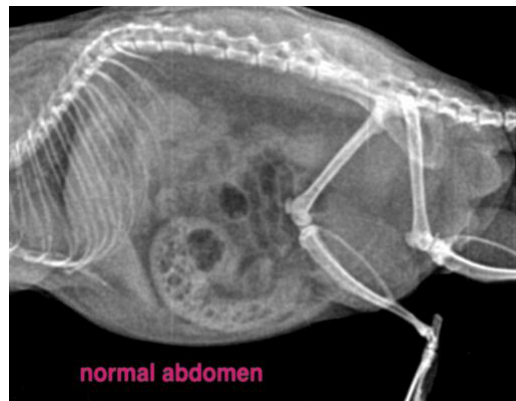

The information and recommendations provided are based on the images presented by the referring veterinarian/sonographer. No evaluation can be communicated regarding pathology that was not visible in the image/video clips provided.

Thank you for this referral. If the clinical or image interpretation does not parallel your findings or if I can be of any further assistance please contact me.

Sebastian Schaub, DVM, Dr. med. vet. DipECVDI  
[info@sonopath.com](mailto:info@sonopath.com)