



PATIENT

Jojo Cooper

PRESENTING CLINICAL SIGNS

*DVM pet Coughing, suspected tracheal collapse
Abnormal PE/Chem/CBC/UA Results: *DVM pet

SPECIES

Canine

FLUOROSCOPIC STUDY OF THE NECK & THORAX

Fluoroscopy during tidal respiration.

BREED

Toy Poodle

FLUOROSCOPY FINDINGS

The trachea presents normal mild dynamic variation of its diameter during tidal respiration. The course of the trachea is normal, and the margins are smooth. There is external dynamic tracheal compression by a collar

SEX

Female Spayed

The principal bronchi present evidence of moderate to marked dynamic dorsoventral flattening during expiration.

AGE

14 Years

- Bronchial collapse
- No evidence of tracheal collapse

INTERPRETED BY

Sebastian Schaub, DVM
Dr. med. vet. DipECVDI

FLUOROSCOPY DIAGNOSIS & THERAPEUTIC RECOMMENDATIONS

INTERPRETATION OF THE FINDINGS & FURTHER RECOMMENDATIONS

The findings are consistent with bronchial collapse, explaining the described clinical signs.

There is no evidence of tracheal collapse.

HOSPITAL NAME

Mobile Pet Imaging

REFERRING VET

Borecky

INVOICE

48059

DATE

10-27-21



PATIENT

Jojo Cooper

SPECIES

Canine

BREED

Toy Poodle

SEX

Female Spayed

AGE

14 Years

INTERPRETED BY

Sebastian Schaub, DVM
Dr. med. vet. DipECVDI

HOSPITAL NAME

Mobile Pet Imaging

REFERRING VET

Borecky

INVOICE

48059

DATE

10-27-21





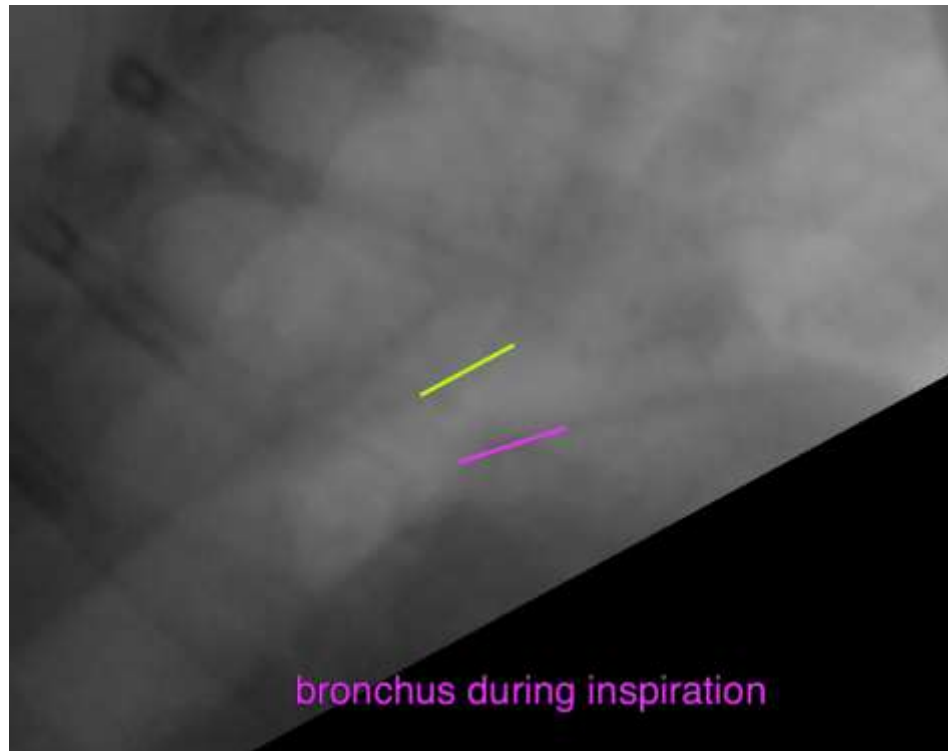

PATIENT

Jojo Cooper

SPECIES

Canine

BREED

Toy Poodle

SEX

Female Spayed

AGE

14 Years

INTERPRETED BY

Sebastian Schaub, DVM
Dr. med. vet. DipECVDI

HOSPITAL NAME

Mobile Pet Imaging

REFERRING VET

Borecky

INVOICE

48059

DATE

10-27-21

The information and recommendations provided are based on the images presented by the referring veterinarian. No evaluation can be communicated regarding pathology that was not visible in the image/video clips provided.

Thank you for this referral. If the clinical or image interpretation does not parallel your findings or if I can be of any further assistance please contact me.

Sebastian Schaub, Sebastian Schaub, DVM, Dr. med. vet. DipECVDI
sebast.schaub@gmail.com