

**PATIENT**

Romeo Ibis

PRESENTING CLINICAL SIGNS

Limping on and off for 6 month on both right and left rear leg sometimes he lift it up for few steps and then walk normal especially on left leg ox exam : unremarkable / no evidence of patellar luxation

SPECIES

Canine

Abnormal PE/Chem/CBC/UA Results: cbc,chem 4dx : wnl

RADIOGRAPHIC STUDY OF THE STIFLE JOINTS

Radiographs of the stifle joints in two imaging planes are provided for review.

BREED

Cavalier King Charles
Spaniel/Bichon Frise

RADIOGRAPHIC FINDINGS

Both stifle joints present smooth osseous margins. There is an expected volume of the intracapsular soft tissue shadow. The patella is in situ limping.

SEX

A radiolucent zone is visible at the caudoproximal aspect of the tibial tuberosity bilaterally.

SEX

MN

RADIOGRAPHIC DIAGNOSIS

- Retained cartilage core caudoproximal aspect tibial tuberosity bilaterally, incidental

AGE

2

INTERPRETATION OF THE FINDINGS & FURTHER RECOMMENDATIONS**INTERPRETED BY**

Sebastian Schaub, DVM
Dr. med. vet. DipECVDI

The radiographic study of the stifle joints presents without clinically relevant abnormal findings. No underlying cause is appreciated, explaining the described clinical signs – patellar luxation has to be ruled out by clinical examination.

HOSPITAL NAME

CJAH

REFERRING VET

Gabriel

INVOICE

47987

DATE

10-26-21



PATIENT

Romeo Ibis

SPECIES

Canine

BREED

Cavalier King Charles
Spaniel/Bichon Frise

SEX

MN

AGE

2

INTERPRETED BY

Sebastian Schaub, DVM
Dr. med. vet. DipECVDI

HOSPITAL NAME

CJAH

REFERRING VET

Gabriel

INVOICE

47987

DATE

10-26-21



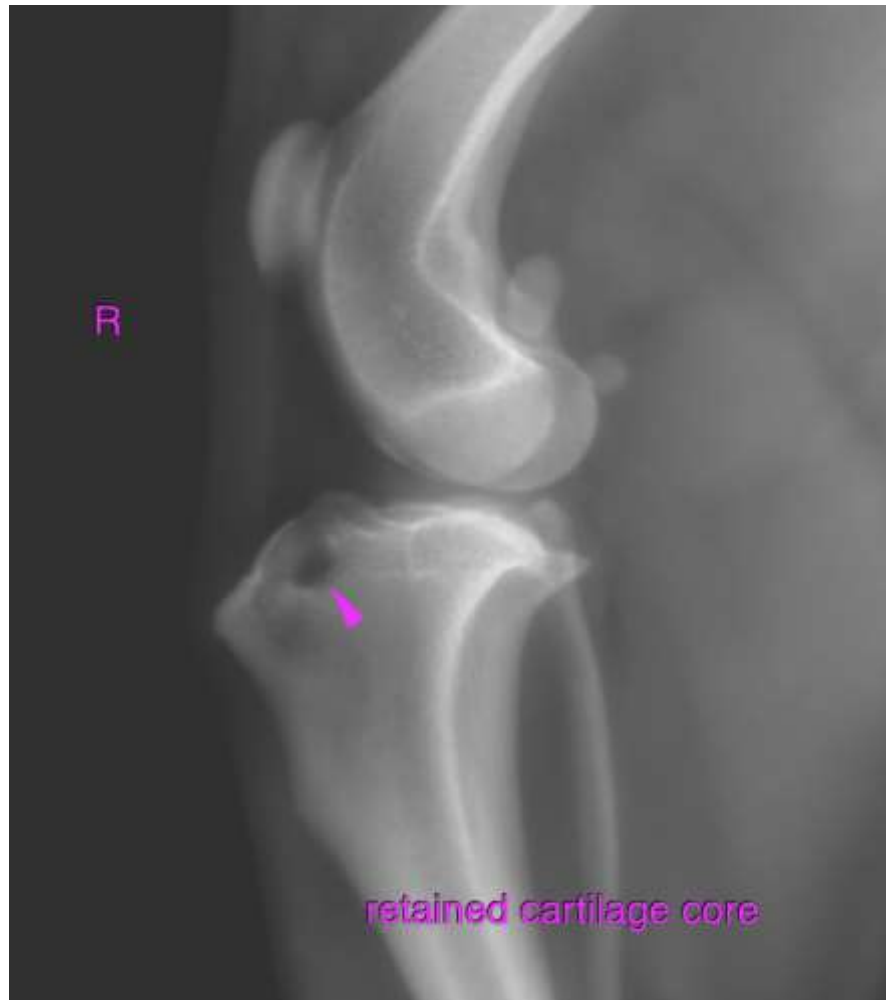

The information and recommendations provided are based on the images presented by the referring veterinarian. No evaluation can be communicated regarding pathology that was not visible in the image/video clips provided.

Thank you for this referral. If the clinical or image interpretation does not parallel your findings or if I can be of any further assistance please contact me.

Sebastian Schaub, Sebastian Schaub, DVM, Dr. med. vet. DipECVDI
sebast.schaub@gmail.com