



PATIENT PRESENTING CLINICAL SIGNS

Harvey Sherman History: Patient has Right Hind limb lameness (3/4). Stifle is ok. On palpation digit 4/5 painful, +/- tarsus.

SPECIES Abnormal PE/Chem/CBC/UA Results: Bloods pending

Canine **RADIOGRAPHIC STUDY OF THE HIND PAWS**

Radiographs of the hind paws in two imaging planes are provided for review.

BREED RADIOGRAPHIC FINDINGS

Golden Retriever

The proximal phalanx of the fourth digit presents a small enthesiophyte at the medial aspect of the proximal metaphysis. The fourth phalanx of the right hind paw presents a subjective mild soft tissue swelling.

SEX

Intact Male The remainder of the osseous and soft tissue structures of both hind paws are within normal limits.

AGE RADIOGRAPHIC DIAGNOSIS

- 11 Years
- Suspect mild soft tissue swelling fourth digit right hind paw
 - Small enthesiophyte proximal phalanx fourth digit right hind limb

INTERPRETATION OF THE FINDINGS & FURTHER RECOMMENDATIONS

INTERPRETED BY

Sebastian Schaub,
DVM Dr. med. vet.
DipECVDI

The fourth digit of the right hind limb appears mildly swollen and top differentials include trauma, inflammation or neoplasia. Check the horn of the respective digit for any small cracks/laceration. The osseous structures are within normal limits. No abnormalities of the tarsal joints can be appreciated.

HOSPITAL NAME

Four Corners VP

REFERRING VET

Gregory Roccaro

INVOICE

14011

DATE

10/25/21



PATIENT

Harvey Sherman

SPECIES

Canine

BREED

Golden Retriever

SEX

Intact Male

AGE

11 Years

INTERPRETED BY

Sebastian Schaub,
DVM Dr. med. vet.
DipECVDI

HOSPITAL NAME

Four Corners VP

REFERRING VET

Gregory Roccaro

INVOICE

14011

DATE

10/25/21



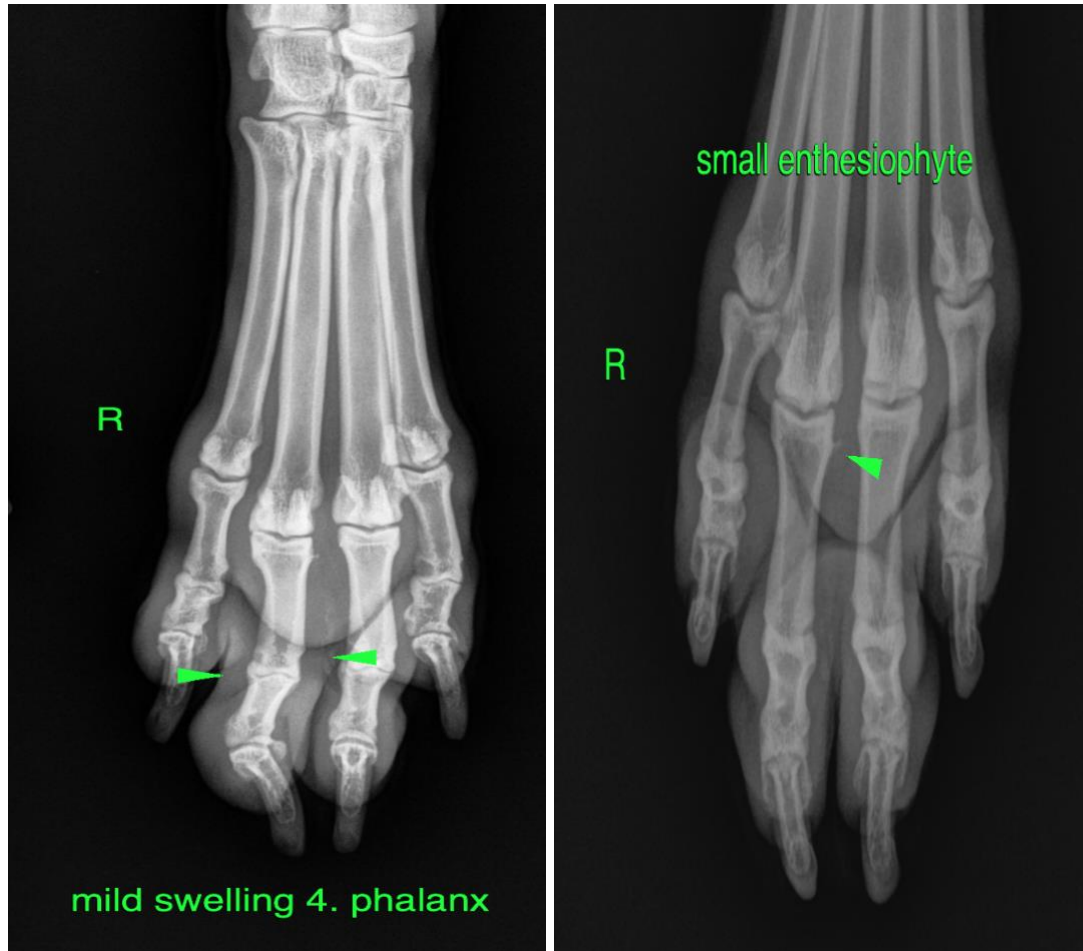

The information and recommendations provided are based on the images presented by the referring veterinarian. No evaluation can be communicated regarding pathology that was not visible in the image/video clips provided.

Thank you for this referral. If the clinical or image interpretation does not parallel your findings or if I can be of any further assistance please contact me.

Sebastian Schaub, Sebastian Schaub, DVM, Dr. med. vet. DipECVDI
sebast.schaub@gmail.com



PATIENT

Harvey Sherman

SPECIES

Canine

BREED

Golden Retriever

SEX

Intact Male

AGE

11 Years

INTERPRETED BY

Sebastian Schaub,
DVM Dr. med. vet.
DipECVDI

HOSPITAL NAME

Four Corners VP

REFERRING VET

Gregory Roccaro

INVOICE

14011

DATE

10/25/21