



PATIENT

Ludvig Kollen

PRESENTING CLINICAL SIGNS

pain / yelping when lowering head
Abnormal PE/Chem/CBC/UA Results: pain with neck extension , no CP deficits

SPECIES

Canine

RADIOGRAPHIC STUDY OF THE NECK

Radiographs of the neck in two orthogonal imaging planes are provided for review.

BREED

Boston Terrier

RADIOGRAPHIC FINDINGS

The shoulder joints are superimposed on the caudal segment of the cervical spine.

The intervertebral disc space C5/C6 is mildly narrowed.

The vertebral endplates C6/C7 present mild ventral spondylosis formation.

The soft tissue structures of the neck present without abnormalities.

SEX

MN

RADIOGRAPHIC DIAGNOSIS

- Possible discopathy C5/C6
- Spondylosis deformans

AGE

8 Years

INTERPRETATION OF THE FINDINGS & FURTHER RECOMMENDATIONS

The mild narrowing of the intervertebral disc space C5/C6 can indicate discopathy ± compressive myelopathy or is caused by positioning of the spine and oblique projection of the respective intervertebral disc space. Consider cross-sectional imaging if clinical signs are refractory to empirical conservative management or neurological deficits develop.

INTERPRETED BY

Sebastian Schaub, DVM
Dr. med. vet. DipECVDI

HOSPITAL NAME

Northshore
Veterinary Hospital

REFERRING VET

Brita Kiffney

INVOICE

54761

DATE

10-22-22



PATIENT

Ludvig Kollen

SPECIES

Canine

BREED

Boston Terrier

SEX

MN

AGE

8 Years

INTERPRETED BY

Sebastian Schaub, DVM
Dr. med. vet. DipECVDI

HOSPITAL NAME

Northshore
Veterinary Hospital

REFERRING VET

Brita Kiffney

INVOICE

54761

DATE

10-22-22



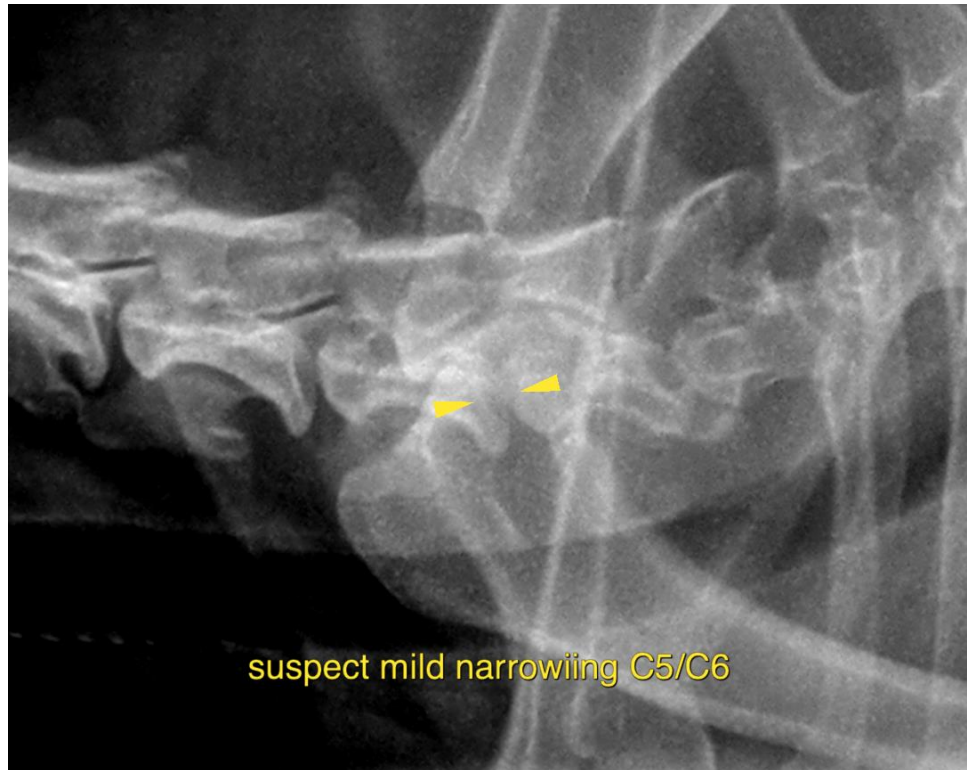

The information and recommendations provided are based on the images presented by the referring veterinarian/sonographer. No evaluation can be communicated regarding pathology that was not visible in the image/video clips provided.

Thank you for this referral. If the clinical or image interpretation does not parallel your findings or if I can be of any further assistance please contact me.

Sebastian Schaub, Sebastian Schaub, DVM, Dr. med. vet. DipECVDI
sebast.schaub@gmail.com