



PATIENT PRESENTING CLINICAL SIGNS

Rigby Bechard History: sudden onset of lameness , favoring RFL

SPECIES

Canine

Abnormal PE/Chem/CBC/UA Results: RFL 5th digit is swollen , nail looked cracked, BW revealed mild neutrophilic leukocytosis

RADIOGRAPHIC STUDY OF THE RIGHT FRONT LIMB

Radiographs of the right antebrachium in two imaging planes are provided for review.

BREED

German Short haired
Pointer

RADIOGRAPHIC FINDINGS

The osseous and surrounding soft tissue structures of the antebrachium are within normal limits.

SEX

Male

The fifth digit of the right front paw presents a moderate homogeneous, circumferential soft tissue swelling. The osseous structures of the fifth phalanx of the right front paw are within normal limits.

RADIOGRAPHIC DIAGNOSIS

AGE

- Soft tissue swelling fifth phalanx right front limb

18 Months

INTERPRETATION OF THE FINDINGS & FURTHER RECOMMENDATIONS

INTERPRETED BY

Sebastian Schaub,
DVM Dr. med. vet.
DipECVDI

There is a moderate circumferential soft tissue swelling of the fifth digit of the right front limb, clinically there is potential cracking of the nail rendering the odds for onychitis high. No abnormalities of the osseous structures are noted. Ultrasound can be used to screen for migrating foreign material.

HOSPITAL NAME

St. Catharine's AH

REFERRING VET

Dr. Masoud

INVOICE

13822

DATE

10/16/21



PATIENT

Rigby Bechard

SPECIES

Canine

BREED

German Short haired
Pointer

SEX

Male

AGE

18 Months



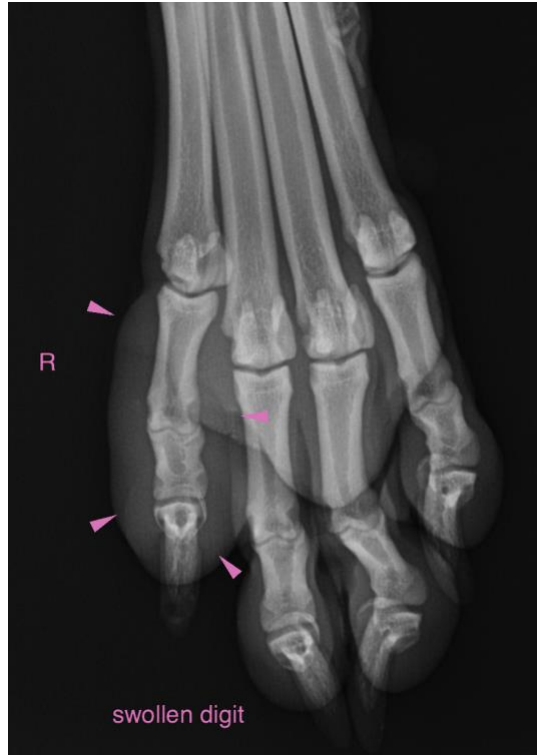

The information and recommendations provided are based on the images presented by the referring veterinarian. No evaluation can be communicated regarding pathology that was not visible in the image/video clips provided.

INTERPRETED BY

Sebastian Schaub,
DVM Dr. med. vet.
DipECVDI

Thank you for this referral. If the clinical or image interpretation does not parallel your findings or if I can be of any further assistance please contact me.

HOSPITAL NAME

St. Catharine's AH

Sebastian Schaub, Sebastian Schaub, DVM, Dr. med. vet. DipECVDI
sebast.schaub@gmail.com

REFERRING VET

Dr. Masoud

INVOICE

13822

DATE

10/16/21