



PATIENT

Shiva Dankowski

SPECIES

Feline

BREED

Domestic Shorthair

SEX

Spayed Shorthair

AGE

5 Years

INTERPRETED BY

Sebastian Schaub, DVM
Dr. med. vet. DipECVDI

HOSPITAL NAME

St. Catherine's Animal
Hospital

REFERRING VET

Dr. Jui Gokhale

INVOICE

54560

DATE

10-11-22

PRESENTING CLINICAL SIGNS

Limping on RFL for 3 weeks after got into a fight with a cat in the house
Abnormal PE/Chem/CBC/UA Results: mildly decreased WBCs- 4 (normal 5.5-19), rest BW is WNL PE- painful when RFL touched, upon sedation- right elbow joint is mildly swollen & feels tender

RADIOGRAPHIC STUDY OF THE ELBOW JOINTS

Radiographs of the right elbow joint in two orthogonal imaging planes are provided for review.

RADIOGRAPHIC FINDINGS

The periarticular bones of both elbow joints present smooth osseous margins. The soft tissue structures surrounding the right elbow joint present without abnormalities.

At the caudal aspect of the proximal third of the right humeral diaphysis, a mineral opaque body presenting the shape of an incisor tooth is appreciated.

RADIOGRAPHIC DIAGNOSIS

- Foreign in the soft tissues caudal to the proximal third of the right ulna – suspect incisor tooth

INTERPRETATION OF THE FINDINGS & FURTHER RECOMMENDATIONS

The mineral opaque body within the soft tissue shadow of the right flexor muscles of the antebrachium is highly suggestive for a retained tooth within the soft tissues. The finding is a plausible explanation for the persistent clinical signs and surgical management to remove the foreign body is advised – ultrasound may help to localize the foreign body.



PATIENT

Shiva Dankowski

SPECIES

Feline

BREED

Domestic Shorthair

SEX

Spayed Shorthair

AGE

5 Years

INTERPRETED BY

Sebastian Schaub, DVM
Dr. med. vet. DipECVDI

HOSPITAL NAME

St. Catherine's Animal
Hospital

REFERRING VET

Dr. Jui Gokhale

INVOICE

54560

DATE

10-11-22



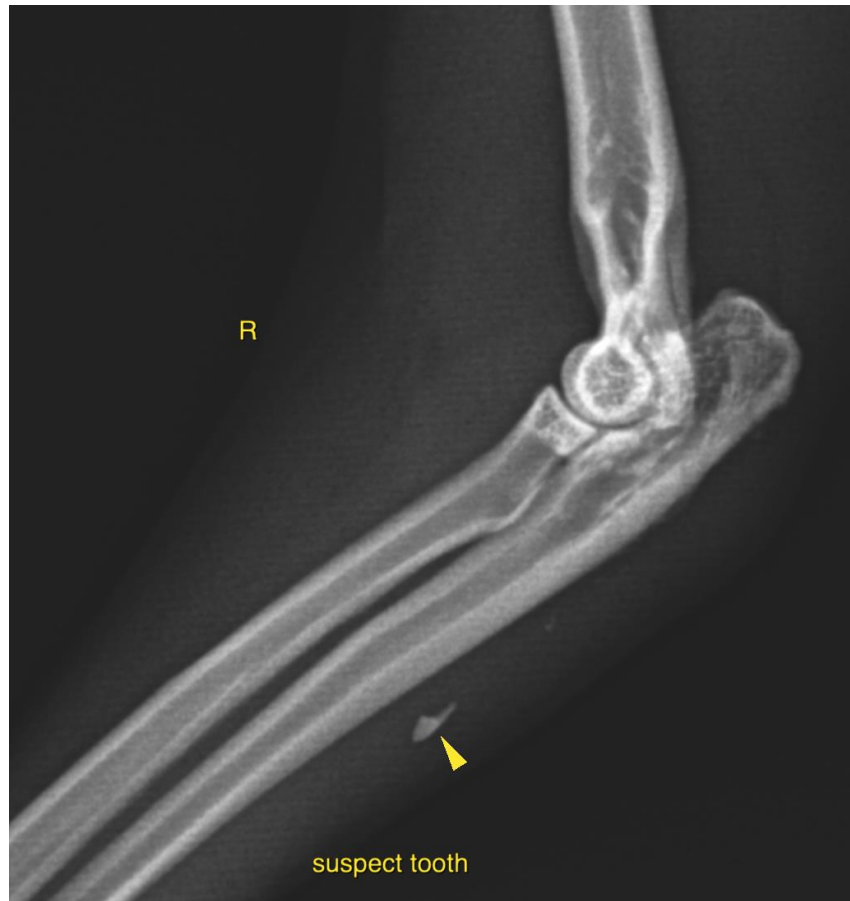

The information and recommendations provided are based on the images presented by the referring veterinarian/sonographer. No evaluation can be communicated regarding pathology that was not visible in the image/video clips provided.

Thank you for this referral. If the clinical or image interpretation does not parallel your findings or if I can be of any further assistance please contact me.

Sebastian Schaub, Sebastian Schaub, DVM, Dr. med. vet. DipECVDI
sebast.schaub@gmail.com