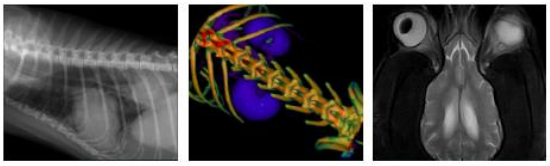

SonoPath.com
1-800-838-4268 info@sonopath.com

PATIENT

Kiki Sinatra

SPECIES

Canine

BREED

Dalmation

SEX

SF

AGE

9 Months

INTERPRETED BY

Sebastian Schaub, DVM
Dr. med. vet. DipECVDI

HOSPITAL NAME

The Pet Hospital of Stratford

REFERRING VET

Dr. Ashley Miller

INVOICE

54557

DATE

10-11-22

PRESENTING CLINICAL SIGNS

Recheck radiographs for pneumonia. P finished 2 weeks course of antibiotics yesterday.

RADIOGRAPHIC STUDY OF THE THORAX

Radiographs of the thorax in three imaging planes are provided for review.

RADIOGRAPHIC FINDINGS

There is a mild increased visibility of the bronchial walls. The unstructured interstitial lung pattern is regressive in comparison to the preceding radiographic study.

The thymus can be appreciated in the cranial mediastinum, mildly extending along the left craniolateral aspect of the cardiac silhouette in the VD view.

RADIOGRAPHIC DIAGNOSIS

- Mild bronchial pattern
- Regressive interstitial pattern

INTERPRETATION OF THE FINDINGS & FURTHER RECOMMENDATIONS

Overall the radiographic study presents a regressive interstitial pattern and persistent mild bronchial pattern – correlate with clinical signs as radiographic changes can lack behind clinical signs. In case of persistent cough, persistent bronchitis is considered likely and bronchoscopy including BAL might be used as advanced diagnostic tests.

SonoPath Teleradiology

EDUCATIONAL TELECONSULTATION SERVICES™

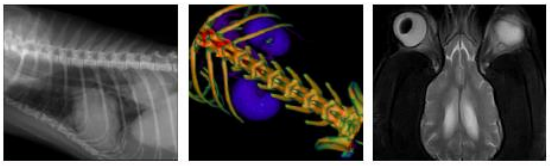

SonoPath.com
1-800-838-4268 info@sonopath.com

PATIENT

Kiki Sinatra

SPECIES

Canine

BREED

Dalmation

SEX

SF

AGE

9 Months

INTERPRETED BY

Sebastian Schaub, DVM
Dr. med. vet. DipECVDI

HOSPITAL NAME

The Pet Hospital of Stratford

REFERRING VET

Dr. Ashley Miller

INVOICE

54557

DATE

10-11-22

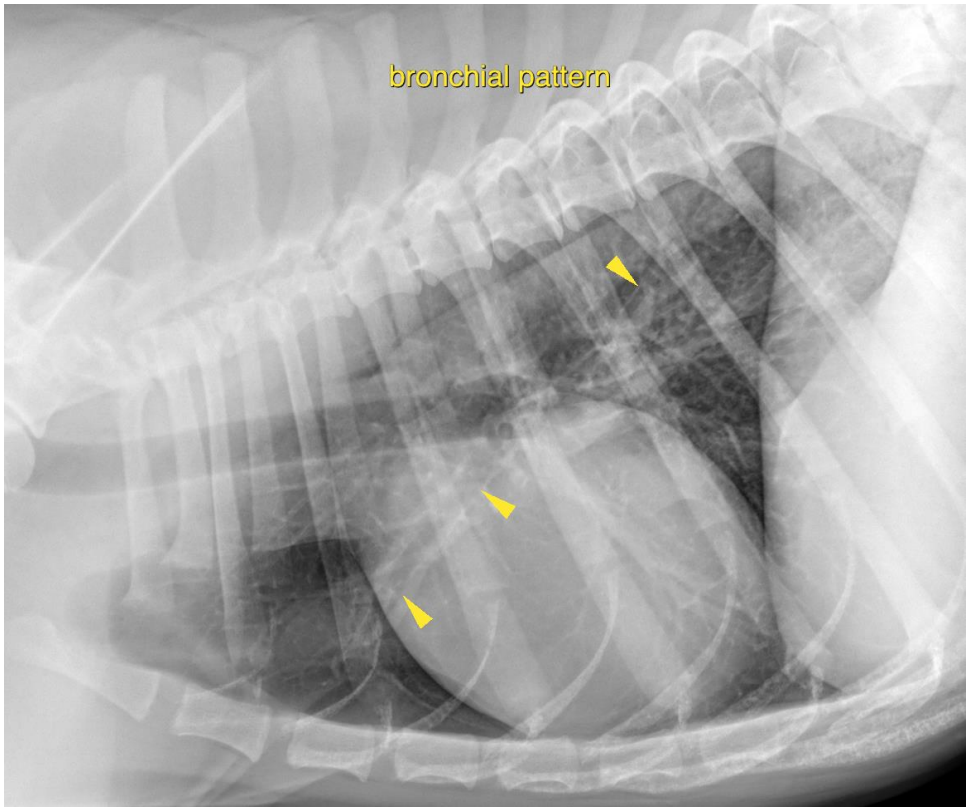

The information and recommendations provided are based on the images presented by the referring veterinarian/sonographer. No evaluation can be communicated regarding pathology that was not visible in the image/video clips provided.

Thank you for this referral. If the clinical or image interpretation does not parallel your findings or if I can be of any further assistance please contact me.

Sebastian Schaub, Sebastian Schaub, DVM, Dr. med. vet. DipECVDI
sebast.schaub@gmail.com