



## PATIENT

Danni Nendonsa

## SPECIES

Canine

## BREED

Cane Corso

## SEX

Female

## AGE

5

## WEIGHT

113.5

## INTERPRETED BY

Sebastian Schaub, DVM  
Dr. med. vet.  
DipECVDI

## IMAGING PERFORMED BY

Dr. Christi Gober

## HOSPITAL NAME

Bowling Green  
Veterinary Clinic

## REFERRING VET

Dr. Christi Gober

## INVOICE

73255

## DATE

1-8-26

## PRESENTING CLINICAL SIGNS

Swelling developed on Left shoulder. Painful and worsening.

## RADIOGRAPHIC STUDY OF THE SHOULDER JOINTS

Radiographs of the shoulder joints in a mediolateral view are provided for review.

## RADIOGRAPHIC FINDINGS

The proximal segment of the left humerus presents an ill-defined zone with permeative osteolytic lesions along with cortical destruction and amorphous periosteal new bone formation.

The right shoulder joint presents smooth margins of the periarticular bones. At the cranial aspect of the major tubercle of the humerus, fine granular mineralization is seen. The remainder of the anatomical structures of the shoulder joint reveal no abnormalities.

## RADIOGRAPHIC DIAGNOSIS

- Monostotic aggressive mixed osteolytic and osteoproliferative lesion proximal left humerus
- Mild calcifying tendinopathy right supraspinatus tendon

## INTERPRETATION OF THE FINDINGS & FURTHER RECOMMENDATIONS

The aggressive osseous lesion of the left proximal humerus is consistent with primary osseous neoplasia – such as osteosarcoma. FNA sampling/bone biopsy can be performed for confirmation. Theoretically mycotic osteomyelitis is a less likely differential.



## PATIENT

Danni Nendonsa

## SPECIES

Canine

## BREED

Cane Corso

## SEX

Female

## AGE

5

## WEIGHT

113.5

## INTERPRETED BY

Sebastian Schaub, DVM  
Dr. med. vet.  
DipECVDI

## IMAGING PERFORMED BY

Dr. Christi Gober

## HOSPITAL NAME

Bowling Green  
Veterinary Clinic

## REFERRING VET

Dr. Christi Gober

## INVOICE

73255

## DATE

1-8-26



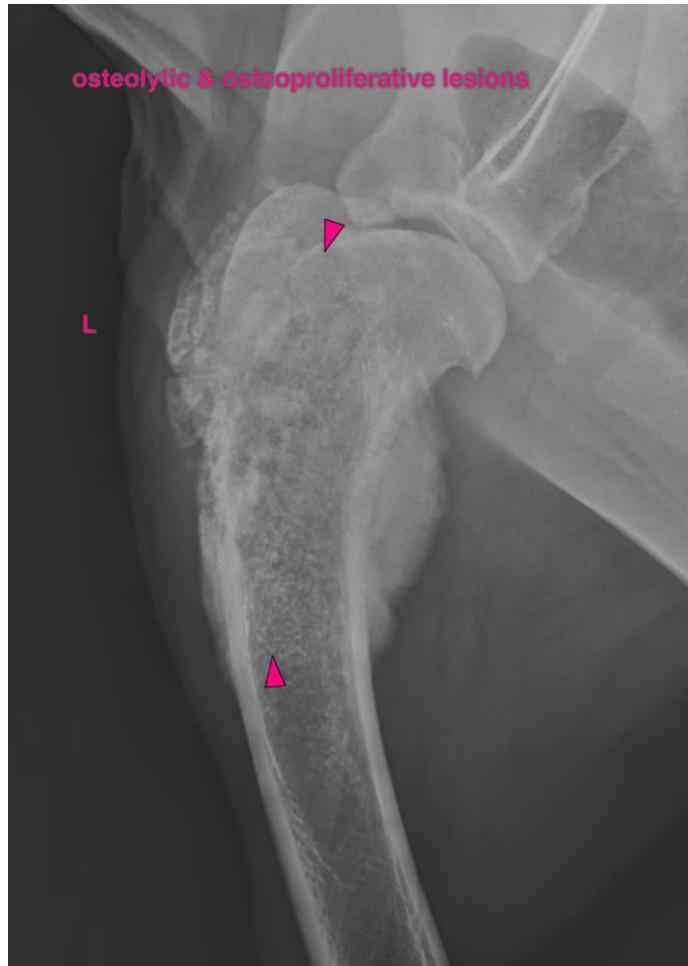

The information and recommendations provided are based on the images presented by the referring veterinarian/sonographer. No evaluation can be communicated regarding pathology that was not visible in the image/video clips provided.

Thank you for this referral. If the clinical or image interpretation does not parallel your findings or if I can be of any further assistance please contact me.

**Sebastian Schaub**, Sebastian Schaub, DVM, Dr. med. vet. DipECVDI  
[info@sonopath.com](mailto:info@sonopath.com)