

**PATIENT**

Luna Arjona

**PRESENTING CLINICAL SIGNS**

Havanese/Bichon Frise

History: non weight lameness on left rear leg stifle . was prescribed carprofen and didn't improving lameness

**SPECIES**

Canine

Abnormal PE/Chem/CBC/UA Results: crepitus on extending /flexing left

**RADIOGRAPHIC STUDY OF THE STIFLE JOINTS**

Radiographs of the stifle joints in two orthogonal imaging planes are provided for review.

**BREED**Havanese/Bichon  
Frise**RADIOGRAPHIC FINDINGS**

There is a moderate cranial subluxation of the left tibia – the most distal aspect of the femora is caudal to the eminence of the tibial plateau. The left stifle joint presents moderate intracapsular soft tissue swelling.

**SEX**

FS

**RADIOGRAPHIC DIAGNOSIS**

- Left sided cranial tibial subluxation
- Moderate articular swelling left stifle joint

**AGE**

8 Years

**INTERPRETATION OF THE FINDINGS & FURTHER RECOMMENDATIONS**

The radiographic study is consistent with failure of the cranial cruciate ligament of the left stifle joint and secondary joint effusion.

**INTERPRETED BY**Sebastian Schaub, DVM  
Dr. med. vet. DipECVDI

A positive drawer sign or tibial compression test under general anesthesia can be used to confirm the diagnosis and surgical intervention appears beneficial.

**HOSPITAL NAME**

Samuel Gabriel

**REFERRING VET**

Gabriel

**INVOICE**

49413

**DATE**

1-8-22



**PATIENT**

Luna Arjona

**SPECIES**

Canine

**BREED**

Havanese/Bichon  
Frise

**SEX**

FS

**AGE**

8 Years

**INTERPRETED BY**

Sebastian Schaub, DVM  
Dr. med. vet. DipECVDI

**HOSPITAL NAME**

Samuel Gabriel

**REFERRING VET**

Gabriel

**INVOICE**

49413

**DATE**

1-8-22





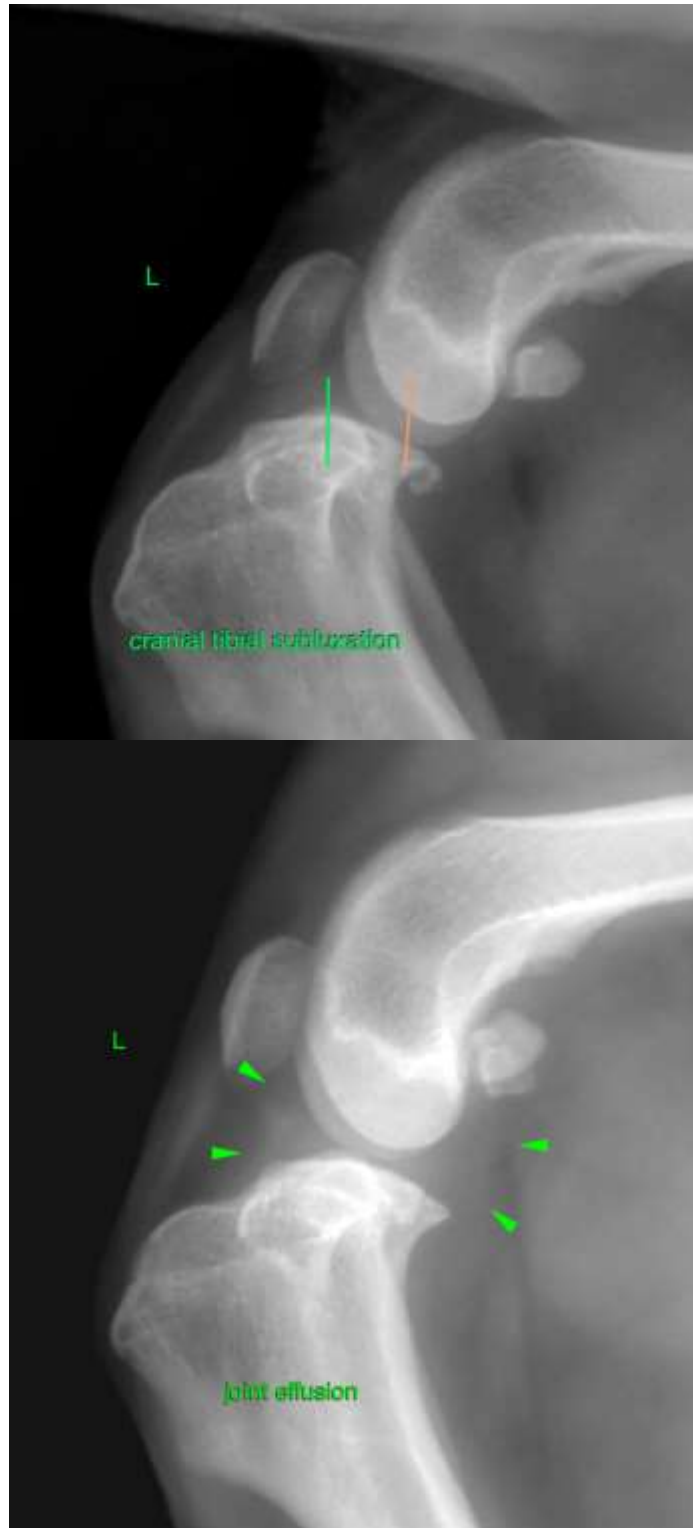

**PATIENT**

Luna Arjona

**SPECIES**

Canine

The information and recommendations provided are based on the images presented by the referring veterinarian. No evaluation can be communicated regarding pathology that was not visible in the image/video clips provided.

**BREED**

Havanese/Bichon  
Frise

Thank you for this referral. If the clinical or image interpretation does not parallel your findings or if I can be of any further assistance please contact me.

**Sebastian Schaub**, Sebastian Schaub, DVM, Dr. med. vet. DipECVDI  
sebast.schaub@gmail.com

**SEX**

FS

**AGE**

8 Years

**INTERPRETED BY**

Sebastian Schaub, DVM  
Dr. med. vet. DipECVDI

**HOSPITAL NAME**

Samuel Gabriel

**REFERRING VET**

Gabriel

**INVOICE**

49413

**DATE**

1-8-22