



PATIENT

Ken Crossley

PRESENTING CLINICAL SIGNS

Coughing 1-2 times a day, sometimes choking and sometimes coughing, no heart murmur to very low grade 1 heart murmur . Need to rule out asthma vs hair ball.

SPECIES

Feline

RADIOGRAPHIC STUDY OF THE THORAX

Radiographs of the thorax in three imaging planes are provided for review.

BREED

Domestic Shorthair

RADIOGRAPHIC FINDINGS

The surrounding bony structures are within normal limits.

The extrathoracic soft tissues present homogeneous without abnormalities.

The heart is of normal size and shape, there is no evidence of cardiac chamber or vascular enlargement. The pulmonary vasculature is within normal limits.

SEX

Neutered Male

The trachea is normal in diameter and presents the anticipated course. The luminal outline of the trachea is smooth.

Accentuated the cranial lung lobes present an increased visibility of the bronchial walls.

AGE

5 Years

The lung parenchyma presents the expected architecture and opacity; the intrapulmonary vascular branching is seen up to the third order lung vessels.

The diaphragm is well delineated with even surface and the expected mild cranial bulging of the diaphragmatic cupola.

INTERPRETED BY

Sebastian Schaub, DVM
Dr. med. vet. DipECVDI

RADIOGRAPHIC DIAGNOSIS

- Mild bronchial lung pattern, accentuated cranial lung lobes

HOSPITAL NAME

Truscott Animal
Hospital

INTERPRETATION OF THE FINDINGS & FURTHER RECOMMENDATIONS

The bronchial lung pattern is suggestive for bronchitis – commonly primary allergic ± bacterial superinfection. Primary infectious bronchitis – viral, bacterial, Mycoplasma, parasitic – is a consideration as well.

REFERRING VET

Dr. Medhat Meawad

INVOICE

56465

DATE

1-30-23



PATIENT

Ken Crossley

SPECIES

Feline

BREED

Domestic Shorthair

SEX

Neutered Male

AGE

5 Years

INTERPRETED BY

Sebastian Schaub, DVM
Dr. med. vet. DipECVDI

HOSPITAL NAME

Truscott Animal
Hospital

REFERRING VET

Dr. Medhat Meawad

INVOICE

56465

DATE

1-30-23



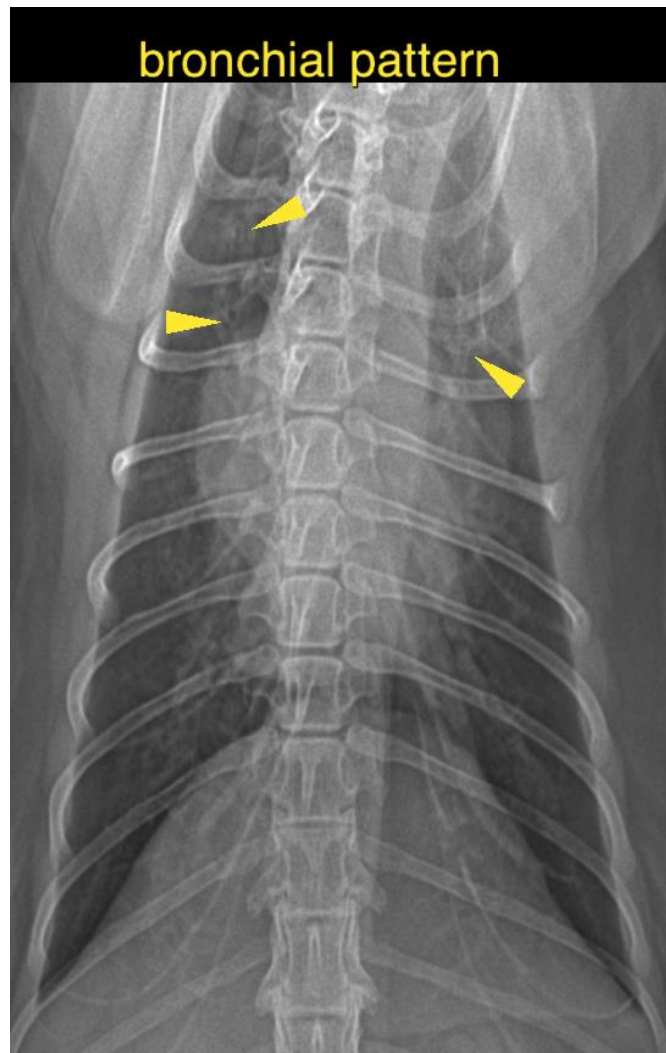

The information and recommendations provided are based on the images presented by the referring veterinarian/sonographer. No evaluation can be communicated regarding pathology that was not visible in the image/video clips provided.

Thank you for this referral. If the clinical or image interpretation does not parallel your findings or if I can be of any further assistance please contact me.

Sebastian Schaub, Sebastian Schaub, DVM, Dr. med. vet. DipECVDI
sebast.schaub@gmail.com