



PATIENT

Finley Gallagher

PRESENTING CLINICAL SIGNS

Swelling on tarsus about 2 weeks ago, pt limping, no heat at swelling, no pain on palpation or extension of leg. Limited exam, because pt not sedated.

SPECIES

Canine

RADIOGRAPHIC STUDY OF THE LEFT TARSAL JOINT

A mediolateral projection of the left tarsal joint is provided for review.

BREED

Great Dane

RADIOGRAPHIC FINDINGS

At the proximal and plantar aspect of the tuber calcanei, along the distal segment of the common calcaneal tendon, a homogeneous soft tissue swelling is appreciated. Mild enthesophyte formation is seen at the proximoplantar aspect of the tuber calcanei. Otherwise the osseous structures of the left tarsal joint present no abnormalities.

SEX

SF

- Soft tissue swelling proximal aspect tuber calcanei – region of distal segment of common calcaneal tendon.

RADIOGRAPHIC DIAGNOSIS

AGE

2 Years

INTERPRETATION OF THE FINDINGS & FURTHER RECOMMENDATIONS

The soft tissue swelling at the proximal aspect of the left tuber calcanei can be caused by pathology of the common calcaneal tendon (e.g. partial rupture), bursitis, luxation of the superficial digital flexor tendon, (neoplasia). An ultrasound examination of the swelling & common calcaneal tendon would be ideal for further workup.

INTERPRETED BY

Sebastian Schaub, DVM
Dr. med. vet. DipECVDI

HOSPITAL NAME

The Pet Hospital of
Stratford

REFERRING VET

Dr. David

INVOICE

56409

DATE

1-26-23



PATIENT

Finley Gallagher

SPECIES

Canine

BREED

Great Dane

SEX

SF

AGE

2 Years

INTERPRETED BY

Sebastian Schaub, DVM
Dr. med. vet. DipECVDI

HOSPITAL NAME

The Pet Hospital of
Stratford

REFERRING VET

Dr. David

INVOICE

56409

DATE

1-26-23



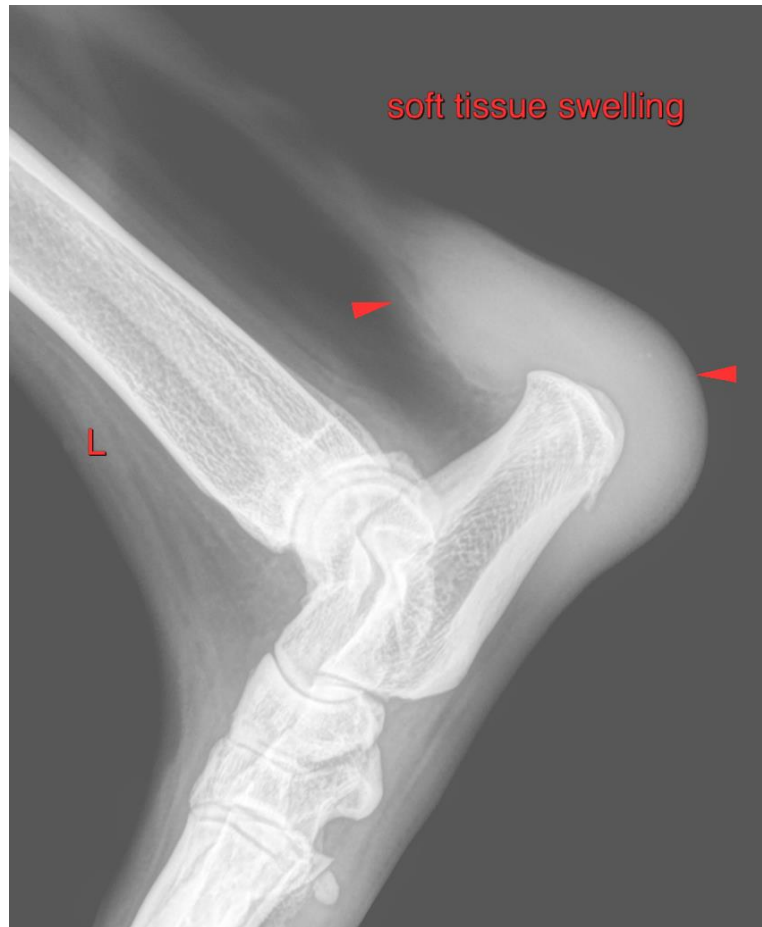

The information and recommendations provided are based on the images presented by the referring veterinarian/sonographer. No evaluation can be communicated regarding pathology that was not visible in the image/video clips provided.

Thank you for this referral. If the clinical or image interpretation does not parallel your findings or if I can be of any further assistance please contact me.

Sebastian Schaub, Sebastian Schaub, DVM, Dr. med. vet. DipECVDI
sebast.schaub@gmail.com