



PATIENT

Frankie Macdonald

PRESENTING CLINICAL SIGNS

Frankie was not eating and vomiting for 2 days
Abnormal PE/Chem/CBC/UA Results: lost weight last week . negative for pancreatitis

SPECIES

Canine

RADIOGRAPHIC STUDY OF THE ABDOMEN

Radiographs of the abdomen in three imaging planes are provided for review.

BREED

Yorkshire

RADIOGRAPHIC FINDINGS

The right femoral head is luxated craniodorsally. The right acetabular groove is shallow.

SEX

MN

No abnormalities of the extraabdominal soft tissues are noted. The abdominal wall is smooth and thin.

The serosal detail is maintained throughout the peritoneal and retroperitoneal space.

AGE

2 Years

The liver is appropriate in position, size and presents uniform opacity.

The splenic head is in the anticipated position and within normal limits for size and opacity. The splenic body and tail are considered normal for position, size, shape and opacity.

INTERPRETED BY

Sebastian Schaub, DVM
Dr. med. vet. DipECVDI

Both kidneys are seen and present with normal size, shape, delineation and opacity. The urinary bladder is in its anticipated position. No radiopaque calculi are noted throughout the upper and lower urinary tract.

The stomach is in its anticipated position and contains a mild amount of fluid and gas.

HOSPITAL NAME

Brittany Glen Animal
Hospital

The small intestinal loops are of even diameter and non-dilated, a small amount of gas is seen within the small intestinal loops and considered within normal limits.

The colon is seen in the expected position and presents with appropriate content.

RADIOGRAPHIC DIAGNOSIS

REFERRING VET

Dr. Bektor

- Right sided chronic craniodorsal femoral head luxation
- Otherwise normal abdomen.

INTERPRETATION OF THE FINDINGS & FURTHER RECOMMENDATIONS

INVOICE

49874

The radiographic study of the abdomen presents no macromorphological abnormality, explain the weight loss. Complementing workup by an abdominal ultrasound examination might be beneficial to rule out intraparenchymal changes of the abdominal organs or mural pathology of the gastrointestinal tract.

DATE

1-26-22



PATIENT

Frankie Macdonald

SPECIES

Canine

BREED

Yorkshire

SEX

MN

AGE

2 Years

INTERPRETED BY

Sebastian Schaub, DVM
Dr. med. vet. DipECVDI

HOSPITAL NAME

Brittany Glen Animal
Hospital

REFERRING VET

Dr. Boktor

INVOICE

49874

DATE

1-26-22



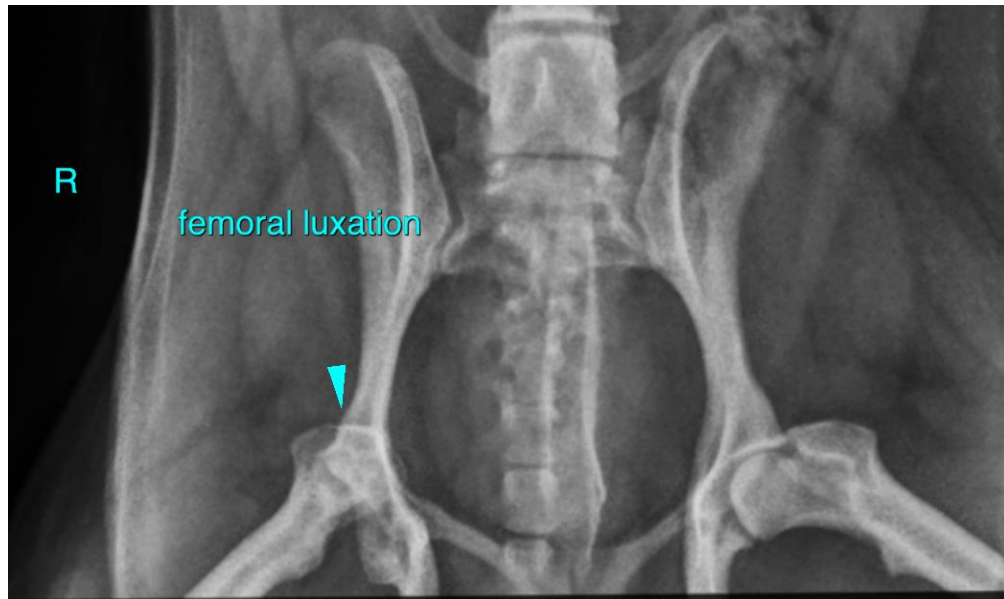

The information and recommendations provided are based on the images presented by the referring veterinarian/sonographer. No evaluation can be communicated regarding pathology that was not visible in the image/video clips provided.

Thank you for this referral. If the clinical or image interpretation does not parallel your findings or if I can be of any further assistance please contact me.

Sebastian Schaub, Sebastian Schaub, DVM, Dr. med. vet. DipECVDI
sebast.schaub@gmail.com